



PATIENT

Max Blatt

SPECIES

Canine

BREED

Skye Terrier Mix

SEX

MN

AGE

10Y

WEIGHT

20.8lbs

INTERPRETED BY

Sebastian Schaub, DVM
Dr. med. vet.
DipECVDI

IMAGING PERFORMED BY

Allison Parker

HOSPITAL NAME

Gentle Doctor Animal
Hospital

REFERRING VET

Peter Bashara

INVOICE

73366

DATE

1-19-26

PRESENTING CLINICAL SIGNS

History:

Abnormal PE/Chem/CBC/UA Results: Right hind leg lameness since Dec 23rd. Minimal improvement with Galliprant and Gabapentin. Concern with right cranial cruciate injury.

RADIOGRAPHIC STUDY OF THE STIFLE JOINTS

Radiographs of the stifle joints in two orthogonal image planes are provided for review.

RADIOGRAPHIC FINDINGS

The volume of the soft tissue shadow of the right hind limb is moderately decreased.

The periarticular bones of the right stifle joint present moderate osteophyte new bone formation. The right stifle joint presents a moderate intracapsular soft tissue swelling, effacing the infrapatellar fat pad cranially and distorting the fascial plane caudally.

The osseous and surrounding soft tissue structures of the left stifle joint reveal no abnormalities.

RADIOGRAPHIC DIAGNOSIS

- Osteoarthritis right stifle joint
- Articular swelling right stifle joint
- Disuse atrophy musculature right hind limb
- Normal left stifle joint

INTERPRETATION OF THE FINDINGS & FURTHER RECOMMENDATIONS

The most common underlying cause for the degenerative joint disease along with the joint effusion ± synovitis of the right stifle joint is pathology of the cranial cruciate ligament ± meniscal pathology. A positive drawer sign or tibial compression test under general anesthesia will support the diagnosis – partial rupture of the cranial cruciate ligament and potential thickening of the synovial capsule can result in only mild instability.



PATIENT

Max Blatt

SPECIES

Canine

BREED

Skye Terrier Mix

SEX

MN

AGE

10Y

WEIGHT

20.8lbs

INTERPRETED BY

Sebastian Schaub, DVM
Dr. med. vet.
DipECVDI

IMAGING PERFORMED BY

Allison Parker

HOSPITAL NAME

Gentle Doctor Animal
Hospital

REFERRING VET

Peter Bashara

INVOICE

73366

DATE

1-19-26



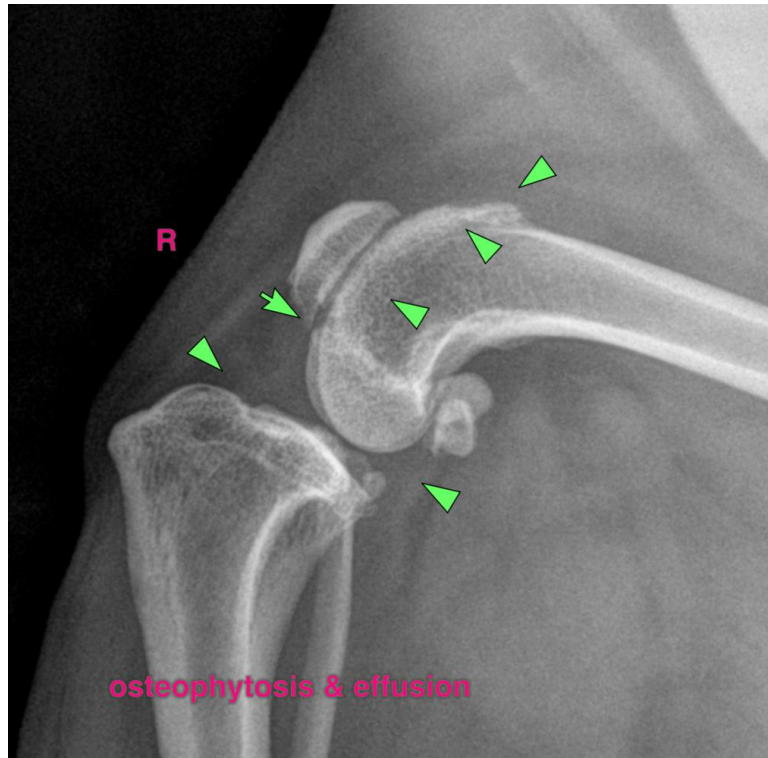

The information and recommendations provided are based on the images presented by the referring veterinarian/sonographer. No evaluation can be communicated regarding pathology that was not visible in the image/video clips provided.

Thank you for this referral. If the clinical or image interpretation does not parallel your findings or if I can be of any further assistance please contact me.

Sebastian Schaub, Sebastian Schaub, DVM, Dr. med. vet. DipECVDI
info@sonopath.com