SonoPath Teleradiology
EDUCATIONAL TELECONSULTATION SERVICES™
SonoPath.com
1-800-838-4268 info@sonopath.com

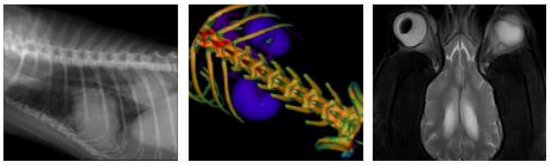

PATIENT

Atlas Toliver

SPECIES

Canine

BREED

American Bulldog

SEX

Female

AGE

3 Years

INTERPRETED BY

Sebastian Schaub, DVM
Dr. med. vet. DipECVDI

HOSPITAL NAME

St. Catherine's Animal Hospital

REFERRING VET

Dr. Jui Gokhale

INVOICE

56210

DATE

1-17-23

PRESENTING CLINICAL SIGNS

Weight loss, inappetent for a week
Abnormal PE/Chem/CBC/UA Results: mildly elevated BUN, total protein 52 (normal 55-76) rest WNL, moderately distended abdomen, no pain upon deep palpation, MM pale pink, abdominal breathing

RADIOGRAPHIC STUDY OF THE ABDOMEN

Radiographs of the thorax in three imaging planes are provided for review.

RADIOGRAPHIC FINDINGS

The surrounding bony structures are within normal limits.

No abnormalities of the extraabdominal soft tissues are noted. The abdominal wall is smooth and thin.

The serosal detail is lost and there is a uniform soft tissue opacification throughout the peritoneal cavity – effacing the margins of the abdominal organs. The abdomen is distended.

The small intestinal loops contain a small amount of gas.

RADIOGRAPHIC DIAGNOSIS

- Peritoneal effusion

INTERPRETATION OF THE FINDINGS & FURTHER RECOMMENDATIONS

The main finding is the peritoneal effusion – an underlying cause cannot be identified in the abdomen. Check the thorax as there are signs for significant cardiomegaly – a cardiac echo is considered ideal.

SonoPath Teleradiology

EDUCATIONAL TELECONSULTATION SERVICES™

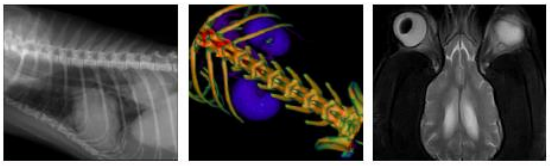

SonoPath.com
1-800-838-4268 info@sonopath.com

PATIENT

Atlas Toliver

SPECIES

Canine

BREED

American Bulldog

SEX

Female

AGE

3 Years

INTERPRETED BY

Sebastian Schaub, DVM
Dr. med. vet. DipECVDI

HOSPITAL NAME

St. Catherine's Animal Hospital

REFERRING VET

Dr. Jui Gokhale

INVOICE

56210

DATE

1-17-23

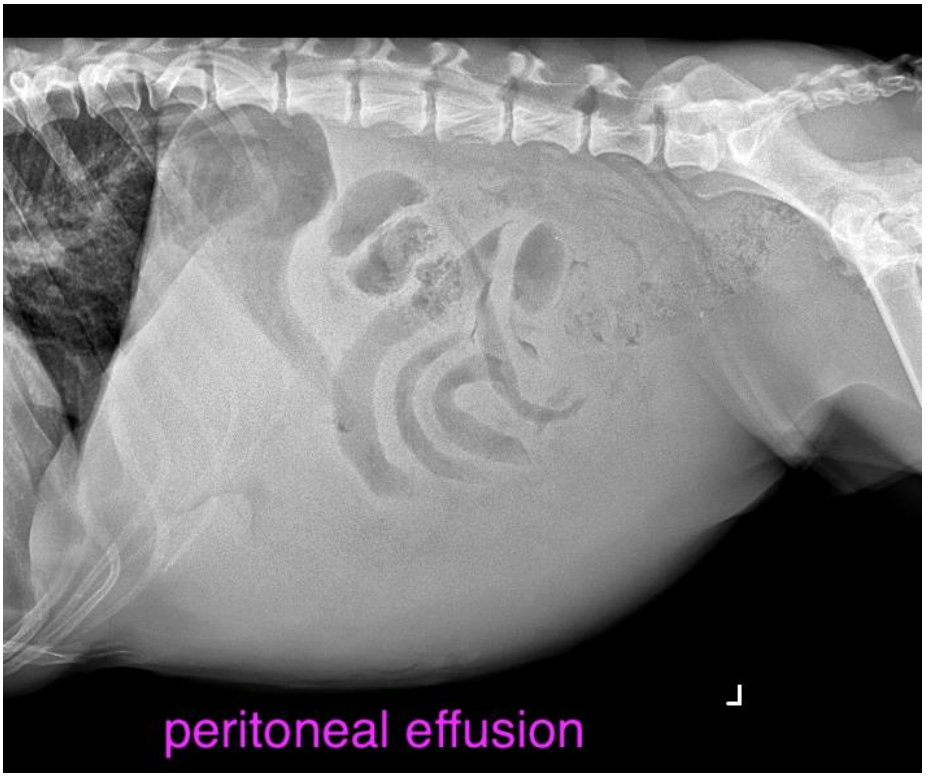

The information and recommendations provided are based on the images presented by the referring veterinarian/sonographer. No evaluation can be communicated regarding pathology that was not visible in the image/video clips provided.

Thank you for this referral. If the clinical or image interpretation does not parallel your findings or if I can be of any further assistance please contact me.

Sebastian Schaub, Sebastian Schaub, DVM, Dr. med. vet. DipECVDI
sebast.schaub@gmail.com