

**PATIENT**

Chapo Degen

PRESENTING CLINICAL SIGNS

Intermittent lameness + pain right elbow. Prescribed NSAIDs + adv strict rest.
Abnormal PE/Chem/CBC/UA Results: NAD

SPECIES

Canine

COMPUTED TOMOGRAPHIC FINDINGS**Right Elbow****BREED**

American Bulldog

The right elbow presents an ununited anconeal process with an irregular and persistent cleavage line showing some remodeling of the fragment and mild osteoarthritis. The medial coronoid process is mildly irregular without signs of a fragment/fissure.

SEX

Male

COMPUTED TOMOGRAPHIC DIAGNOSIS

- Ununited anconeal process consistent canine elbow dysplasia

AGE

5 Months

INTERPRETATION OF THE FINDINGS & FURTHER RECOMMENDATIONS

CT findings of the elbow joint are most likely relevant and with regard to the clinical presentation surgery should be considered. An ununited anconeal process is usually seen with elbow dysplasia but can occur with elbow trauma. Consider checking if this is a bilateral finding and if short-ulna syndrome is present.

INTERPRETED BY

Sebastian Jawinski,
German Board
Certified Vet
Specialist in
Diagnostic Imaging

The anconeal process should fuse between the 3rd and 5th month. I assume there will be no fusion which is indicated by the irregular gap and the remodeling/osteoarthritis.

HOSPITAL NAME

Myerscough
Veterinary Group

REFERRING VET

Claire Batty

INVOICE

47343

DATE

9-3-21



PATIENT

Chapo Degen

SPECIES

Canine

BREED

American Bulldog

SEX

Male

AGE

5 Months

INTERPRETED BY

Sebastian Jawinski,
German Board
Certified Vet
Specialist in
Diagnostic Imaging

HOSPITAL NAME

Myerscough
Veterinary Group

REFERRING VET

Claire Batty

INVOICE

47343

DATE

9-3-21



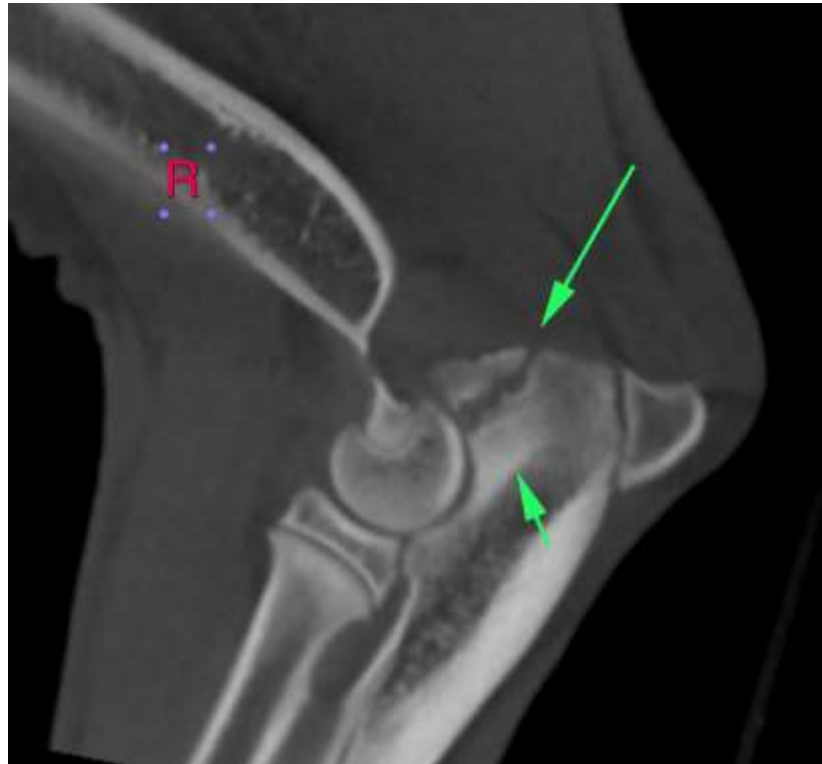

The information and recommendations provided are based on the images presented by the referring veterinarian. No evaluation can be communicated regarding pathology that was not visible in the image/video clips provided.

Thank you for this referral. If the clinical or image interpretation does not parallel your findings or if I can be of any further assistance, please contact me.

Sebastian Jawinski, German Board Certified Vet Specialist in Diagnostic Imaging
Sebastian.Jawinski@sonopath.com