

**PATIENT**

Memphis LaChance

PRESENTING CLINICAL SIGNS

Persistent skipping gait of the RHL. Concern that may be possible sciatic neuritis akin to piriformis syndrome in people.

SPECIES

Canine

ULTRASONOGRAPHIC FINDINGS**Sciatic Nerves****BREED**

Belgian Malinois

Both sciatic nerves show a bilaterally regular course, diameter, and an inconspicuous tapering.

The peripheral fascia and musculature are inconspicuous presenting normal echotexture without signs of inflammation, fibrosis, or abscess formation. Fluid filled areas are not recognized.

SEX

M

ULTRASONOGRAPHIC DIAGNOSIS

- Normal findings of the sciatic nerves and the surrounding tissue

AGE

4 Years

INTERPRETATION OF THE FINDINGS & FURTHER RECOMMENDATIONS

An abnormal focal or long-stretched thickening of the sciatic nerve especially on the right is not recognized. A lesion of the proximal section/sacral plexus is potentially possible. The displayed areas show no evidence of an inflammatory or even neoplastic process.

INTERPRETED BY

Sebastian Jawinski,
German Board
Certified Vet
Specialist in
Diagnostic Imaging

TECHNICAL COMMENTS

Well performed study! Please check if harmonics on/off and reduction of the dynamic range improves images quality!

HOSPITAL NAME

Points East West
Veterinary Services

REFERRING VET

Davis Lane

INVOICE

47337

DATE

9-2-21



PATIENT

Memphis LaChance

SPECIES

Canine

BREED

Belgian Malinois

SEX

M

AGE

4 Years

INTERPRETED BY

Sebastian Jawinski,
German Board
Certified Vet
Specialist in
Diagnostic Imaging

HOSPITAL NAME

Points East West
Veterinary Services

REFERRING VET

Davis Lane

INVOICE

47337

DATE

9-2-21

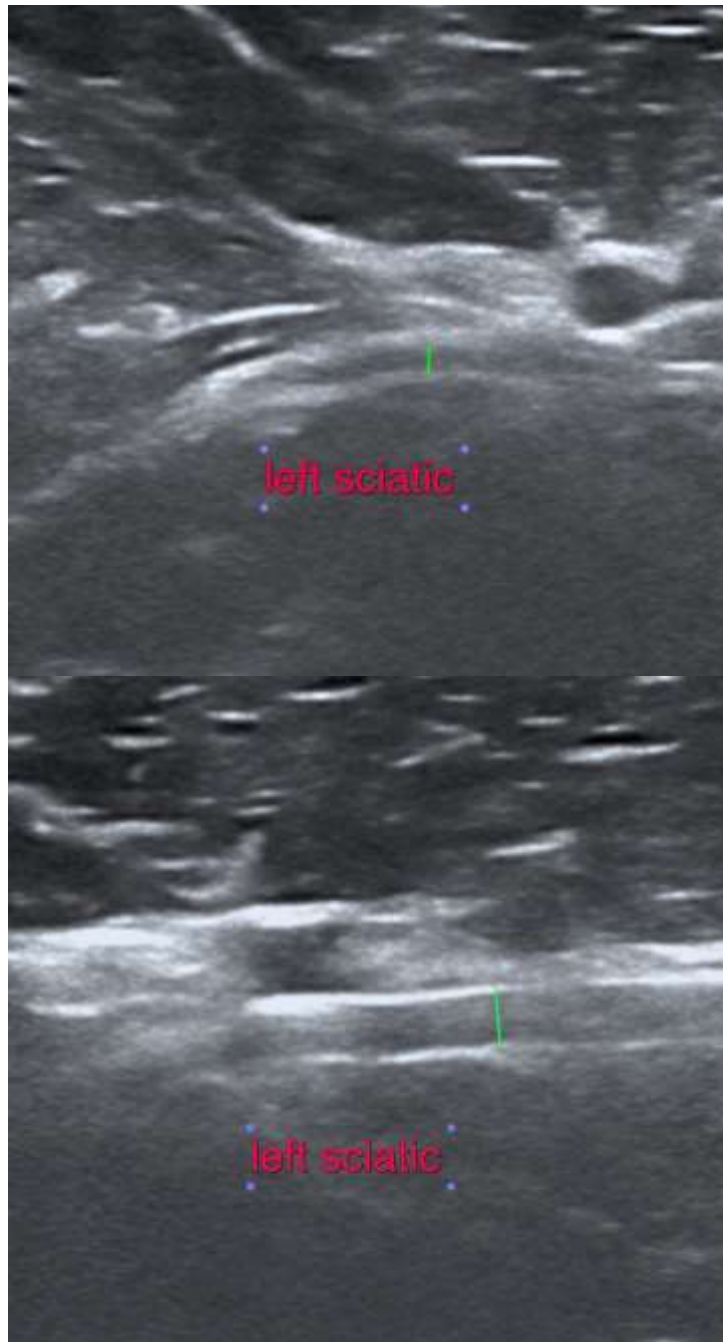



PATIENT

Memphis LaChance

SPECIES

Canine

BREED

Belgian Malinois

SEX

M

AGE

4 Years

INTERPRETED BY

Sebastian Jawinski,
German Board
Certified Vet
Specialist in
Diagnostic Imaging

HOSPITAL NAME

Points East West
Veterinary Services

REFERRING VET

Davis Lane

INVOICE

47337

DATE

9-2-21

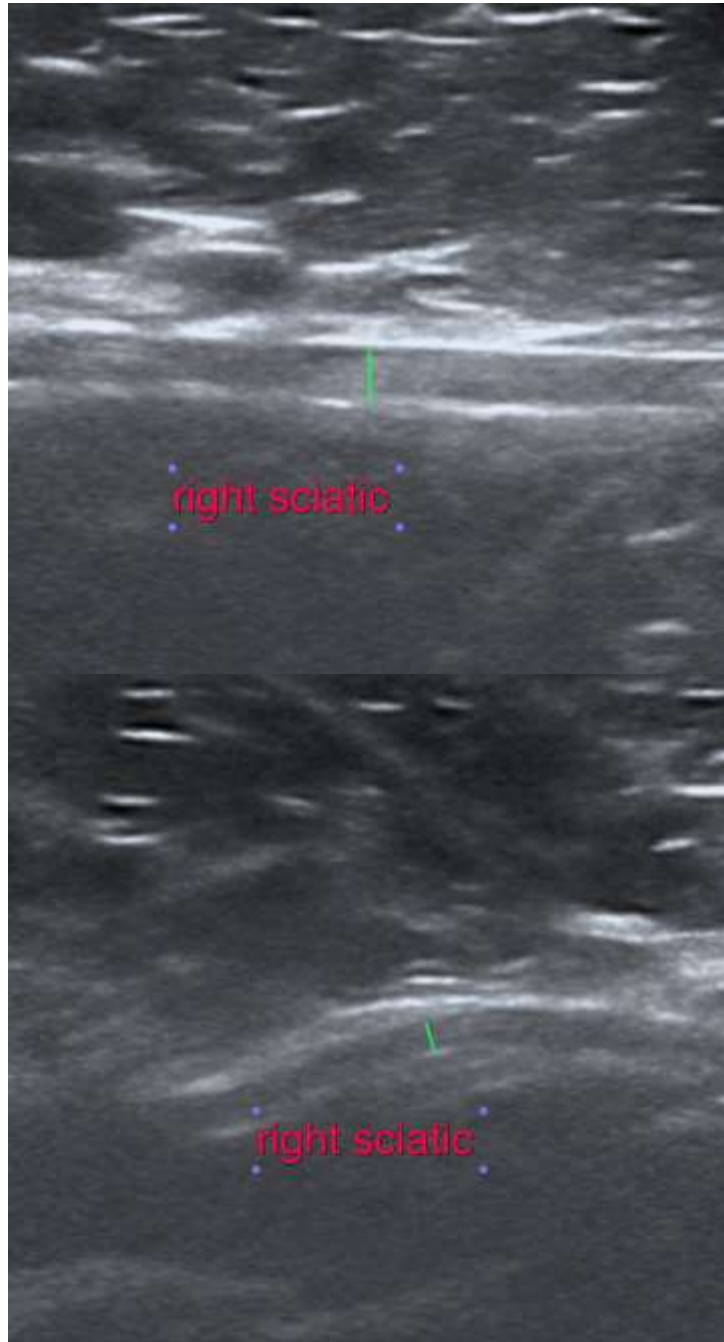



PATIENT

Memphis LaChance

The information and recommendations provided are based on the images presented by the referring veterinarian. No evaluation can be communicated regarding pathology that was not visible in the image/video clips provided.

SPECIES

Canine

Thank you for this referral. If the clinical or image interpretation does not parallel your findings or if I can be of any further assistance, please contact me.

Sebastian Jawinski, German Board Certified Vet Specialist in Diagnostic Imaging
Sebastian.Jawinski@sonopath.com

BREED

Belgian Malinois

SEX

M

AGE

4 Years

INTERPRETED BY

Sebastian Jawinski,
German Board
Certified Vet
Specialist in
Diagnostic Imaging

HOSPITAL NAME

Points East West
Veterinary Services

REFERRING VET

Davis Lane

INVOICE

47337

DATE

9-2-21