

**PATIENT**

Cristiano Maldonado

**SPECIES**

Canine

**BREED**

Maltese

**SEX**

Male Neutered

**AGE**

1 Year

**INTERPRETED BY**

Sebastian Jawinski,  
German Board  
Certified Vet  
Specialist in  
Diagnostic Imaging

**HOSPITAL NAME**

Mobile Pet Imaging

**REFERRING VET**

Meaux

**INVOICE**

47267

**DATE**

9-1-21

**PRESENTING CLINICAL SIGNS**

Presented to surgeon. Mildly increased liver enzymes, underweight, elevated bile acids. Hx of being a picky eater, some vomiting, and diarrhea in the course of his workup.

Abnormal PE/Chem/CBC/UA Results: BCS 2/5 Labs: TP 5.1, ALT 166, AST 62, GGT 18 Bile acids pre 80, post 53.9 \*\*\* Slow recovery from anesthesia despite not giving any premedication drugs. Only propofol and Isoflurane used during the procedure.

**COMPUTED TOMOGRAPHIC STUDY OF THE ABDOMEN**

Pre/post contrast studies provided for review.

**COMPUTED TOMOGRAPHIC FINDINGS**

Liver and spleen show normal findings in terms of size, surface, shape and contrast behavior. Gallbladder is inconspicuous without evidence of cholestasis.

Liver vasculature, caudal vena cava, renal veins, the portal and azygos vein present a regular course and are inconspicuous.

Pancreas presents normal size and shape with a smooth surface. The peripancreatic fat tissue and omentum are inconspicuous.

Unremarkable presentation of the bilaterally symmetrical kidneys. Adrenal glands are in normal limits.

As far as can be assessed, the stomach and all parts of intestine are regularly presented without any indication of a wall thickening or a mass. There are no signs of an obstructive or functional ileus.

Ureters, urinary bladder, trigonum and urethra are presented as expected. There is no evidence of cystic calculi.

Abdominal lymph nodes have no particular findings. Signs of peritoneal/retroperitoneal effusion or free gas are not recognized.

**COMPUTED TOMOGRAPHIC DIAGNOSIS**

- Normal findings of the abdomen

**INTERPRETATION OF THE FINDINGS & FURTHER RECOMMENDATIONS**

The CT findings show no evidence of a PSS.



**PATIENT**

Cristiano Maldonado

**SPECIES**

Canine

**BREED**

Maltese

**SEX**

Male Neutered

**AGE**

1 Year

**INTERPRETED BY**

Sebastian Jawinski,  
German Board  
Certified Vet  
Specialist in  
Diagnostic Imaging

**HOSPITAL NAME**

Mobile Pet Imaging

**REFERRING VET**

Meaux

**INVOICE**

47267

**DATE**

9-1-21





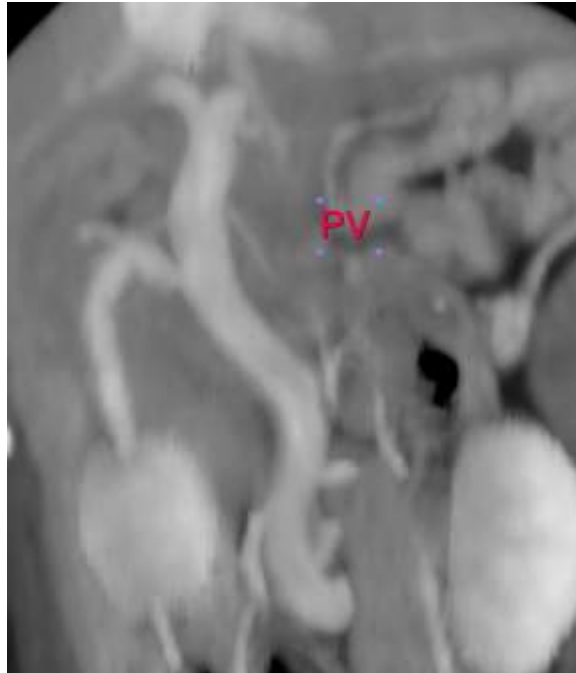

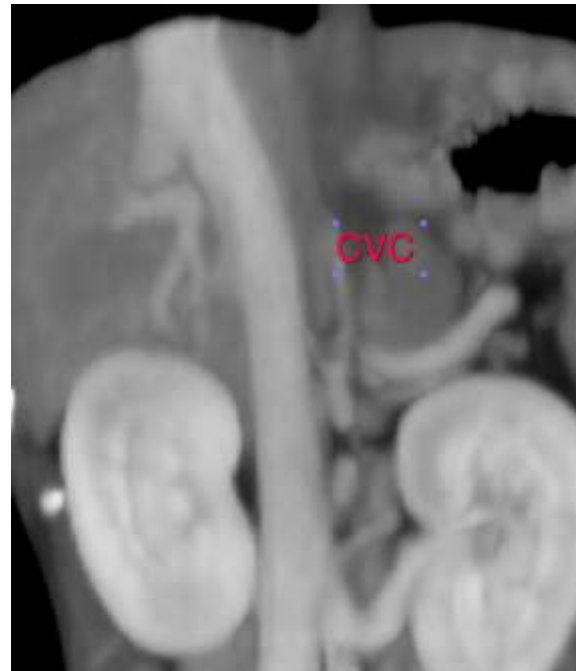

**PATIENT**

Cristiano Maldonado

The information and recommendations provided are based on the images presented by the referring veterinarian. No evaluation can be communicated regarding pathology that was not visible in the image/video clips provided.

**SPECIES**

Canine

Thank you for this referral. If the clinical or image interpretation does not parallel your findings or if I can be of any further assistance, please contact me.

**Sebastian Jawinski, German Board Certified Vet Specialist in Diagnostic Imaging**  
Sebastian.Jawinski@sonopath.com

**BREED**

Maltese

**SEX**

Male Neutered

**AGE**

1 Year

**INTERPRETED BY**

Sebastian Jawinski,  
German Board  
Certified Vet  
Specialist in  
Diagnostic Imaging

**HOSPITAL NAME**

Mobile Pet Imaging

**REFERRING VET**

Meaux

**INVOICE**

47267

**DATE**

9-1-21