



## PATIENT

Beauty Beddall

## SPECIES

Canine

## BREED

German Shepherd

## SEX

Female

## AGE

10 Years

## WEIGHT

23 kg

## INTERPRETED BY

Sebastian Jawinski,  
German Board  
Certified Vet Specialist  
in Diagnostic Imaging

## IMAGING PERFORMED BY

Olivia Jarvis

## HOSPITAL NAME

Animal Trust Ellesmere  
Port

## REFERRING VET

Dr. Amber Mahon

## INVOICE

35526

## DATE

11/14/25

## PRESENTING CLINICAL SIGNS

History: Several day hx of vomiting, lethargy and inappetence, Referral vets suspected after scan splenic mass.

Abnormal PE/Chem/CBC/UA Results: bloods show ALP 1,345, neutrophils 13.52.

## COMPUTED TOMOGRAPHIC STUDY OF THE CHEST AND ABDOMEN

The displaced spine shows severe degenerative findings with ventral spondylosis formation. Signs of an aggressive lesion at the level of the bony structures are not noted.

The pulmonary structures show multiple small, mineral dense lesions throughout all lung parts. Relevant nodular changes are not recognized. The right cauda lung lobe presents a peri bronchial infiltrate in its ventral tip with indicated calcifications. Free pleural fluid is not noted. The mediastinal lymph nodes are mildly enlarged. The heart base is inconspicuous. The thoracic borders are intact, including the diaphragm.

The right lateral abdomen presents a cystic lesion of 7.6 x 4.9 cm, likely originating from the right lateral liver. There are multiple cystic areas noted with an indicated ring enhancement. The peritoneal cavity shows mild effusion/free fluid. The portal lymph nodes and the para-aortic lymph nodes are moderately enlarged. The other parts of the liver are inconspicuous. The spleen does not show particular findings. All other abdominal organs are inconspicuous. The great vessels are unremarkable.

## COMPUTED TOMOGRAPHIC DIAGNOSIS

- Suspected malignant lesion right lateral liver
- Moderate portal, mediastinal as well as para-aortic lymph adenomegaly
- Suspected peritoneal hemorrhage
- Pulmonary osteomas
- Focal bronchopneumonia right caudal lung lobe

## INTERPRETATION OF THE FINDINGS & FURTHER RECOMMENDATIONS

The cystic lesions of the right lateral liver lobe are highly suspicious for a neoplastic lesion. Cystic adenocarcinoma is a potential differential, others are possible (for example hemangiosarcoma). The enlargement of the lymph nodes is an indirect sign for regional and distant metastases. The free peritoneal fluid indicates peritoneal hemorrhage. Perifocal peritonitis/effusion are less likely. These findings match with the reported patient's history and symptoms.

There are multiple pulmonary osteomas noted without signs of pulmonary metastases. The peri bronchial infiltrate and calcifications in the right caudal lung lobe are consistent with a chronic inflammatory issue as seen with foreign body aspiration and/or focal local bronchopneumonia. The suspicion of peritoneal hemorrhage would be an indication for surgery (ultrasound guided aspiration possible?). I do suspect lymph node metastases. With that curative surgery may not be possible.



## PATIENT

Beauty Beddall

## SPECIES

Canine

## BREED

German Shepherd

## SEX

Female

## AGE

10 Years

## WEIGHT

23 kg

## INTERPRETED BY

Sebastian Jawinski,  
German Board  
Certified Vet Specialist  
in Diagnostic Imaging

## IMAGING PERFORMED BY

Olivia Jarvis

## HOSPITAL NAME

Animal Trust Ellesmere  
Port

## REFERRING VET

Dr. Amber Mahon

## INVOICE

35526

## DATE

11/14/25





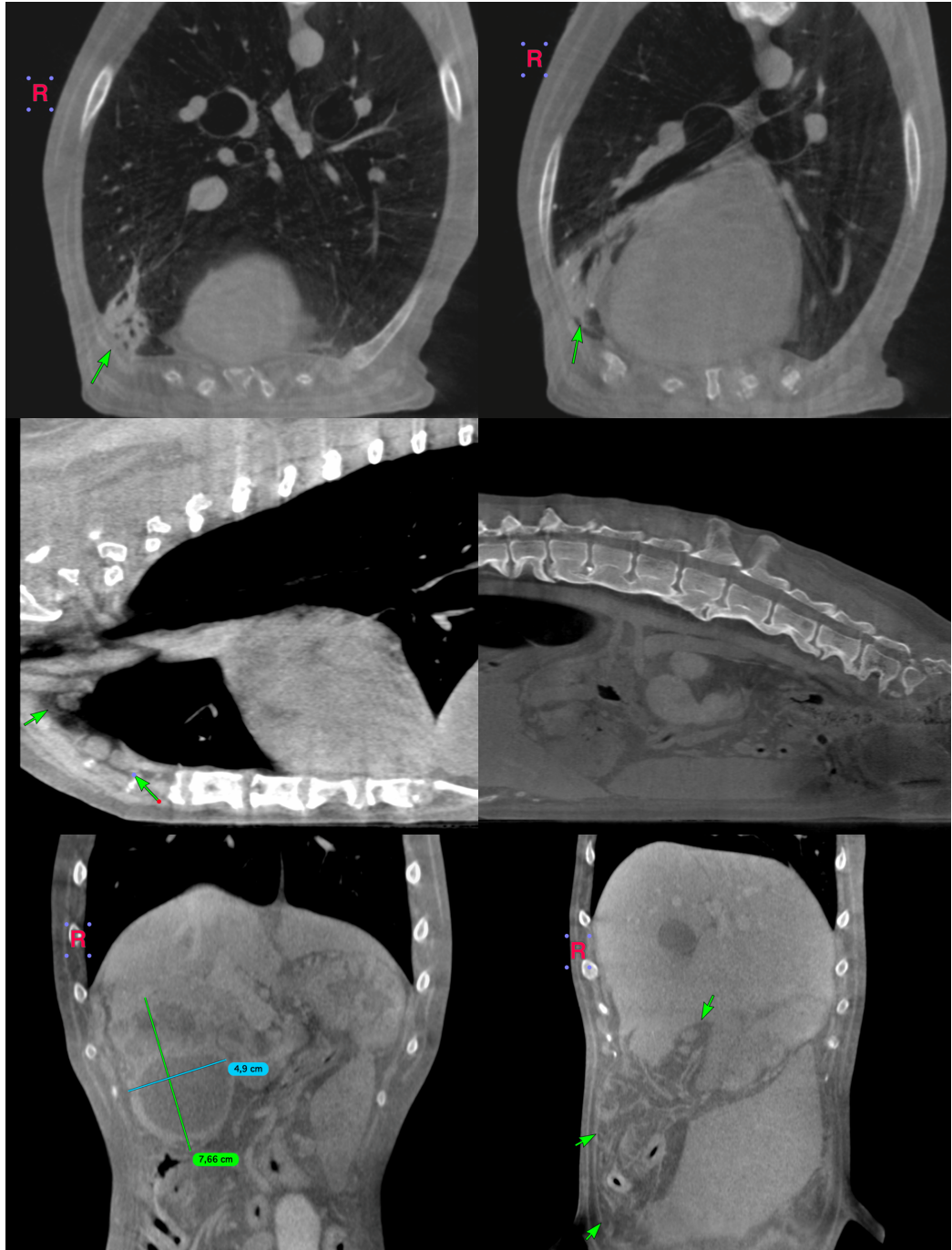

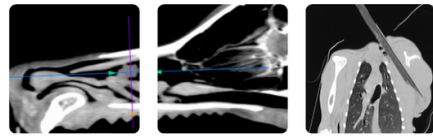

## PATIENT

Beauty Beddall

## SPECIES

Canine

## BREED

German Shepherd

## SEX

Female

## AGE

10 Years

## WEIGHT

23 kg

## INTERPRETED BY

Sebastian Jawinski,  
German Board  
Certified Vet Specialist  
in Diagnostic Imaging

## IMAGING PERFORMED BY

Olivia Jarvis

## HOSPITAL NAME

Animal Trust Ellesmere  
Port

## REFERRING VET

Dr. Amber Mahon

## INVOICE

35526

## DATE

11/14/25



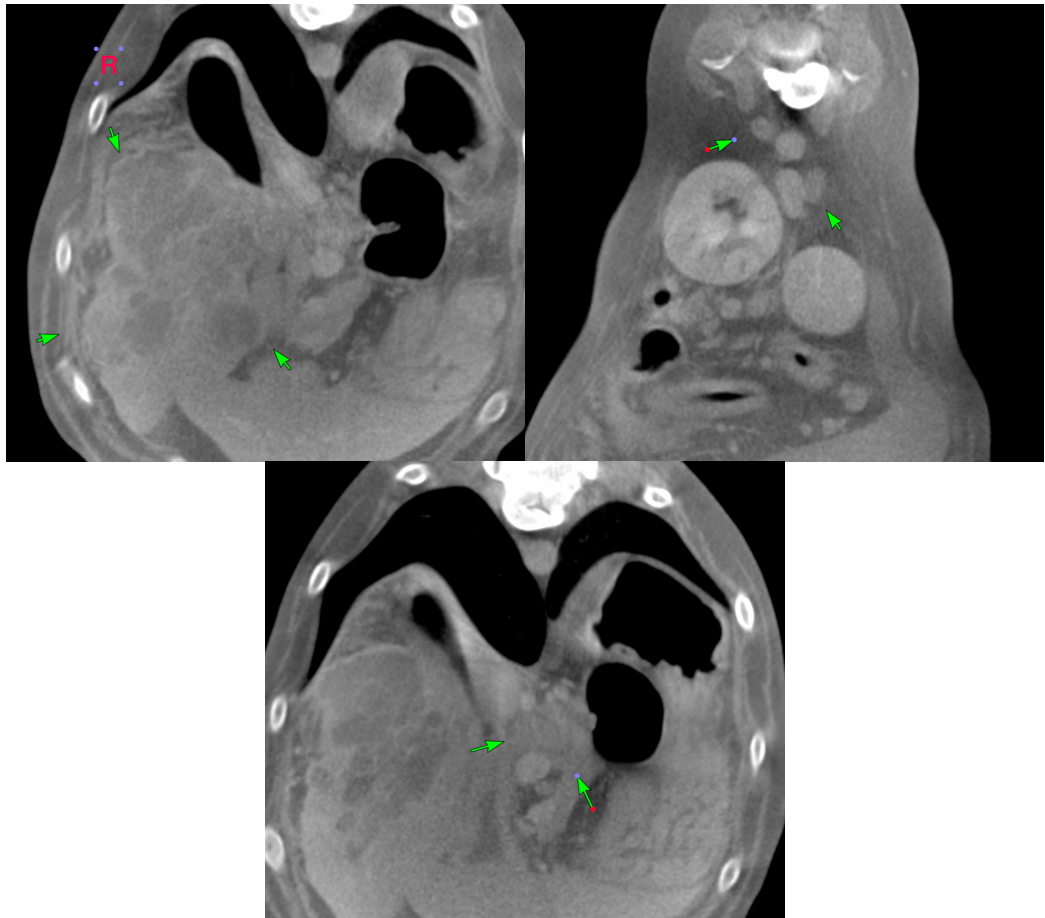

The information and recommendations provided are based on the images presented by the referring veterinarian/sonographer. No evaluation can be communicated regarding pathology that was not visible in the image/video clips provided.

Thank you for this referral. If the clinical or image interpretation does not parallel your findings or if I can be of any further assistance, please contact me.

**Sebastian Jawinski, German Board Certified Vet Specialist in Diagnostic Imaging**  
[info@sonopath.com](mailto:info@sonopath.com)