



PATIENT

Trubble Silva

SPECIES

Canine

BREED

French Bulldog

SEX

Neutered male

AGE

12 years

WEIGHT

34.3 lbs

INTERPRETED BY

Remo Lobetti, BVSc,
MMedVet (Med),
PhD, Dipl. ECVIM

IMAGING PERFORMED BY

Vincent Ravancho, CVT

HOSPITAL NAME

St Georges VH

REFERRING VET

Dr. Ng

INVOICE

78087

DATE

5/28/26

PRESENTING CLINICAL SIGNS

History: Screening thoracic rads for panting, bronchial pattern. See Abdominal Liver mineralization.
r/o gb -liths

Chol 336. USG - 1.047, Struvites 11-20, 3+ protein, UPC 0.7

ULTRASONOGRAPHIC EXAMINATION OF THE ABDOMEN

Urinary System

The urinary bladder is small with a normal thickness and smooth appearance of the wall. Normal anechoic urine with no sediment or uroliths evident.

Normal appearance of the trigone area, proximal urethra, and iliac blood vessels.

Normal appearance and size of the iliac lymph nodes. Ureters not visualized, which can be considered a normal finding.

Normal renal size (left measured 5.7 cm, right measured 5.9 cm), architecture, echogenic appearance, cortico-medullary differentiation, which maintains a 1:3 cortex to medulla ratio, pelvis, and capsule. No infarcts, mineralization or renoliths evident. Normal color flow pattern is evident in both kidneys.

Small, hypoechoic prostate measuring 0.9 cm in width.

Adrenal Glands

Normal shape, echogenic appearance, size, position, and appearance of the visible peri-adrenal vasculature. Left adrenal gland measured 0.67 cm and 0.45 cm in width. The right adrenal gland measured 2.14 cm in length x 0.74 cm in width.

Spleen

Normal size and echogenic appearance. Smooth homogenous parenchyma and regular curvilinear capsule. Normal volume of the splenic vasculature without any overt congestion or thrombosis evident. No inflammatory, neoplastic, infarction, or infiltrative changes evident. The spleen measured 1.5 cm in width.

Liver

Normal size, echogenic appearance, portal markings, and regular curvilinear capsule. No nodules or masses evident. Normal appearance of the hepatic and portal vasculature.



PATIENT

Trubble Silva

SPECIES

Canine

BREED

French Bulldog

SEX

Neutered male

AGE

12 years

WEIGHT

34.3 lbs

INTERPRETED BY

Remo Lobetti, BVSc,
MMedVet (Med),
PhD, Dipl. ECVIM

IMAGING PERFORMED BY

Vincent Ravancho, CVT

HOSPITAL NAME

St Georges VH

REFERRING VET

Dr. Ng

INVOICE

78087

DATE

5/28/26

Gallbladder

The gallbladder is full containing a large amount of non-adhered, hyperechogenic and hypoechogenic sediment as well as a small, non-obstructive cholelith. Normal thickness and echogenic appearance of the wall. Normal size and appearance of the cystic and common bile duct.

Gastrointestinal

Normal appearance of the stomach, duodenum, small intestine, ileo-cecal junction, and colon with no loss of layering, 1:3 muscularis to mucosa ratio, normal wall thickness and peristaltic activity, and no distension of the lumen.

Pancreas

The visible sections of the pancreas are of normal size and echogenic appearance with a regular capsule. Normal echogenic appearance of the mesentery and fat surrounding the pancreas.

Free Abdomen

Normal mesenteric lymph nodes.

No ascites evident.

Irregular, mottled echogenic, poorly vascularized mass like structure in the caudal abdomen measuring 2.0 x 3.8 cm in size.

ULTRASONOGRAPHIC FINDINGS

- Caudal abdominal mass.
- Gallbladder sediment.
- Cholelith

INTERPRETATION OF THE FINDINGS & FURTHER RECOMMENDATIONS

Etiologies for the caudal abdominal mass would be previous episode of steatitis, granuloma organized hematoma and possible emerging neoplasia Both the gallbladder sediment and the cholelith can be considered incidental finding. However, monitoring of the gallbladder sediment for the development of a mucocele would be recommended.

Further assessment would be FNA cytology of the caudal abdominal mass.

Specific therapy would be dependent on an etiological diagnosis.



PATIENT

Trubble Silva

SPECIES

Canine

BREED

French Bulldog

SEX

Neutered male

AGE

12 years

WEIGHT

34.3 lbs

INTERPRETED BY

Remo Lobetti, BVSc,
MMedVet (Med),
PhD, Dipl. ECVIM

IMAGING PERFORMED BY

Vincent Ravancho, CVT

HOSPITAL NAME

St Georges VH

REFERRING VET

Dr. Ng

INVOICE

78087

DATE

5/28/26





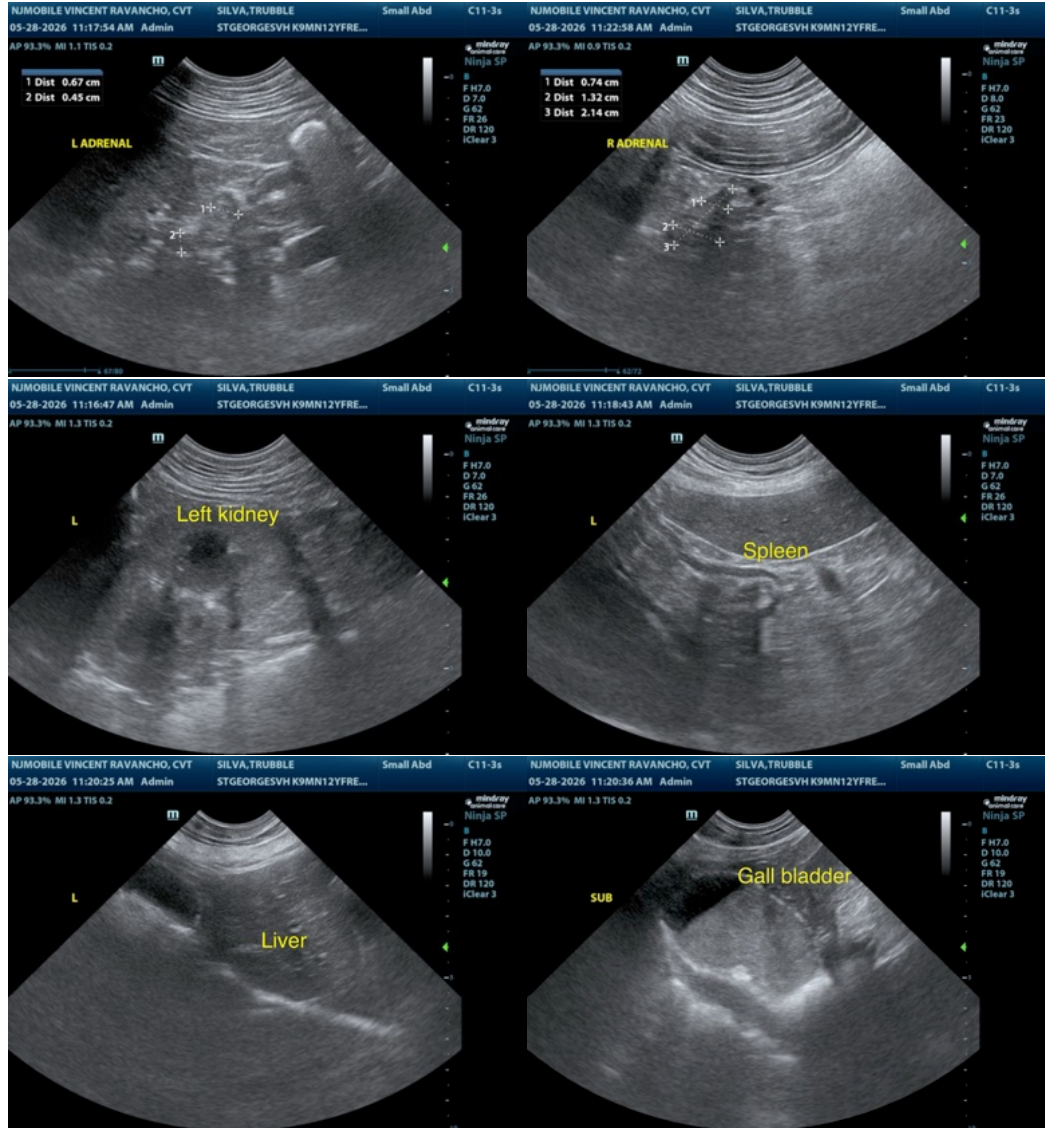

PATIENT

Trubble Silva

SPECIES

Canine

BREED

French Bulldog

SEX

Neutered male

AGE

12 years

WEIGHT

34.3 lbs

INTERPRETED BY

Remo Lobetti, BVSc,
MMedVet (Med),
PhD, Dipl. ECVIM

IMAGING PERFORMED BY

Vincent Ravancho, CVT

HOSPITAL NAME

St Georges VH

REFERRING VET

Dr. Ng

INVOICE

78087

DATE

5/28/26



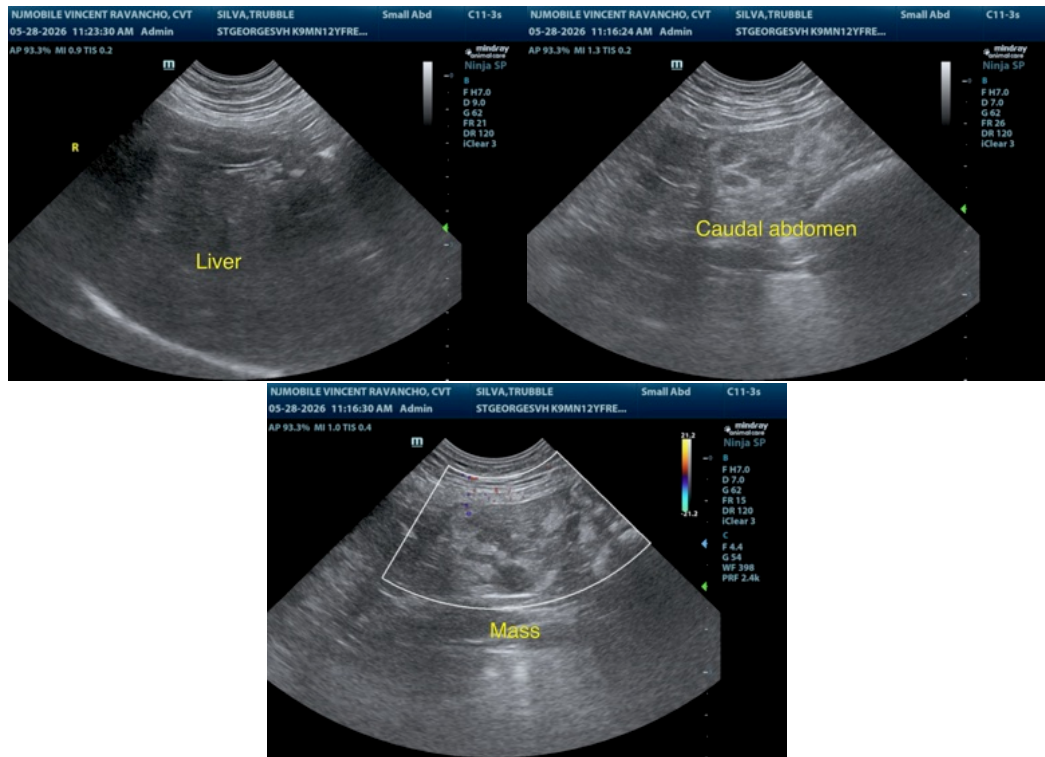

The information and recommendations provided are based on the images presented by the referring veterinarian/sonographer. No evaluation can be communicated regarding pathology that was not visible in the image/video clips provided.

Thank you for this referral. If the clinical or image interpretation does not parallel your findings or if I can be of any further assistance please contact me.

Remo Lobetti, BVSc, MMedVet (Med), PhD, Dipl. ECVIM (Internal Medicine)

info@sonopath.com