



PATIENT

Bailey Archer

SPECIES

Canine

BREED

Husky Mix

SEX

Spayed female

AGE

11 years

WEIGHT

46.5 lbs

INTERPRETED BY

Remo Lobetti, BVSc,
 MMedVet (Med),
 PhD, Dipl. ECVIM

IMAGING PERFORMED BY

Kerri Becker

HOSPITAL NAME

Veterinary Wellness
 Center GlenRock

REFERRING VET

Dr. Sepulveda

INVOICE

68719

DATE

11/17/25

PRESENTING CLINICAL SIGNS

History: Abd. Mass

Abnormal PE/Chem/CBC/UA Results: RBC-5.26 HCT-32.9 HGB-11.7 Retic-203 WBC-18.21 Neut-14.14 Mon-1.63 PLT-118 Gluc-152 HGB-11.7 Retic-203 A:T-519 ALP->2K GGT-233

ULTRASONOGRAPHIC EXAMINATION OF THE ABDOMEN

Urinary System

The urinary bladder is small with a normal thickness and smooth appearance of the wall. Normal anechoic urine with no sediment or uroliths evident.

Normal appearance of the trigone area, proximal urethra, and iliac blood vessels.

Normal appearance and size of the iliac lymph nodes. Ureters not visualized, which can be considered a normal finding.

Normal renal size (left measured 4.9 cm, right measured 4.8 cm), architecture, echogenic appearance, cortico-medullary differentiation, which maintains a 1:3 cortex to medulla ratio, pelvis, and capsule. No infarcts, mineralization or renoliths evident. Normal color flow pattern is evident in both kidneys.

Adrenal Glands

Normal shape, echogenic appearance, size, position, and appearance of the visible peri-adrenal vasculature. Left adrenal gland measured 2.21 cm in length x 0.44 cm and 0.41 cm in width. The right adrenal gland measured 2.27 cm in length x 0.47 cm in width.

Spleen

The spleen is absent (previous splenectomy). Normal appearance of the anatomical area of the spleen.

Liver

Large, irregular, mottled echogenic mass in the caudal aspect of the right lobe measuring 6.0 x 9.0 cm in size. The rest of the liver is of normal size maintaining a normal echogenic appearance, portal markings and a regular curvilinear capsule. No nodules or additional masses evident. Normal appearance of the hepatic and portal vasculature.

Gallbladder

The gallbladder is full containing a small amount of non-adhered, hyperechogenic sediment. Normal thickness and echogenic appearance of the wall. Normal size and appearance of the cystic and common bile duct.



PATIENT

Bailey Archer

SPECIES

Canine

BREED

Husky Mix

SEX

Spayed female

AGE

11 years

WEIGHT

46.5 lbs

INTERPRETED BY

Remo Lobetti, BVSc,
MMedVet (Med),
PhD, Dipl. ECVIM

IMAGING PERFORMED BY

Kerri Becker

HOSPITAL NAME

Veterinary Wellness
Center GlenRock

REFERRING VET

Dr. Sepulveda

INVOICE

68719

DATE

11/17/25

Gastrointestinal

Normal appearance of the stomach, duodenum, small intestine, ileo-cecal junction, and colon with no loss of layering, 1:3 muscularis to mucosa ratio, normal wall thickness and peristaltic activity, and no distension of the lumen.

Pancreas

The pancreas is not clearly visualized, but the visible sections of the pancreas are of normal size and echogenic appearance with a regular capsule. Normal echogenic appearance of the mesentery and fat surrounding the pancreas.

Free Abdomen

Normal mesenteric lymph nodes.

No ascites evident.

ULTRASONOGRAPHIC FINDINGS

- Hepatic mass.
- Gallbladder sediment.

INTERPRETATION OF THE FINDINGS & FURTHER RECOMMENDATIONS

The most likely etiology for the hepatic mass would be neoplasia with granuloma and organized hematoma a less likely differential diagnosis.

The gallbladder sediment can be considered an incidental finding.

Further assessment would be echocardiography to evaluate the right atrium and right auricle and FNA cytology of the mass.

Specific therapy would be dependent on an etiological diagnosis. If surgery is being contemplated for the mass, then a CT scan would be recommended.



PATIENT

Bailey Archer

SPECIES

Canine

BREED

Husky Mix

SEX

Spayed female

AGE

11 years

WEIGHT

46.5 lbs

INTERPRETED BY

Remo Lobetti, BVSc,
 MMedVet (Med),
 PhD, Dipl. ECVIM

IMAGING PERFORMED BY

Kerri Becker

HOSPITAL NAME

Veterinary Wellness
 Center GlenRock

REFERRING VET

Dr. Sepulveda

INVOICE

68719

DATE

11/17/25





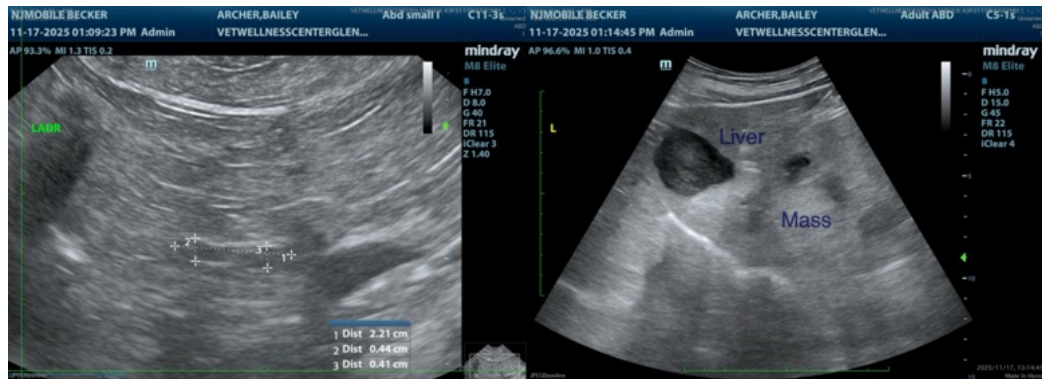

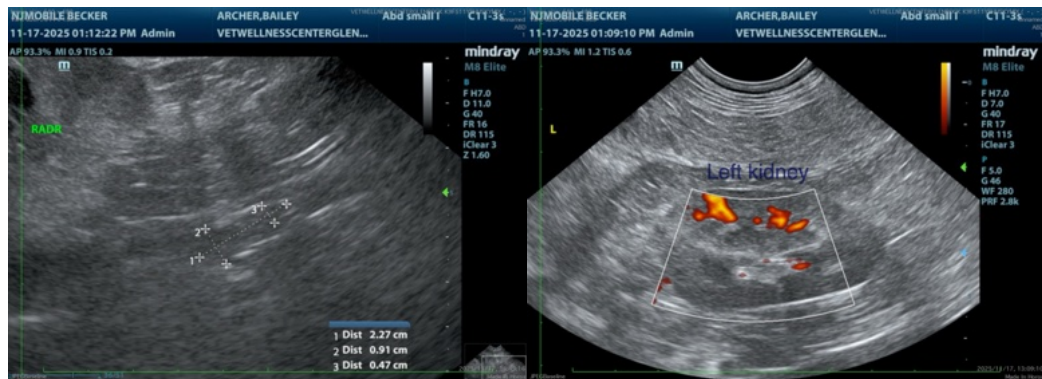

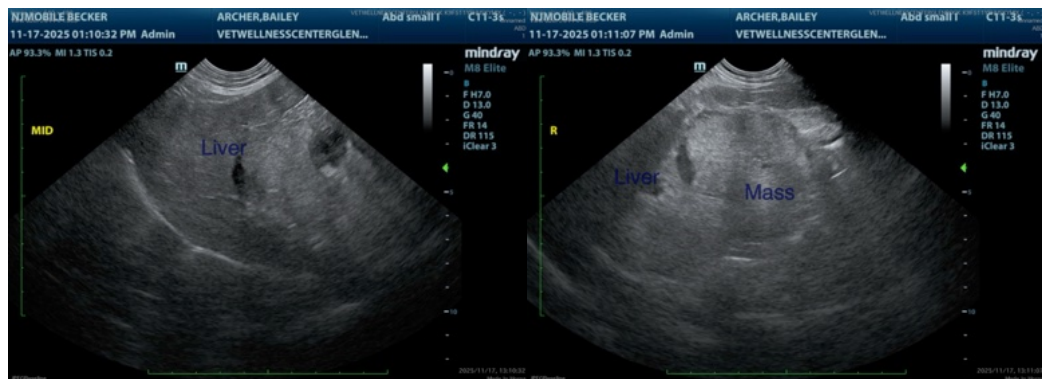

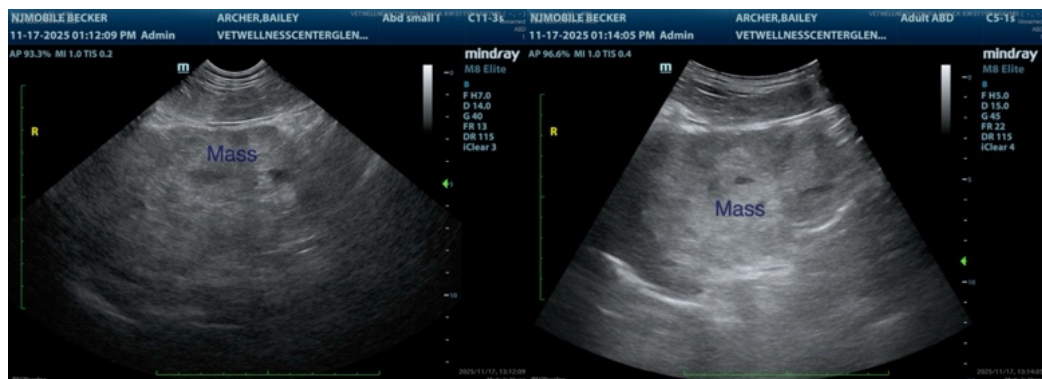

PATIENT

Bailey Archer

SPECIES

Canine

BREED

Husky Mix

SEX

Spayed female

AGE

11 years

WEIGHT

46.5 lbs

INTERPRETED BY

Remo Lobetti, BVSc,
MMedVet (Med),
PhD, Dipl. ECVIM

**IMAGING
PERFORMED BY**

Kerri Becker

HOSPITAL NAME

Veterinary Wellness
Center GlenRock

REFERRING VET

Dr. Sepulveda

INVOICE

68719

DATE

11/17/25

The information and recommendations provided are based on the images presented by the referring veterinarian/sonographer. No evaluation can be communicated regarding pathology that was not visible in the image/video clips provided.

Thank you for this referral. If the clinical or image interpretation does not parallel your findings or if I can be of any further assistance please contact me.

Remo Lobetti, BVSc, MMedVet (Med), PhD, Dipl. ECVIM (Internal Medicine)

info@sonopath.com