



**PATIENT PRESENTING CLINICAL SIGNS**

Leo David Possible FB.

**SPECIES ULTRASONOGRAPHIC EXAMINATION OF THE ABDOMEN**

Canine

**Urinary System**

**BREED**

Full urinary bladder with a normal thickness and smooth appearance of the wall. Normal anechoic urine with no sediment or uroliths evident.

Husky

Normal appearance of the trigone area, proximal urethra (1.0 cm), and iliac blood vessels.

**SEX**

Neutered Male

Normal appearance and size of the iliac lymph nodes. Ureters not visualized, which can be considered a normal finding.

**AGE**

4 Years 9 Months

Normal renal size, architecture, echogenic appearance, cortico-medullary differentiation, which maintains a 1:3 cortex to medulla ratio, pelvis, and capsule. No infarcts, mineralization or renoliths evident. The left kidney measured 6.8 cm. The right kidney measured 6.0 cm.

**WEIGHT**

75.5 Pounds

**Reproductive System**

Small, hypoechogenic prostate.

**Adrenal Glands**

Normal shape, echogenic appearance, size, position, and appearance of the visible peri-renal vasculature. The left adrenal gland measured 0.53 cm. The right adrenal gland measured 0.43 cm.

**Spleen**

Normal size (2.1 cm) and echogenic appearance. Smooth homogenous parenchyma and regular curvilinear capsule. Normal volume of the splenic vasculature without any overt congestion or thrombosis evident. No inflammatory, neoplastic, infarction, or infiltrative changes evident.

**Liver**

Normal size, echogenic appearance, portal markings, and regular curvilinear capsule. No nodules or masses evident. Normal appearance of the hepatic and portal vasculature.

**Gallbladder**

Full containing normal anechoic bile. Normal thickness and echogenic appearance of the wall. Normal size and appearance of the cystic and common bile duct.

**Gastrointestinal**

Normal appearance of the stomach, duodenum, small intestine, ileo-cecal junction, and colon with no loss of layering, 1:3 muscularis to mucosa ratio, normal wall thickness and peristaltic activity, and no distension of the lumen. Gas is noted within the lumen of the colon. Stomach wall measured 0.47 cm. Duodenum wall measured 0.48 cm. Jejunum wall measured 0.33 cm.

**INTERPRETED BY**

Remo Lobetti, BVSc,  
MMedVet (Med),  
PhD, Dipl. ECVIM

**IMAGING PERFORMED BY**

Dr. Wiseman

**HOSPITAL NAME**

Mobile Vet Imaging

**REFERRING VET**

Dr. Lera

**INVOICE**

44791

**DATE**

8/18/23



**PATIENT** *Pancreas*

Leo David Normal size and echogenic appearance. Regular capsule. Normal echogenic appearance of the mesentery and fat surrounding the pancreas.

**SPECIES** *Free Abdomen*

Canine Normal mesenteric lymph nodes.

**BREED** No ascites evident.

**HUSKY** **ULTRASONOGRAPHIC FINDINGS**

**SEX** • None

Neutered Male **INTERPRETATION OF THE FINDINGS & FURTHER RECOMMENDATIONS**

Normal ultrasound examination of the abdomen with no obvious etiology for the presenting clinical signs. Non-specific gastroenteritis (dietary indiscretion, viral, toxins) should be considered.

4 Years 9 Months

**WEIGHT**

75.5 Pounds

**INTERPRETED BY**

Remo Lobetti, BVSc,  
MMedVet (Med),  
PhD, Dipl. ECVIM

**IMAGING PERFORMED BY**

Dr. Wiseman

**HOSPITAL NAME**

Mobile Vet Imaging

**REFERRING VET**

Dr. Lera

**INVOICE**

44791

**DATE**

8/18/23





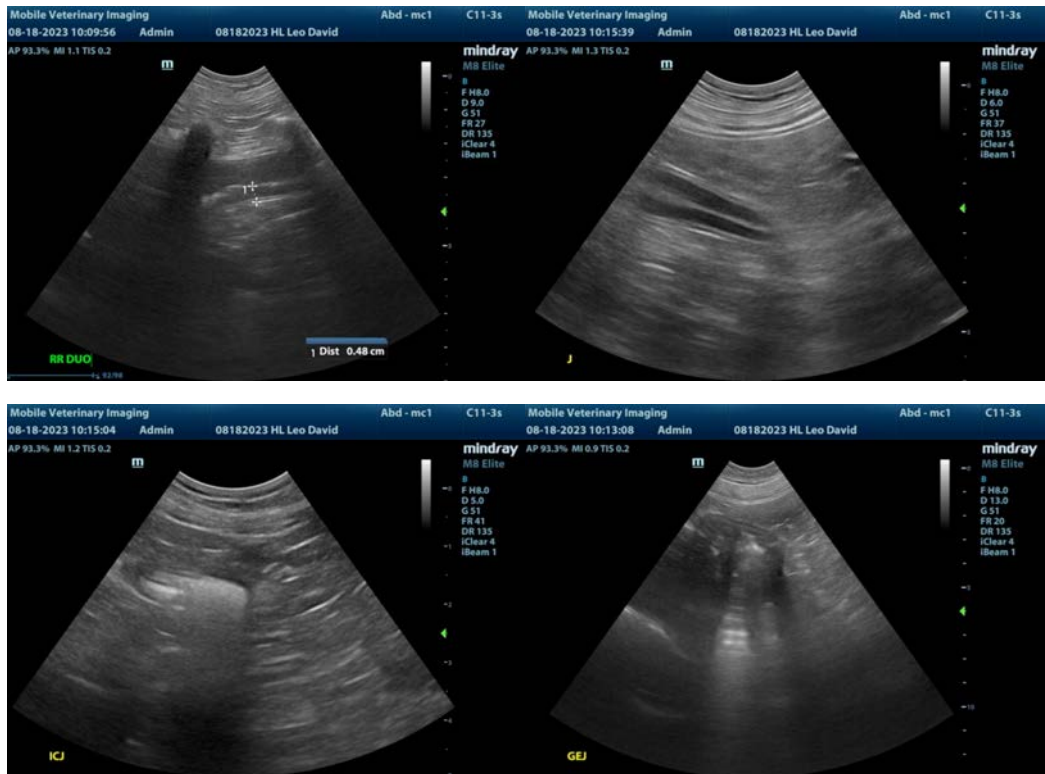

**PATIENT**

Leo David

**SPECIES**

Canine

**BREED**

Husky

**SEX**

Neutered Male

**AGE**

4 Years 9 Months

**WEIGHT**

75.5 Pounds

**INTERPRETED BY**

Remo Lobetti, BVSc,  
MMedVet (Med),  
PhD, Dipl. ECVIM

**IMAGING PERFORMED BY**

Dr. Wiseman

**HOSPITAL NAME**

Mobile Vet Imaging

**REFERRING VET**

Dr. Lera

**INVOICE**

44791

**DATE**

8/18/23



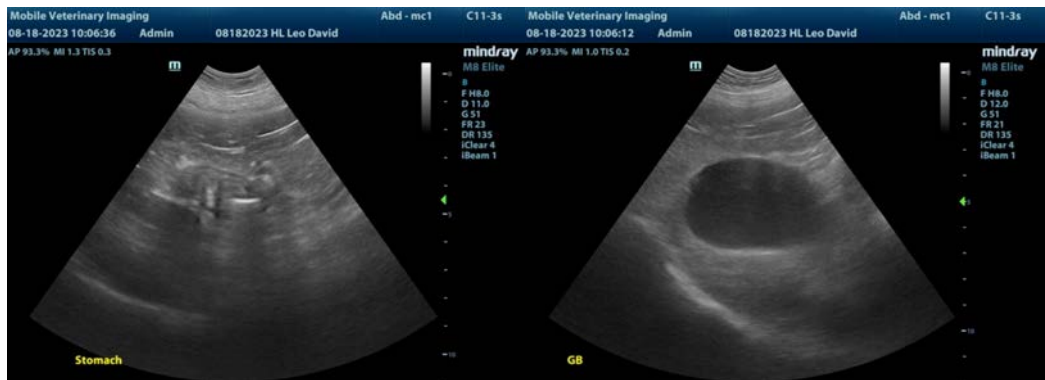

The information and recommendations provided are based on the images presented by the referring veterinarian. No evaluation can be communicated regarding pathology that was not visible in the image/video clips provided.

Thank you for this referral. If the clinical or image interpretation does not parallel your findings or if I can be of any further assistance, please contact me.

Remo Lobetti, BVSc, MMedVet (Med), PhD, Dipl. ECVIM (Internal Medicine)

[info@sonopath.com](mailto:info@sonopath.com)