



| PATIENT | PRESENTING CLINICAL SIGNS |
|---|---|
| Teddy Strickland | History / reason for ultrasound: Vomiting and pooping out pieces of rubber mulch |
| SPECIES | ULTRASONOGRAPHIC EXAMINATION OF THE ABDOMEN |
| Canine | Urinary System |
| BREED | The urinary bladder is full, with a normal thickness and smooth appearance of the wall. Normal anechoic urine with no sediment or uroliths evident. The urinary bladder wall measured 0.10 cm. |
| Schnauzer | Normal appearance of the trigone area, proximal urethra, and iliac blood vessels. |
| SEX | Normal appearance and size of the iliac lymph nodes. Ureters not visualized, which can be considered a normal finding. |
| Neutered Male | Normal renal size (left kidney 3.50 cm) (right kidney 3.40 cm), architecture, echogenic appearance, cortico-medullary differentiation, which maintains a 1:3 cortex to medulla ratio, pelvis, and capsule. No infarcts, mineralization or renoliths evident. |
| AGE | |
| 10 years | |
| WEIGHT | |
| NP | Reproductive System |
| | Small hypoechoic prostate (0.90 cm). |
| INTERPRETED BY | Adrenal Glands |
| Remo Lobetti, BVSc, MMedVet (Med), PhD, Dipl. ECVIM | Normal shape, echogenic appearance, size (left 0.60 cm) (right 0.69 cm), position, and appearance of the visible peri-renal vasculature. |
| IMAGING PERFORMED BY | Spleen |
| Brent Crutchfield, DVM | Normal size and echogenic appearance. Smooth homogenous parenchyma and regular curvilinear capsule. Normal volume of the splenic vasculature without any overt congestion or thrombosis evident. No inflammatory, neoplastic, infarction, or infiltrative changes evident. |
| HOSPITAL NAME | Liver |
| Mobile Veterinary Imaging | Normal size, echogenic appearance, portal markings, and regular curvilinear capsule. No nodules or masses evident. Normal appearance of the hepatic and portal vasculature. |
| REFERRING VET | Gallbladder |
| Dr. Cail, DVM | The gallbladder is full, containing normal anechoic bile. Normal thickness and echogenic appearance of the wall. Normal size and appearance of the cystic and common bile duct. The gallbladder wall measured 0.10 cm. |
| INVOICE | Gastrointestinal |
| 13576 | Normal appearance of the stomach (0.47 cm), duodenum (0.51 cm), jejunum (0.48 cm), small intestine, ileocecal junction, and colon (0.30 cm) with no loss of layering, 1:3 muscularis to mucosa ratio, normal wall thickness and peristaltic activity, and no distension of the lumen. |
| DATE | Pancreas |
| 7.6.23 | Enlarged with a hypoechoic appearance and irregular capsule. Hyperechoic appearance of the mesentery and fat surrounding the pancreas. |
| | Free Abdomen |
| | Normal mesenteric lymph nodes. |



PATIENT No ascites evident.

Teddy Strickland **ULTRASONOGRAPHIC FINDINGS**

SPECIES Primary Findings

Canine • Pancreatitis

BREED Secondary Findings

Schnauzer • None

SEX

Neutered Male

AGE

10 years

WEIGHT

NP

INTERPRETATION OF THE FINDINGS & FURTHER RECOMMENDATIONS

The appearance of the pancreas is consistent with acute pancreatitis.

Further assessment that could be considered would be cPLI/PSL assay.

Management of the pancreatitis would be fluid therapy, opioid analgesics, antiemetics, and feeding a low-fat intestinal diet. The use of fuzapladib (Panoquell), which is a novel drug for controlling clinical signs in dog with acute pancreatitis, could also be considered.

INTERPRETED BY

Remo Lobetti, BVSc,
MMedVet (Med),
PhD, Dipl. ECVIM

IMAGING PERFORMED BY

Brent Crutchfield,
DVM

HOSPITAL NAME

Mobile Veterinary
Imaging

REFERRING VET

Dr. Cail, DVM

INVOICE

13576

DATE

7.6.23



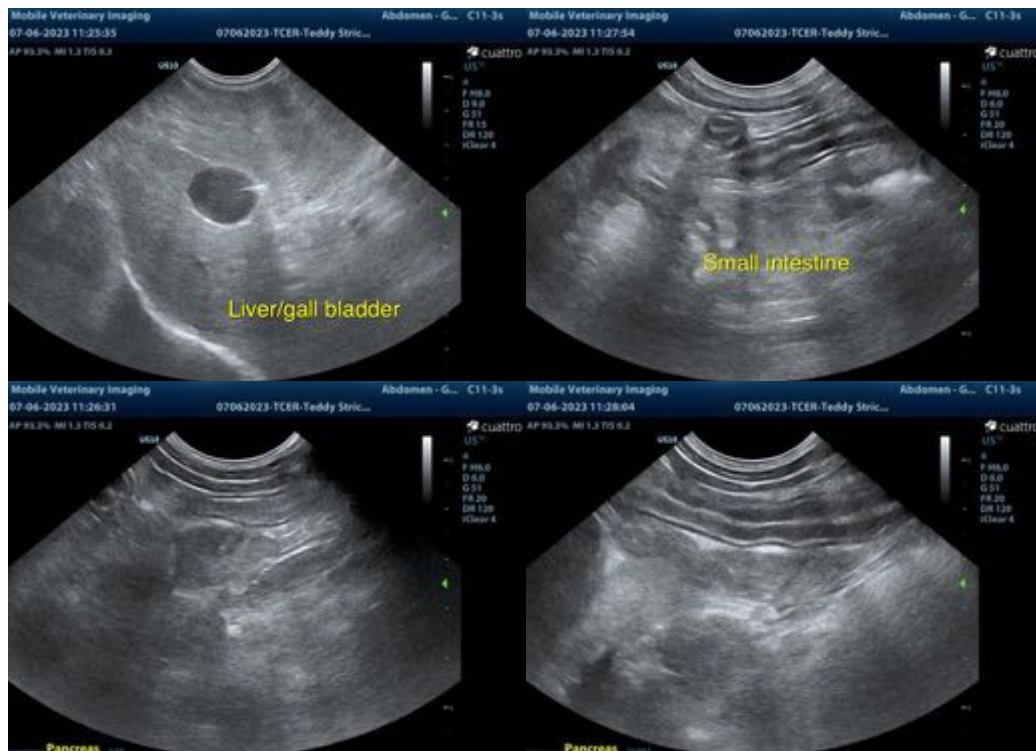

The information and recommendations provided are based on the images presented by the referring veterinarian. No evaluation can be communicated regarding pathology that was not visible in the image/video clips provided.



PATIENT

Thank you for this referral. If the clinical or image interpretation does not parallel your findings or if I can be of any further assistance, please contact me.

Teddy Strickland

SPECIES

Remo Lobetti, BVSc, MMedVet (Med), PhD, Dipl. ECVIM (Internal Medicine)
info@sonopath.com

Canine

BREED

Schnauzer

SEX

Neutered Male

AGE

10 years

WEIGHT

NP

INTERPRETED BY

Remo Lobetti, BVSc,
MMedVet (Med),
PhD, Dipl. ECVIM

**IMAGING
PERFORMED BY**

Brent Crutchfield,
DVM

HOSPITAL NAME

Mobile Veterinary
Imaging

REFERRING VET

Dr. Cail, DVM

INVOICE

13576

DATE

7.6.23