



## PATIENT

Ginger Gillies

## SPECIES

Canine

## BREED

Golden Mix

## SEX

Spayed female

## AGE

11 years

## WEIGHT

33.4 lbs

## INTERPRETED BY

Remo Lobetti, BVSc,  
MMedVet (Med),  
PhD, Dipl. ECVIM

## IMAGING PERFORMED BY

Allison Gomer

## HOSPITAL NAME

Shohola VH

## REFERRING VET

Dr. Demeo

## INVOICE

78450

## DATE

6/8/26

## PRESENTING CLINICAL SIGNS

History: Patient has lost 3 lbs in 3 months. BCS 3/9  
Last labs performed 3 months ago were WNL.

New labs are out pending.

Patient is vomiting multiple times a day. Has hx of vomiting 1x per week but improved on wet food. Now holds nothing down. Has appetite but throws up even water. No hx of FB  
Is lethargic and unthrifty. On exam : tense cranial abdomen.

## ULTRASONOGRAPHIC EXAMINATION OF THE ABDOMEN

### *Urinary System*

The urinary bladder is small with a normal thickness and smooth appearance of the wall. Normal anechoic urine with no sediment or uroliths evident.

Normal appearance of the trigone area, proximal urethra, and iliac blood vessels.

Normal appearance and size of the iliac lymph nodes. Ureters not visualized, which can be considered a normal finding.

Normal renal size (left measured 4.8 cm, right measured 5.2 cm), architecture, echogenic appearance, cortico-medullary differentiation, which maintains a 1:3 cortex to medulla ratio, pelvis, and capsule. No infarcts, mineralization or renoliths evident. Normal color flow pattern is evident in both kidneys.

### *Adrenal Glands*

The adrenal glands are not visualized.

### *Spleen*

Normal size and echogenic appearance. Smooth homogenous parenchyma and regular curvilinear capsule. Normal volume of the splenic vasculature without any overt congestion or thrombosis evident. No inflammatory, neoplastic, infarction, or infiltrative changes evident. The spleen measured 1.4 cm in width.

### *Liver*

Normal size, echogenic appearance, portal markings, and regular curvilinear capsule. No nodules or masses evident. Normal appearance of the hepatic and portal vasculature.

### *Gallbladder*

The gallbladder is small containing normal anechoic bile. Normal thickness and echogenic appearance of the wall. Normal size and appearance of the cystic and common bile duct.



## PATIENT

Ginger Gillies

## SPECIES

Canine

## BREED

Golden Mix

## SEX

Spayed female

## AGE

11 years

## WEIGHT

33.4 lbs

## INTERPRETED BY

Remo Lobetti, BVSc,  
MMedVet (Med),  
PhD, Dipl. ECVIM

## IMAGING PERFORMED BY

Allison Gomer

## HOSPITAL NAME

Shohola VH

## REFERRING VET

Dr. Demeo

## INVOICE

78450

## DATE

6/8/26

## Gastrointestinal

Normal appearance of the stomach, duodenum, small intestine, ileo-cecal junction, and colon with no loss of layering, 1:3 muscularis to mucosa ratio, normal wall thickness and peristaltic activity, and no distension of the lumen.

## Pancreas

The visible sections of the pancreas are of normal size and echogenic appearance with a regular capsule. Normal echogenic appearance of the mesentery and fat surrounding the pancreas.

## Free Abdomen

Normal mesenteric lymph nodes.

No ascites evident.

Irregular, hypoechoic mass measuring 3.0 x 4.0 cm in size in the cranial midabdomen possibly associated with a loop of intestine or the stomach. Areas of mineralization are evident within the mass.

## ULTRASONOGRAPHIC FINDINGS

- Abdominal mass.

## INTERPRETATION OF THE FINDINGS & FURTHER RECOMMENDATIONS

The most likely etiology for the mass would be neoplasia with granuloma a less likely differential diagnosis.

Further assessment would be three view thoracic radiographs and FNA cytology of the mass.

Specific therapy would be dependent on an etiological diagnosis.

Laparotomy should be considered as it could be both diagnostic and therapeutic.





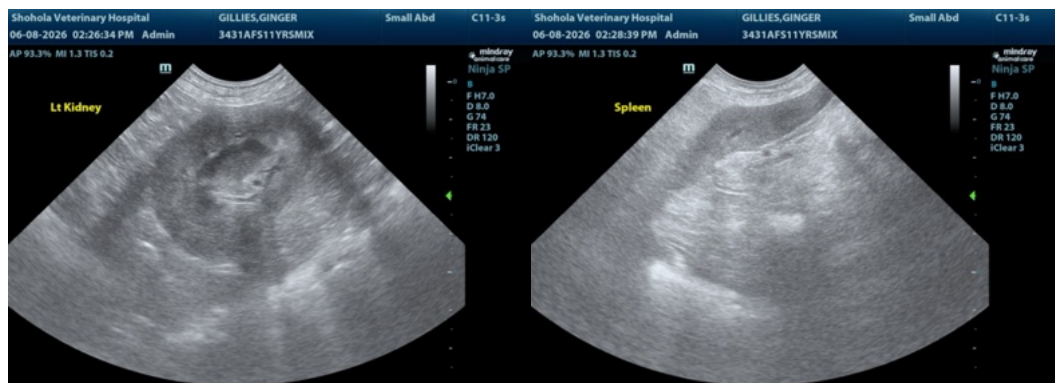

## PATIENT

Ginger Gillies

## SPECIES

Canine

## BREED

Golden Mix

## SEX

Spayed female

## AGE

11 years

## WEIGHT

33.4 lbs

## INTERPRETED BY

Remo Lobetti, BVSc,  
MMedVet (Med),  
PhD, Dipl. ECVIM

## IMAGING PERFORMED BY

Allison Gomer

## HOSPITAL NAME

Shohola VH

## REFERRING VET

Dr. Demeo

## INVOICE

78450

## DATE

6/8/26





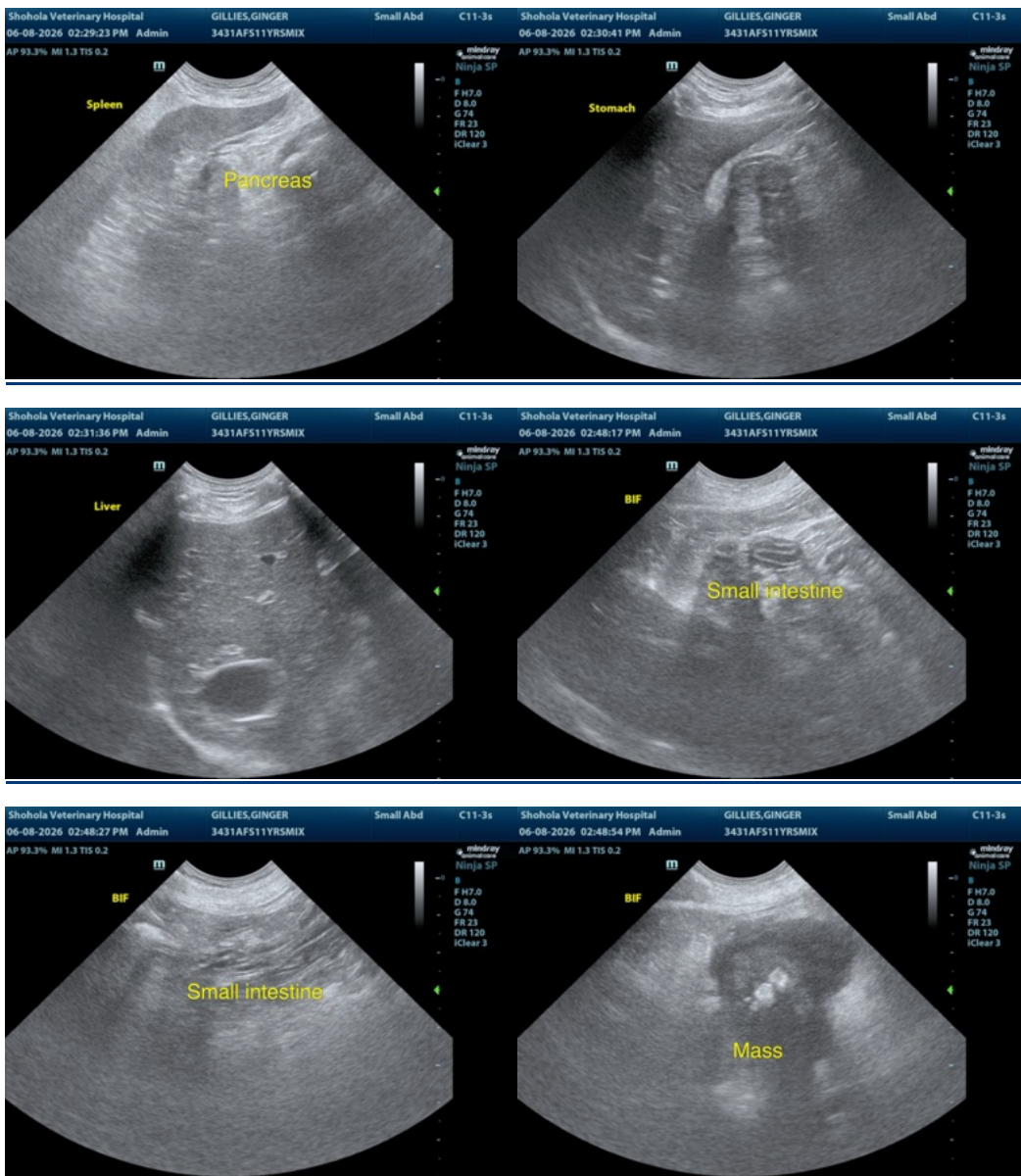

## PATIENT

Ginger Gillies

## SPECIES

Canine

## BREED

Golden Mix

## SEX

Spayed female

## AGE

11 years

## WEIGHT

33.4 lbs

## INTERPRETED BY

Remo Lobetti, BVSc,  
MMedVet (Med),  
PhD, Dipl. ECVIM

## IMAGING PERFORMED BY

Allison Gomer

## HOSPITAL NAME

Shohola VH

## REFERRING VET

Dr. Demeo

## INVOICE

78450

## DATE

6/8/26



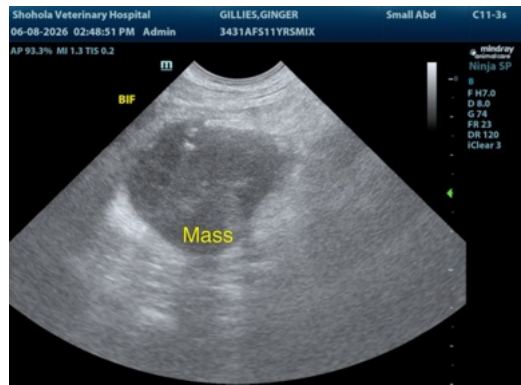

The information and recommendations provided are based on the images presented by the referring veterinarian/sonographer. No evaluation can be communicated regarding pathology that was not visible in the image/video clips provided.

Thank you for this referral. If the clinical or image interpretation does not parallel your findings or if I can be of any further assistance please contact me.

Remo Lobetti, BVSc, MMedVet (Med), PhD, Dipl. ECVIM (Internal Medicine)

[info@sonopath.com](mailto:info@sonopath.com)