



## PATIENT

Indy Enders

## SPECIES

Feline

## BREED

DSH

## SEX

MN

## AGE

18 years

## WEIGHT

7 lbs

## INTERPRETED BY

Remo Lobetti, BVSc,  
MMedVet (Med),  
PhD, Dipl. ECVIM

## IMAGING PERFORMED BY

Anshu Gupta

## HOSPITAL NAME

Liverpool Village  
Animal Hospital

## REFERRING VET

Dr. Jolene Lathrop

## INVOICE

12186

## DATE

6/19/2026

## ULTRASONOGRAPHIC EXAMINATION OF THE ABDOMEN

Losing weight- Was found with 4 other cats in a house where the owner passed away; was a hoarding situation. Does have moderate D+ (with blood) and V+ started today. He does pee often and sometimes looks bloody as well.

Abnormal PE/Chem/CBC/UA Results: Chronic anemia (HCT 29%) Mildly elevated SDMA 17 Hypoalbuminemia (2.0) AST 87 FeLV/FIV neg Toxocara cati positive fecal sample (rare)

### Urinary System

Full urinary bladder with a normal thickness and smooth appearance of the wall. Normal anechoic urine with no sediment or uroliths evident.

Normal appearance of the trigone area, proximal urethra, and iliac blood vessels.

Normal appearance and size of the iliac lymph nodes. Ureters not visualized, which can be considered a normal finding.

Normal renal size, architecture, echogenic appearance, cortico-medullary differentiation, which maintains a 1:3 cortex to medulla ratio, pelvis, and capsule. No infarcts, mineralization or renoliths evident. Both kidneys measure 3.5 cm.

### Adrenal Glands

The adrenal glands are not visualized.

### Spleen

Normal size and echogenic appearance. Smooth homogenous parenchyma and regular curvilinear capsule. Normal volume of the splenic vasculature without any overt congestion or thrombosis evident. No inflammatory, neoplastic, infarction, or infiltrative changes evident. Spleen measures 0.6 cm in width.

### Liver

Normal size, echogenic appearance, portal markings, and regular curvilinear capsule. No nodules evident. Mottled echogenic cystic mass in the right lobe measuring approximately 1.9 cm x 2.1 cm. No additional masses evident. Normal appearance of the hepatic and portal vasculature.

### Gallbladder

Full containing normal anechoic bile. Normal thickness and echogenic appearance of the wall. Normal size and appearance of the cystic and common bile duct.

### Gastrointestinal

Normal appearance of the stomach, duodenum, small intestine, ileo-cecal junction, and colon with no loss of layering, 1:3 muscularis to mucosa ratio, normal wall thickness and peristaltic activity, and no distension of the lumen.

### Pancreas



## PATIENT

Indy Enders

## SPECIES

Feline

## BREED

DSH

## SEX

MN

## AGE

18 years

## WEIGHT

7 lbs

Normal size and echogenic appearance. Regular capsule. Normal echogenic appearance of the mesentery and fat surrounding the pancreas.

## Free Abdomen

Normal mesenteric lymph nodes.

No ascites evident.

## ULTRASONOGRAPHIC FINDINGS

- Suspect hepatic mass.

## INTERPRETATION OF THE FINDINGS & FURTHER RECOMMENDATIONS

The most likely etiology for the cystic hepatic mass would be an incidental benign cystadenoma. On this ultrasound there is no obvious etiology for the presenting clinical signs. With the positive toxocara on the fecal analysis, initial management would be a deworming course of fenbendazole and if there is not a satisfactory improvement, then further assessment that could be considered would be cobalamin and folate assay, an endoscopy of the upper GI tract with biopsies. With specific therapy dependent on an etiological diagnosis.

Further symptomatic management that could be considered would be feeding small frequent meals of a novel protein/hypoallergenic diet, cobalamin supplementation, and possibly a course of prednisolone.

## INTERPRETED BY

Remo Lobetti, BVSc,  
MMedVet (Med),  
PhD, Dipl. ECVIM

## IMAGING PERFORMED BY

Anshu Gupta

## HOSPITAL NAME

Liverpool Village  
Animal Hospital

## REFERRING VET

Dr. Jolene Lathrop

## INVOICE

12186

## DATE

6/19/2026





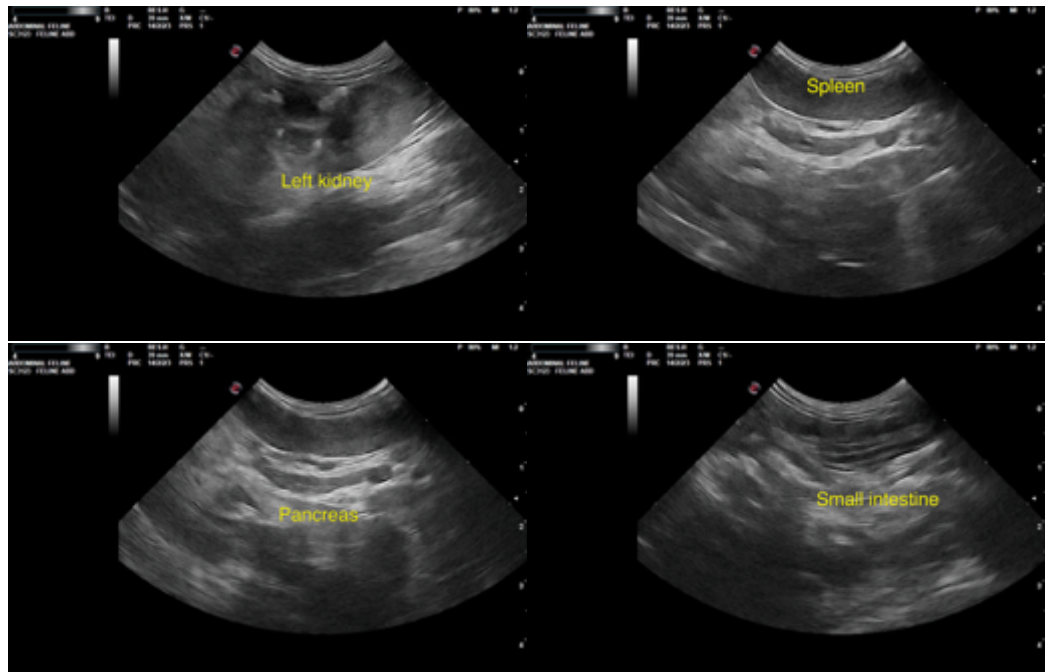

## PATIENT

Indy Enders

## SPECIES

Feline

## BREED

DSH

## SEX

MN

## AGE

18 years

## WEIGHT

7 lbs

## INTERPRETED BY

Remo Lobetti, BVSc,  
MMedVet (Med),  
PhD, Dipl. ECVIM

## IMAGING PERFORMED BY

Anshu Gupta

## HOSPITAL NAME

Liverpool Village  
Animal Hospital

## REFERRING VET

Dr. Jolene Lathrop

## INVOICE

12186

## DATE

6/19/2026



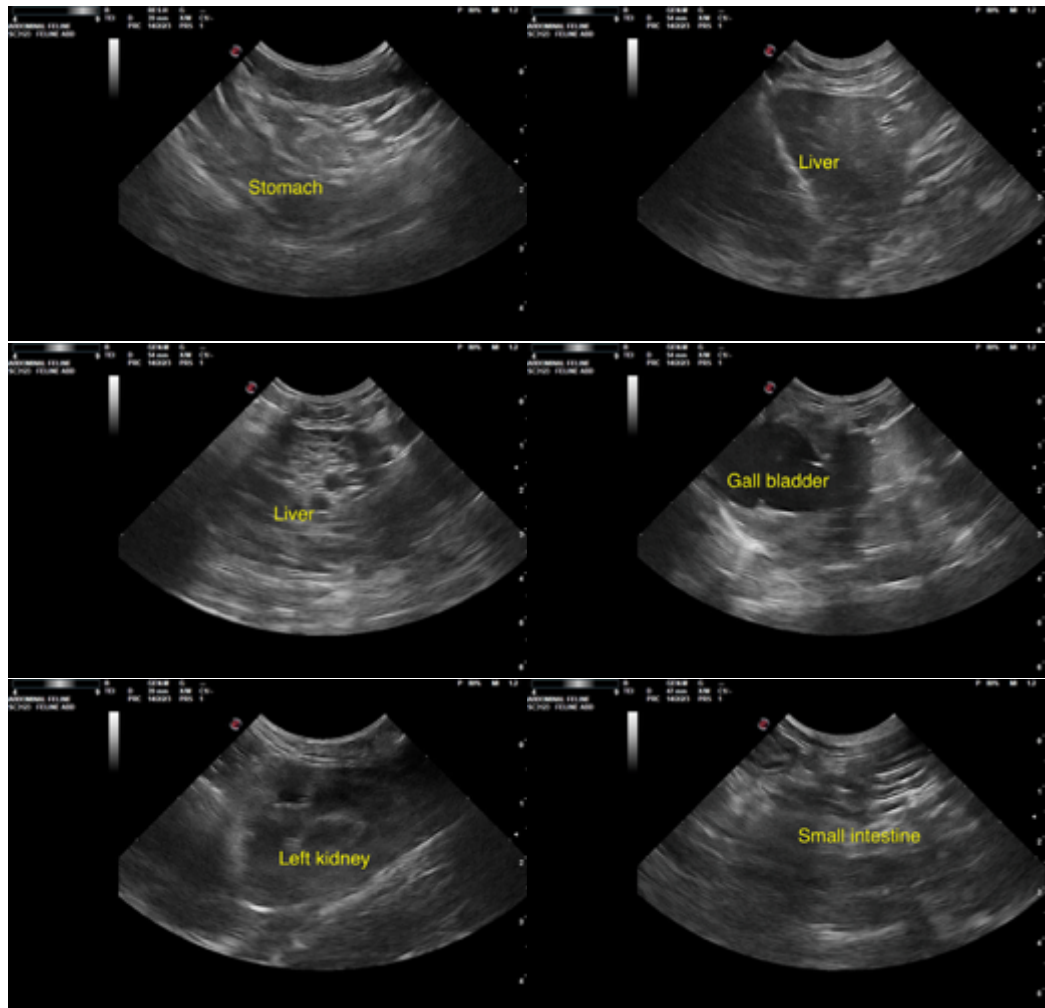

The information and recommendations provided are based on the images presented by the referring veterinarian. No evaluation can be communicated regarding pathology that was not visible in the image/video clips provided.

Thank you for this referral. If the clinical or image interpretation does not parallel your findings or if I can be of any further assistance, please contact me.

Remo Lobetti, BVSc, MMedVet (Med), PhD, Dipl. ECVIM (Internal Medicine)

[info@sonopath.com](mailto:info@sonopath.com)