



## PATIENT

Yeti Favreau

## SPECIES

Canine

## BREED

Yellow Lab Mix

## SEX

FS

## AGE

10

## WEIGHT

46 lbs

## INTERPRETED BY

Remo Lobetti, BVSc,  
MMedVet (Med),  
PhD, Dipl. ECVIM

## IMAGING PERFORMED BY

Dr. Anne Culp

## HOSPITAL NAME

Dorset Street AH

## REFERRING VET

Dr. Anne Culp

## INVOICE

11919

## DATE

5/8/2026

## PRESENTING CLINICAL SIGNS

Monday-Wednesday- decreased appetite, vomiting. Has not eaten since Wednesday drinking some water, but not much. Lethargic. hx pancreatitis

Abnormal PE/Chem/CBC/UA Results: CBC- WNL Chem- ALT not readable, ALKP >2000, GGT 13, tBili 18.2 cPL- 356 lept- negative PT/PTT- issue with machine and unable to run.

## ULTRASONOGRAPHIC EXAMINATION OF THE ABDOMEN

### Urinary System

Small urinary bladder with a normal thickness and smooth appearance of the wall. Normal anechoic urine with no sediment or uroliths evident.

Normal appearance of the trigone area, proximal urethra, and iliac blood vessels.

Normal appearance and size of the iliac lymph nodes. Ureters not visualized, which can be considered a normal finding.

Normal renal size, architecture, echogenic appearance, cortico-medullary differentiation, which maintains a 1:3 cortex to medulla ratio, pelvis, and capsule. No infarcts, mineralization or renoliths evident. Left kidney measures 6.5 cm, and the right kidney measures 7.0 cm.

### Adrenal Glands

The left adrenal gland is normal shape, echogenic appearance, size, position, and appearance of the visible peri-adrenal vasculature. Left adrenal measures 0.47 cm and 0.44 cm in width.

The right adrenal gland is not clearly visualized but appears to be of normal shape, echogenic appearance, and size.

### Spleen

Normal size and echogenic appearance. Smooth homogenous parenchyma and regular curvilinear capsule. Normal volume of the splenic vasculature without any overt congestion or thrombosis evident. No inflammatory, neoplastic, infarction, or infiltrative changes evident. Spleen measures 2.1 cm in width.

### Liver

Normal size and echogenic appearance, with increased portal markings, and regular curvilinear capsule. No nodules or masses evident. Normal appearance of the hepatic and portal vasculature.

### Gallbladder

Full containing normal anechoic bile. Thickened and hyperechogenic appearance of the wall, measuring 0.4 cm. Normal size and appearance of the cystic and common bile duct.

### Gastrointestinal

Normal appearance of the stomach, duodenum, small intestine, ileo-cecal junction, and colon with no loss of layering, 1:3 muscularis to mucosa ratio, normal wall thickness and peristaltic activity, and no distension of the lumen.



## PATIENT

Yeti Favreau

## SPECIES

Canine

## BREED

Yellow Lab Mix

## SEX

FS

## AGE

10

## WEIGHT

46 lbs

## INTERPRETED BY

Remo Lobetti, BVSc,  
MMedVet (Med),  
PhD, Dipl. ECVIM

## IMAGING PERFORMED BY

Dr. Anne Culp

## HOSPITAL NAME

Dorset Street AH

## REFERRING VET

Dr. Anne Culp

## INVOICE

11919

## DATE

5/8/2026

## Pancreas

Normal size and echogenic appearance. Regular capsule. Normal echogenic appearance of the mesentery and fat surrounding the pancreas.

## Free Abdomen

Normal mesenteric lymph nodes.

Scant amount of ascites present.

## ULTRASONOGRAPHIC FINDINGS

- Hepatopathy.
- Possible cholecystitis.
- Ascites.

## INTERPRETATION OF THE FINDINGS & FURTHER RECOMMENDATIONS

With the presenting clinical signs, and the severely elevated liver enzyme activity and bilirubin the likely diagnosis would be acute hepatitis such as toxins, viral, bacterial, and cholangiohepatitis.

Further assessment that could be considered would be FNA cytology of the liver, and cholecentesis for cytology and culture.

Specific therapy would be dependent on an etiological diagnosis.

Symptomatic management would be fluid therapy as needed, a course of antibiotics (penicillin, cephalosporins, quinolones) opioid analgesics, antiemetics and ursodiol with regular monitoring of liver enzyme activity and bilirubin.





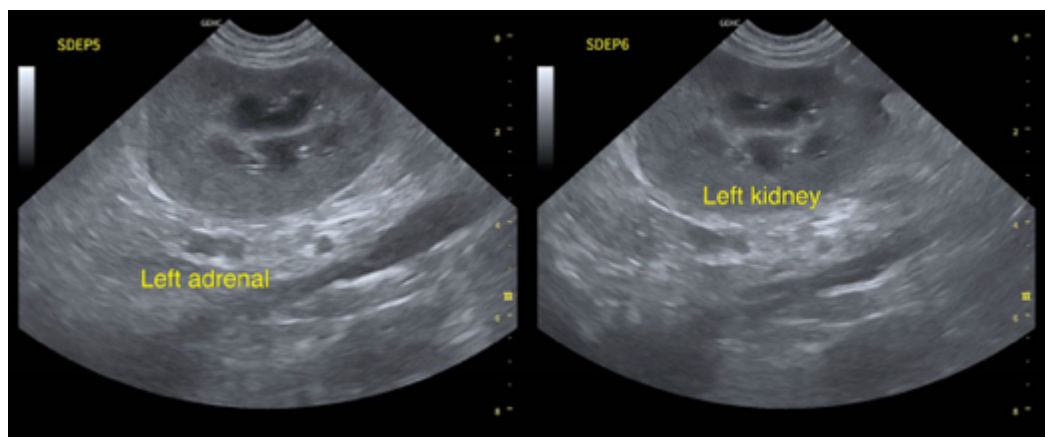

## PATIENT

Yeti Favreau

## SPECIES

Canine

## BREED

Yellow Lab Mix

## SEX

FS

## AGE

10

## WEIGHT

46 lbs

## INTERPRETED BY

Remo Lobetti, BVSc,  
MMedVet (Med),  
PhD, Dipl. ECVIM

## IMAGING PERFORMED BY

Dr. Anne Culp

## HOSPITAL NAME

Dorset Street AH

## REFERRING VET

Dr. Anne Culp

## INVOICE

11919

## DATE

5/8/2026



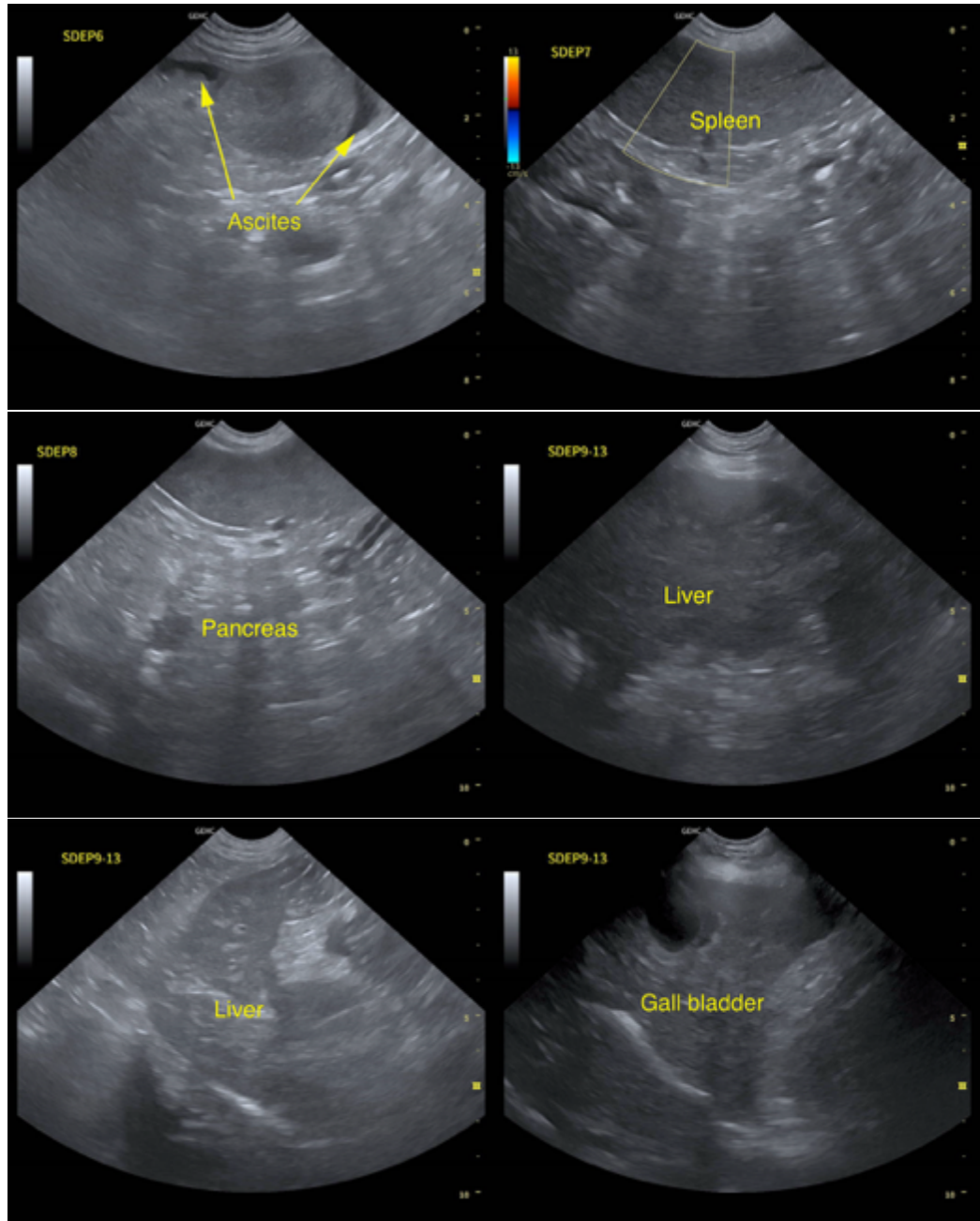

The information and recommendations provided are based on the images presented by the referring veterinarian. No evaluation can be communicated regarding pathology that was not visible in the image/video clips provided.

Thank you for this referral. If the clinical or image interpretation does not parallel your findings or if I can be of any further assistance, please contact me.

Remo Lobetti, BVSc, MMedVet (Med), PhD, Dipl. ECVIM (Internal Medicine) [info@sonopath.com](mailto:info@sonopath.com)