



PATIENT

Zoey Vazquez

SPECIES

Canine

BREED

American Bulldog

SEX

Spayed female

AGE

12 years

WEIGHT

78 lbs

INTERPRETED BY

Remo Lobetti, BVSc,
MMedVet (Med),
PhD, Dipl. ECVIM

IMAGING PERFORMED BY

James Hornbuckle,
DVM

HOSPITAL NAME

Golden Isles AH

REFERRING VET

Dr. Hornbuckle

INVOICE

75491

DATE

5/13/26

PRESENTING CLINICAL SIGNS

History: Px went to ER yesterday for vomiting, inappetence, and weak back end.

ULTRASONOGRAPHIC EXAMINATION OF THE ABDOMEN

Urinary System

The urinary bladder is small with a normal thickness and smooth appearance of the wall. Normal anechoic urine with no sediment or uroliths evident.

Normal appearance of the trigone area, proximal urethra, and iliac blood vessels.

Normal appearance and size of the iliac lymph nodes. Ureters not visualized, which can be considered a normal finding.

Normal renal size (left measured 7.1 cm, right measured 7.5 cm), architecture, echogenic appearance, cortico-medullary differentiation, which maintains a 1:3 cortex to medulla ratio, pelvis, and capsule. No infarcts, mineralization or renoliths evident.

Adrenal Glands

The left adrenal gland is normal in shape, echogenic appearance, size, position, and appearance of the visible peri-adrenal vasculature. Left adrenal gland measured 0.38 cm and 0.41 cm in width. The right adrenal gland was not clearly visualized, but appears to be of normal shape, echogenic appearance and size.

Spleen

Normal size and echogenic appearance. Smooth homogenous parenchyma and regular curvilinear capsule. Normal volume of the splenic vasculature without any overt congestion or thrombosis evident. No inflammatory, neoplastic, infarction, or infiltrative changes evident. The spleen measured 2.9 cm in width.

Liver

Normal size, echogenic appearance, portal markings, and regular curvilinear capsule. No nodules or masses evident. Normal appearance of the hepatic and portal vasculature.

Gallbladder

The gallbladder is full containing normal anechoic bile. Normal thickness and echogenic appearance of the wall. Normal size and appearance of the cystic and common bile duct.



PATIENT

Zoey Vazquez

SPECIES

Canine

BREED

American Bulldog

SEX

Spayed female

AGE

12 years

WEIGHT

78 lbs

INTERPRETED BY

Remo Lobetti, BVSc,
MMedVet (Med),
PhD, Dipl. ECVIM

IMAGING PERFORMED BY

James Hornbuckle,
DVM

HOSPITAL NAME

Golden Isles AH

REFERRING VET

Dr. Hornbuckle

INVOICE

75491

DATE

5/13/26

Gastrointestinal

Normal appearance of the stomach, duodenum, small intestine, ileo-cecal junction, and colon with no loss of layering, 1:3 muscularis to mucosa ratio, normal wall thickness and peristaltic activity, and no distension of the lumen.

Pancreas

The visible sections of the pancreas are of normal size and echogenic appearance with a regular capsule. Normal echogenic appearance of the mesentery and fat surrounding the pancreas.

Free Abdomen

Normal mesenteric lymph nodes.

Irregular, mottled echogenic mass is noted caudal to the right kidney without any obvious organ association. The mass measures 2.6 x 3.2 cm in size. There is a small amount of fluid accumulation around the mass.

ULTRASONOGRAPHIC FINDINGS

- Abdominal mass.

INTERPRETATION OF THE FINDINGS & FURTHER RECOMMENDATIONS

With the position of the abdominal mass, a possible etiology would be ovarian stump granuloma or emerging neoplasia from the ovarian stump.

Other etiologies would be mesenteric granuloma, organized hematoma, organized abscess or neoplasia.

On this ultrasound there is no obvious etiology for the presenting clinical signs. With the presenting clinical signs the most likely diagnosis would be non-specific gastritis such as dietary indiscretion, toxins and viral.

Further assessment of the abdominal mass would be FNA cytology with further specific therapy dependent on an etiological diagnosis.



PATIENT

Zoey Vazquez

SPECIES

Canine

BREED

American Bulldog

SEX

Spayed female

AGE

12 years

WEIGHT

78 lbs

INTERPRETED BY

Remo Lobetti, BVSc,
MMedVet (Med),
PhD, Dipl. ECVIM

IMAGING PERFORMED BY

James Hornbuckle,
DVM

HOSPITAL NAME

Golden Isles AH

REFERRING VET

Dr. Hornbuckle

INVOICE

75491

DATE

5/13/26





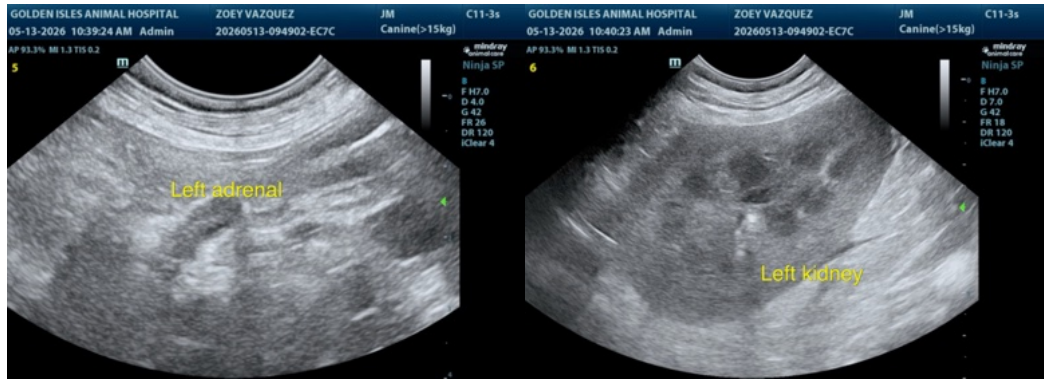

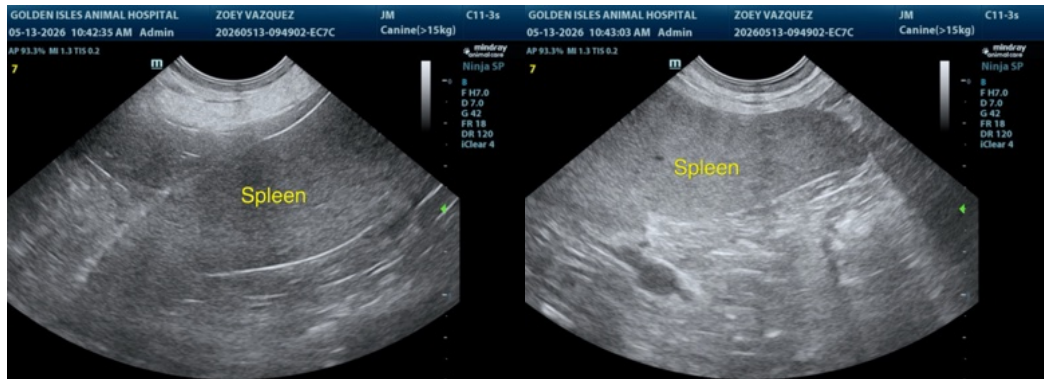

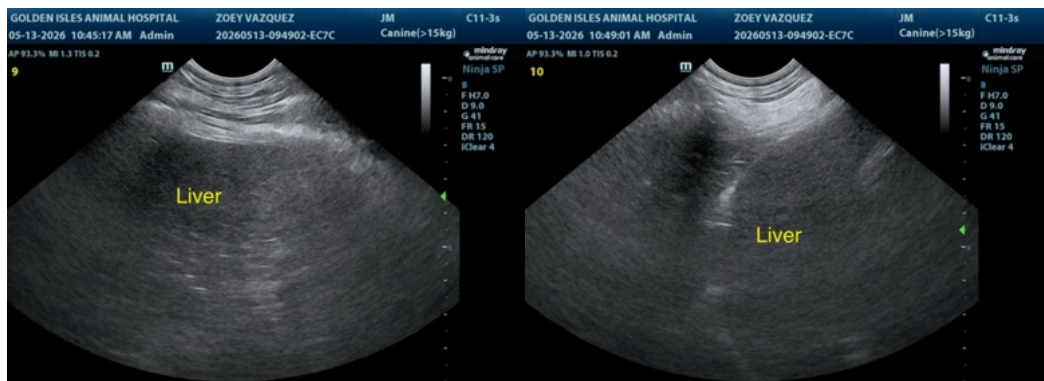

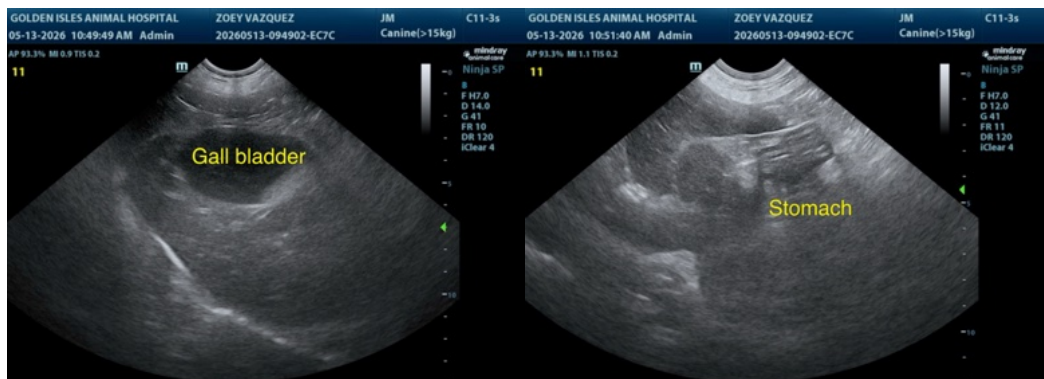

PATIENT

Zoey Vazquez

SPECIES

Canine

BREED

American Bulldog

SEX

Spayed female

AGE

12 years

WEIGHT

78 lbs

INTERPRETED BY

Remo Lobetti, BVSc,
MMedVet (Med),
PhD, Dipl. ECVIM

IMAGING PERFORMED BY

James Hornbuckle,
DVM

HOSPITAL NAME

Golden Isles AH

REFERRING VET

Dr. Hornbuckle

INVOICE

75491

DATE

5/13/26



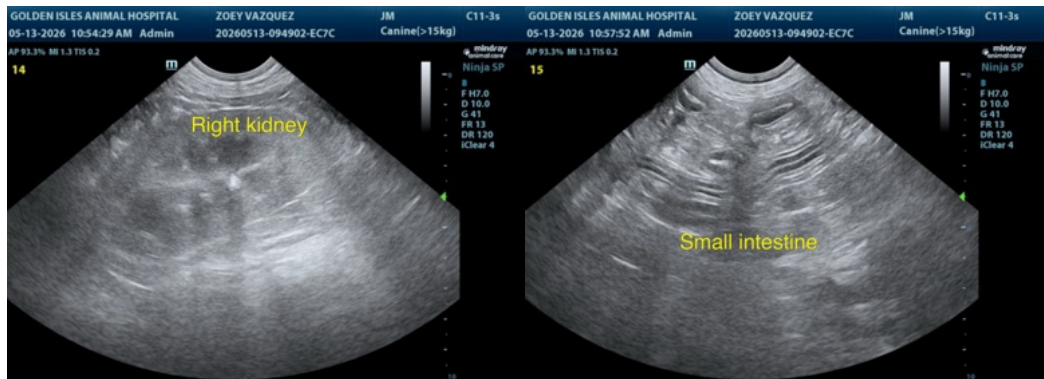

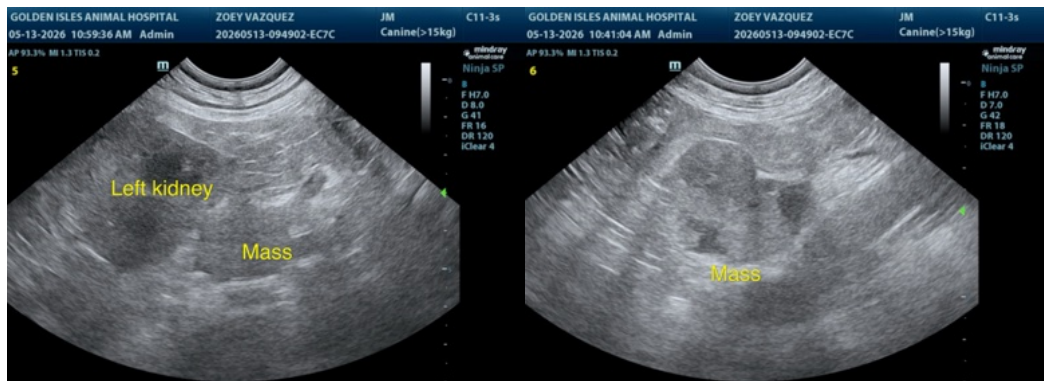

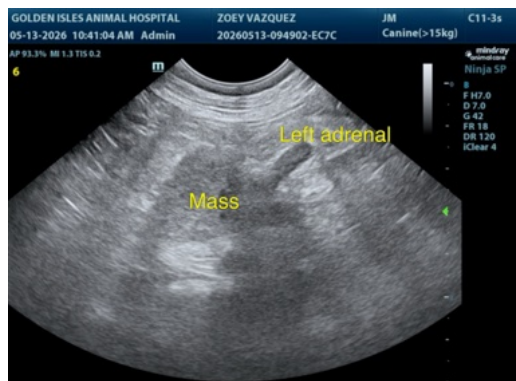

The information and recommendations provided are based on the images presented by the referring veterinarian/sonographer. No evaluation can be communicated regarding pathology that was not visible in the image/video clips provided.

Thank you for this referral. If the clinical or image interpretation does not parallel your findings or if I can be of any further assistance please contact me.

Remo Lobetti, BVSc, MMedVet (Med), PhD, Dipl. ECVIM (Internal Medicine)

info@sonopath.com