



PATIENT

Saylor Doherty

SPECIES

Canine

BREED

Labrador Retriever

SEX

FS

AGE

8 years 9 months

WEIGHT

60 lbs

INTERPRETED BY

Remo Lobetti, BVSc,
MMedVet (Med),
PhD, Dipl. ECVIM

IMAGING PERFORMED BY

Vincent Ravancho,
CVT

HOSPITAL NAME

Ho Ho Kus AH

REFERRING VET

Dr. Gannon

INVOICE

11690

DATE

4/10/2026

PRESENTING CLINICAL SIGNS

Low Albumin - Losing weight. Hyphema OD. Clinical findings - wt loss / limping RF. Concern for PLE vs Lymphoma. Current medications - Rimadyl, Doxy

Abnormal PE/Chem/CBC/UA Results: TP 9.2, Alb 2.0, Glob 7.2, A/G ratio 0.3. WBC 17.8, _Absolute Neutrophils 12994, Absolute Monocytes 890.

ULTRASONOGRAPHIC EXAMINATION OF THE ABDOMEN

Urinary System

Full urinary bladder with a normal thickness and smooth appearance of the wall. Normal anechoic urine with no sediment or uroliths evident.

Normal appearance of the trigone area, proximal urethra, and iliac blood vessels.

Normal appearance and size of the iliac lymph nodes. Ureters not visualized, which can be considered a normal finding.

Normal renal size, architecture, echogenic appearance, cortico-medullary differentiation, which maintains a 1:3 cortex to medulla ratio, pelvis, and capsule. No infarcts, mineralization or renoliths evident. Left kidney measures 6.8 cm, and the right kidney measures 6.2 cm.

Adrenal Glands

Normal shape, echogenic appearance, size, position, and appearance of the visible peri-adrenal vasculature. Left adrenal measures 1.78 cm in length x 0.61 cm and 0.68 cm in width. Right adrenal measures 2.16 cm in length x 0.49 cm and 0.74 cm in width.

Spleen

Normal size and echogenic appearance. Smooth homogenous parenchyma and regular curvilinear capsule. Normal volume of the splenic vasculature without any overt congestion or thrombosis evident. No inflammatory, neoplastic, infarction, or infiltrative changes evident. The spleen measures 2.1 cm in width.

Liver

Normal size, echogenic appearance, portal markings, and regular curvilinear capsule. No nodules or masses evident. Normal appearance of the hepatic and portal vasculature.

Gallbladder

Full containing normal anechoic bile. Normal thickness and echogenic appearance of the wall. Normal size and appearance of the cystic and common bile duct.

Gastrointestinal

Normal appearance of the stomach, duodenum, small intestine, ileo-cecal junction, and colon with no loss of layering, 1:3 muscularis to mucosa ratio, normal wall thickness and peristaltic activity, and no distension of the lumen.

Pancreas



PATIENT

Saylor Doherty

SPECIES

Canine

BREED

Labrador Retriever

SEX

FS

AGE

8 years 9 months

WEIGHT

60 lbs

INTERPRETED BY

Remo Lobetti, BVSc,
MMedVet (Med),
PhD, Dipl. ECVIM

IMAGING PERFORMED BY

Vincent Ravancho,
CVT

HOSPITAL NAME

Ho Ho Kus AH

REFERRING VET

Dr. Gannon

INVOICE

11690

DATE

4/10/2026

Normal size and echogenic appearance. Regular capsule. Normal echogenic appearance of the mesentery and fat surrounding the pancreas.

Free Abdomen

Normal mesenteric lymph nodes.

No ascites evident.

ULTRASONOGRAPHIC FINDINGS

- Normal ultrasound examination of the abdomen.

INTERPRETATION OF THE FINDINGS & FURTHER RECOMMENDATIONS

On this ultrasound there's no obvious etiology for the presenting clinical signs, hypoalbuminemia and hyperglobulinemia. Etiologies to consider would be vector borne disease, protein losing enteropathy, protein losing nephropathy, and possibly multiple myeloma.

Further assessment would be fecal and urine analysis, UPC, screening for vector borne disease, serum protein electrophoresis, and serial radiographs of the left fore and thorax. Endoscopy of the upper GI tract could also be considered.

Specific therapy would be dependent on an etiological diagnosis.





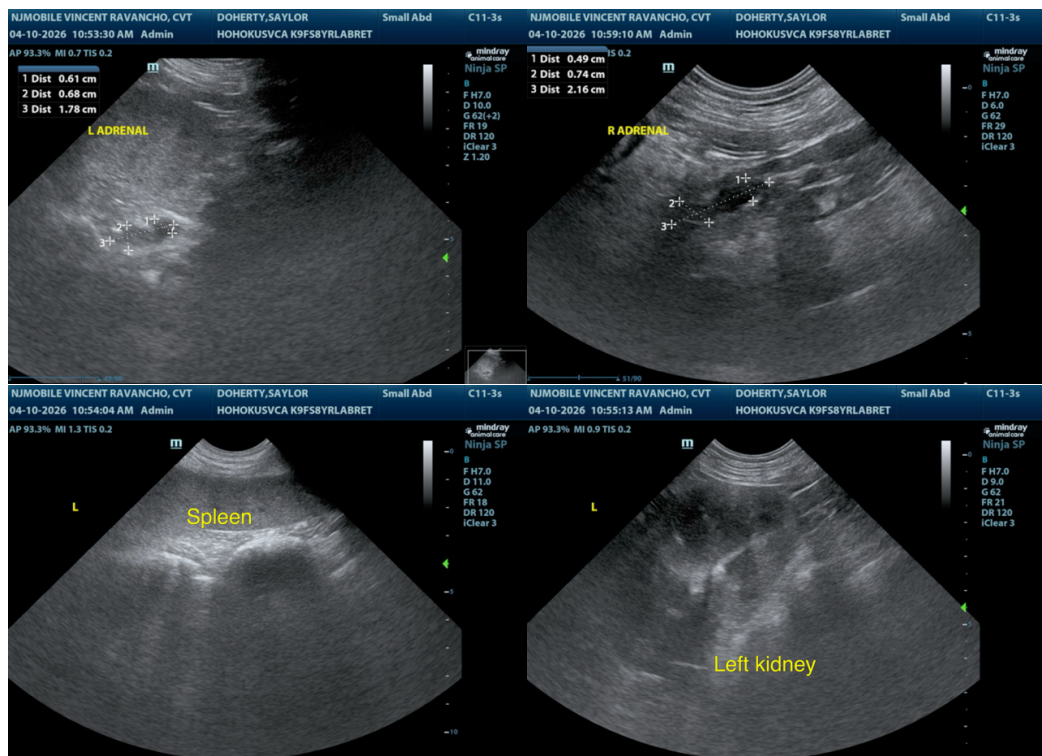

PATIENT

Saylor Doherty

SPECIES

Canine

BREED

Labrador Retriever

SEX

FS

AGE

8 years 9 months

WEIGHT

60 lbs

INTERPRETED BY

Remo Lobetti, BVSc,
 MMedVet (Med),
 PhD, Dipl. ECVIM

IMAGING PERFORMED BY

Vincent Ravancho,
 CVT

HOSPITAL NAME

Ho Ho Kus AH

REFERRING VET

Dr. Gannon

INVOICE

11690

DATE

4/10/2026



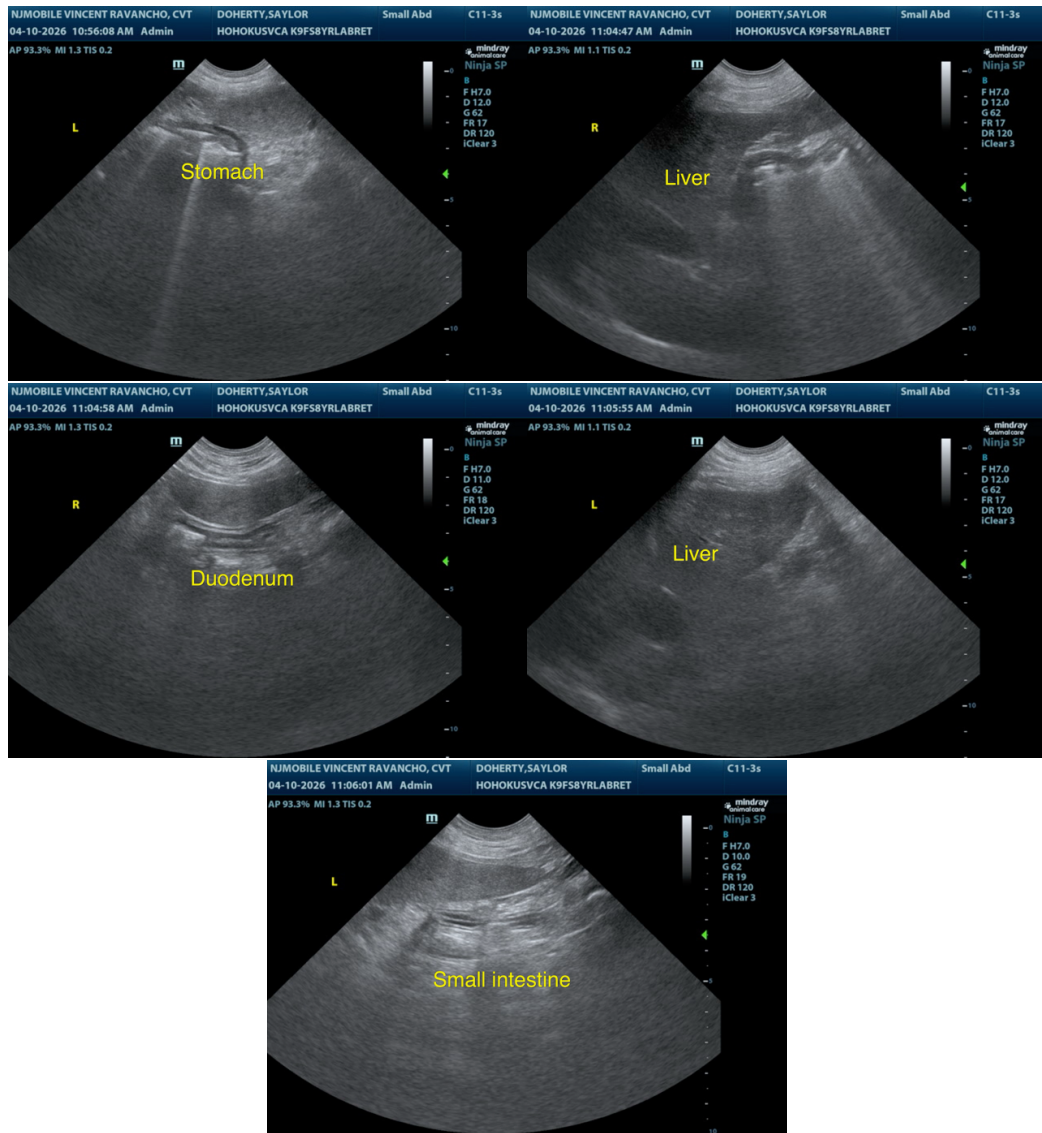

The information and recommendations provided are based on the images presented by the referring veterinarian. No evaluation can be communicated regarding pathology that was not visible in the image/video clips provided.

Thank you for this referral. If the clinical or image interpretation does not parallel your findings or if I can be of any further assistance, please contact me.

Remo Lobetti, BVSc, MMedVet (Med), PhD, Dipl. ECVIM (Internal Medicine)

info@sonopath.com