



## PATIENT

Winston Yoon

## SPECIES

Canine

## BREED

Poodle Mix

## SEX

Neutered male

## AGE

13 years

## WEIGHT

15.6 lbs

## INTERPRETED BY

Remo Lobetti, BVSc,  
MMedVet (Med),  
PhD, Dipl. ECVIM

## IMAGING PERFORMED BY

Dr. Saum Hadi

## HOSPITAL NAME

Nimbus PH

## REFERRING VET

Dr. Hadi

## INVOICE

72275

## DATE

3/5/26

## PRESENTING CLINICAL SIGNS

- P presents for evaluation of weight loss. Historic stage 2 CKD, values have slightly worsened recently.
- SDMA 21 ug/dL Creatinin 16 mg/dL BUN 27 mg/dL (high normal) USG 1.025

## ULTRASONOGRAPHIC EXAMINATION OF THE ABDOMEN

### Urinary System

The urinary bladder is small with a normal thickness and smooth appearance of the wall. Normal anechoic urine evident. A small urolith is present measuring 0.8 cm in size.

Normal appearance of the trigone area, proximal urethra, and iliac blood vessels.

Normal appearance and size of the iliac lymph nodes. Ureters not visualized, which can be considered a normal finding.

Normal renal size (left measured 3.5 cm, right measured 3.8 cm), with increased echogenic appearance, decreased cortico-medullary differentiation, and normal pelvis and capsule. No infarcts, mineralization or renoliths evident.

The prostate is small and hypoechogenic measuring 0.8 cm in width.

### Adrenal Glands

Normal shape, echogenic appearance, size, position, and appearance of the visible peri-adrenal vasculature. Left adrenal gland measured 0.49 cm and 0.58 cm in width. The right adrenal gland measured 0.45 cm in width.

### Spleen

Normal size and echogenic appearance. Smooth homogenous parenchyma and regular curvilinear capsule. Normal volume of the splenic vasculature without any overt congestion or thrombosis evident. No inflammatory, neoplastic, infarction, or infiltrative changes evident. The spleen measured 1.5 cm in width.

### Liver

Normal size, echogenic appearance, portal markings, and regular curvilinear capsule. No nodules or masses evident. Normal appearance of the hepatic and portal vasculature.



## PATIENT

Winston Yoon

## SPECIES

Canine

## BREED

Poodle Mix

## SEX

Neutered male

## AGE

13 years

## WEIGHT

15.6 lbs

## INTERPRETED BY

Remo Lobetti, BVSc,  
MMedVet (Med),  
PhD, Dipl. ECVIM

## IMAGING PERFORMED BY

Dr. Saum Hadi

## HOSPITAL NAME

Nimbus PH

## REFERRING VET

Dr. Hadi

## INVOICE

72275

## DATE

3/5/26

## ***Gallbladder***

The gallbladder is full containing a moderate amount of non-adhered hyperechogenic sediment. Normal thickness and echogenic appearance of the wall. Normal size and appearance of the cystic and common bile duct.

## ***Gastrointestinal***

Normal appearance of the stomach, duodenum, small intestine, ileo-cecal junction, and colon with no loss of layering, 1:3 muscularis to mucosa ratio, normal wall thickness and peristaltic activity, and no distension of the lumen. The stomach measured 0.45 cm, duodenum measured 0.46 cm, small intestine measured 0.37 cm.

## ***Pancreas***

The visible sections of the pancreas are of normal size and echogenic appearance with a regular capsule. Normal echogenic appearance of the mesentery and fat surrounding the pancreas.

## ***Free Abdomen***

Normal mesenteric lymph nodes.

No ascites evident.

## **ULTRASONOGRAPHIC FINDINGS**

- Urolith.
- Renal disease.
- Gallbladder sediment.

## **INTERPRETATION OF THE FINDINGS & FURTHER RECOMMENDATIONS**

At this point the urolith and gallbladder sediment can be considered an incidental finding.

The appearance of the kidneys would be consistent with chronic kidney disease as with the patient's history.

Further assessment if not already done would be blood pressure and UPC.

Specific therapy would be dependent on an etiological diagnosis.



## PATIENT

Winston Yoon

## SPECIES

Canine

## BREED

Poodle Mix

## SEX

Neutered male

## AGE

13 years

## WEIGHT

15.6 lbs

## INTERPRETED BY

Remo Lobetti, BVSc,  
MMedVet (Med),  
PhD, Dipl. ECVIM

## IMAGING PERFORMED BY

Dr. Saum Hadi

## HOSPITAL NAME

Nimbus PH

## REFERRING VET

Dr. Hadi

## INVOICE

72275

## DATE

3/5/26





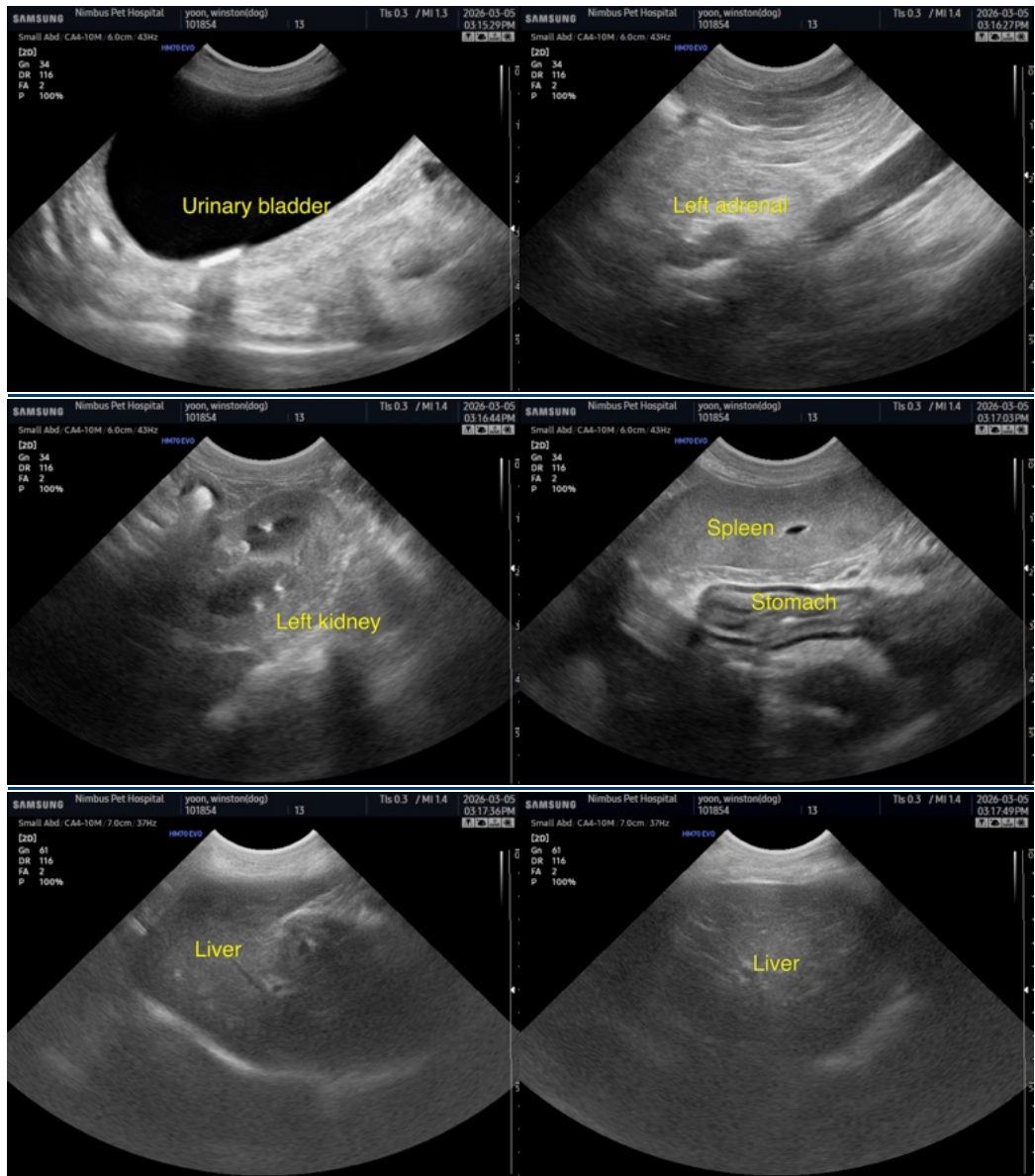

## PATIENT

Winston Yoon

## SPECIES

Canine

## BREED

Poodle Mix

## SEX

Neutered male

## AGE

13 years

## WEIGHT

15.6 lbs

## INTERPRETED BY

Remo Lobetti, BVSc,  
MMedVet (Med),  
PhD, Dipl. ECVIM

## IMAGING PERFORMED BY

Dr. Saum Hadi

## HOSPITAL NAME

Nimbus PH

## REFERRING VET

Dr. Hadi

## INVOICE

72275

## DATE

3/5/26



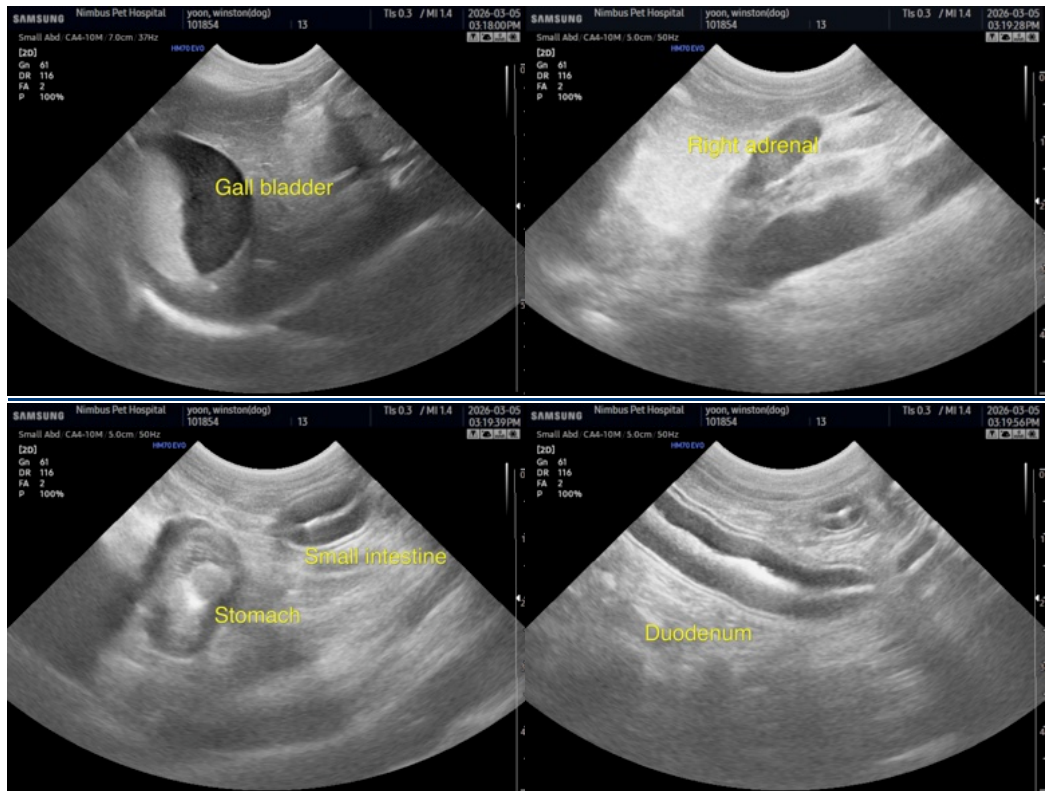

The information and recommendations provided are based on the images presented by the referring veterinarian/sonographer. No evaluation can be communicated regarding pathology that was not visible in the image/video clips provided.

Thank you for this referral. If the clinical or image interpretation does not parallel your findings or if I can be of any further assistance please contact me.

Remo Lobetti, BVSc, MMedVet (Med), PhD, Dipl. ECVIM (Internal Medicine)

[info@sonopath.com](mailto:info@sonopath.com)