

PATIENT

Rosie Ashrafi

SPECIES

Canine

BREED

American Bulldog

SEX

Spayed female

AGE

11 years

WEIGHT

58.2 lbs

INTERPRETED BY

Remo Lobetti, BVSc,
MMedVet (Med), PhD,
Dipl. ECVIM (Internal
Medicine)

IMAGING PERFORMED BY

Denise Bruno, LVT,
RDMS

HOSPITAL NAME

Kenilworth AH

REFERRING VET

Dr. Mansour

INVOICE

73935

DATE

3/31/26

PRESENTING CLINICAL SIGNS

- [^]Globulin 4.3 (1.6- 3.6), [^]ALT 181 (12-118). Evaluate for neoplasia. Labs attached

ULTRASONOGRAPHIC EXAMINATION OF THE ABDOMEN

Urinary System

The urinary bladder is full with a normal thickness and smooth appearance of the wall. Normal anechoic urine with no sediment or uroliths evident.

Normal appearance of the trigone area, proximal urethra, and iliac blood vessels.

Normal appearance and size of the iliac lymph nodes. Ureters not visualized, which can be considered a normal finding.

Normal renal size (left measured 5.9 cm, right measured 6.0 cm), architecture, echogenic appearance, cortico-medullary differentiation, which maintains a 1:3 cortex to medulla ratio, pelvis, and capsule. No infarcts, mineralization or renoliths evident. Normal color flow pattern is evident in both kidneys.

Adrenal Glands

Normal shape, echogenic appearance, size, position, and appearance of the visible peri-adrenal vasculature. The left adrenal gland measured 2.47 cm in length x 0.81 cm and 0.67 cm in width. The right adrenal gland measured 2.64 cm in length x 0.96 cm and 0.58 cm in width. Focal, hyperechogenic parenchymal nodule in the cranial pole of the left adrenal gland measuring 0.7 x 0.9 cm in size. Focal, hyperechogenic parenchymal nodule in the cranial pole of the right adrenal gland measuring 0.7 x 0.8 cm in size.

Spleen

Normal size and echogenic appearance. Smooth homogenous parenchyma and regular curvilinear capsule. Normal volume of the splenic vasculature without any overt congestion or thrombosis evident. No inflammatory, neoplastic, infarction, or infiltrative changes evident. The spleen measured 1.6 cm in width.

Liver

Normal size, echogenic appearance, portal markings, and regular curvilinear capsule. No nodules or masses evident. Normal appearance of the hepatic and portal vasculature.



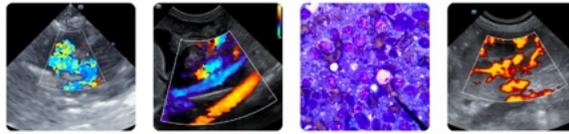

PATIENT

Rosie Ashrafi

SPECIES

Canine

BREED

American Bulldog

SEX

Spayed female

AGE

11 years

WEIGHT

58.2 lbs

INTERPRETED BY

Remo Lobetti, BVSc,
MMedVet (Med), PhD,
Dipl. ECVIM (Internal
Medicine)

**IMAGING
PERFORMED BY**

Denise Bruno, LVT,
RDMS

HOSPITAL NAME

Kenilworth AH

REFERRING VET

Dr. Mansour

INVOICE

73935

DATE

3/31/26

Gallbladder

The gallbladder is irregular, hyperechogenic vascularized mass within the lumen of the gallbladder that does not appear to be involving the surrounding hepatic parenchyma. Normal anechoic bile, normal thickness and echogenic appearance of the wall. Normal size and appearance of the cystic and common bile duct.

Gastrointestinal

Normal appearance of the stomach, duodenum, small intestine, ileo-cecal junction, and colon with no loss of layering, 1:3 muscularis to mucosa ratio, normal wall thickness and peristaltic activity, and no distension of the lumen. The small intestine measured up to 0.44 cm.

Pancreas

Normal size and echogenic appearance. Regular capsule. Normal echogenic appearance of the mesentery and fat surrounding the pancreas.

Free Abdomen

Normal mesenteric lymph nodes.

No ascites evident.

ULTRASONOGRAPHIC FINDINGS

- Gallbladder mass.
- Adrenal nodules.

INTERPRETATION OF THE FINDINGS & FURTHER RECOMMENDATIONS

The most likely etiology for the gallbladder mass would be neoplasia.

The adrenal nodules can be considered incidental, non-functional adenomas.

Further assessment would be three view thoracic radiographs, cholecystectomy would be recommended as it would be both diagnostic and therapeutic with further specific therapy dependent on an etiological diagnosis.



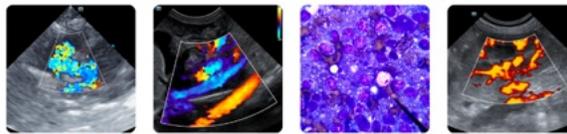

PATIENT

Rosie Ashrafi

SPECIES

Canine

BREED

American Bulldog

SEX

Spayed female

AGE

11 years

WEIGHT

58.2 lbs

INTERPRETED BY

Remo Lobetti, BVSc,
MMedVet (Med), PhD,
Dipl. ECVIM (Internal
Medicine)

IMAGING PERFORMED BY

Denise Bruno, LVT,
RDMS

HOSPITAL NAME

Kenilworth AH

REFERRING VET

Dr. Mansour

INVOICE

73935

DATE

3/31/26



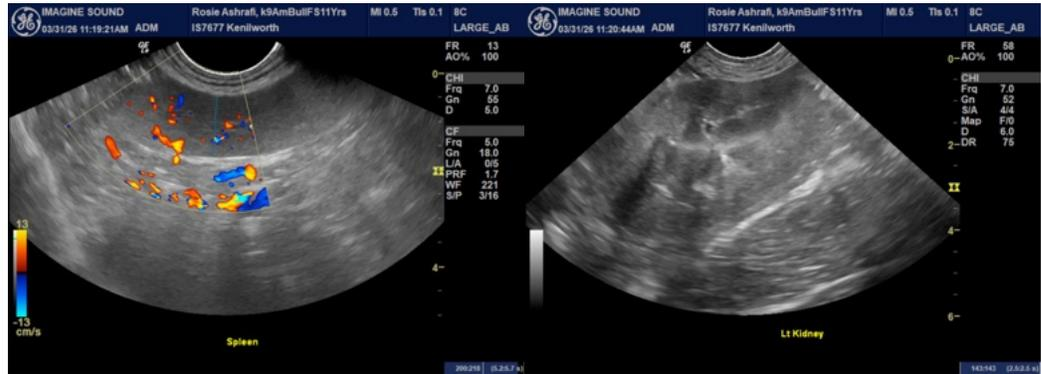

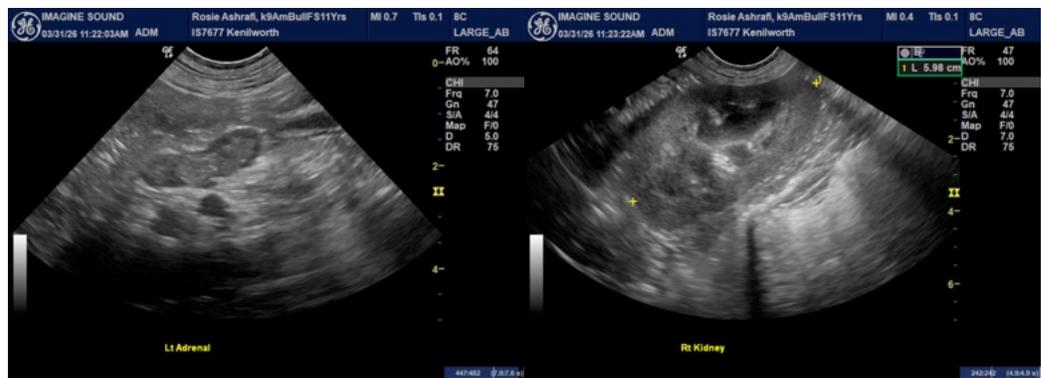

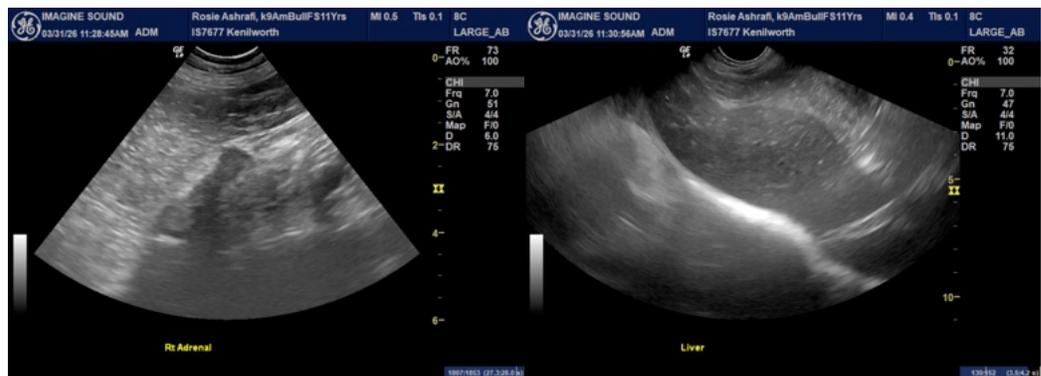

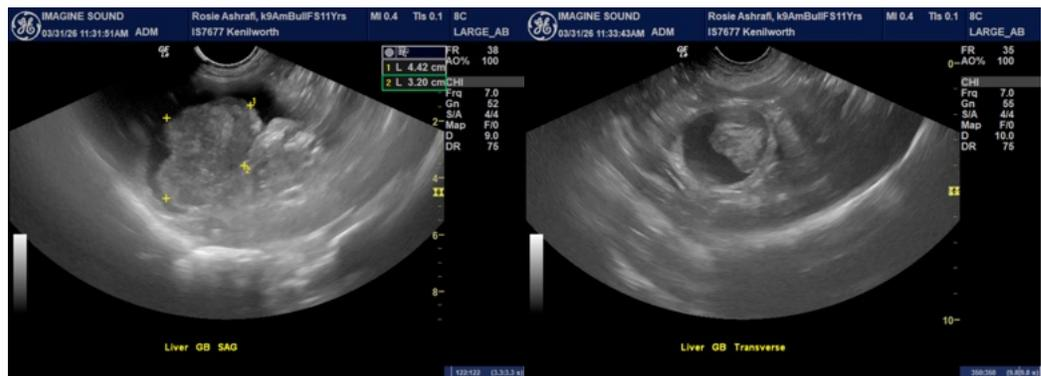

Imaging
performed by



dbimagesound@gmail.com
917-647-4318



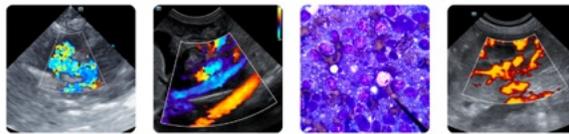

Clinical Sonography & Telectylogy
Educational Teleconsultation Services™

SonoPath

FOSTERING THE ART OF VETERINARY MEDICINE™

SonoPath.com info@sonopath.com 1.800.838.4268

PATIENT

Rosie Ashrafi

SPECIES

Canine

BREED

American Bulldog

SEX

Spayed female

AGE

11 years

WEIGHT

58.2 lbs

INTERPRETED BY

Remo Lobetti, BVSc,
MMedVet (Med), PhD,
Dipl. ECVIM (Internal
Medicine)

IMAGING PERFORMED BY

Denise Bruno, LVT,
RDMS

HOSPITAL NAME

Kenilworth AH

REFERRING VET

Dr. Mansour

INVOICE

73935

DATE

3/31/26



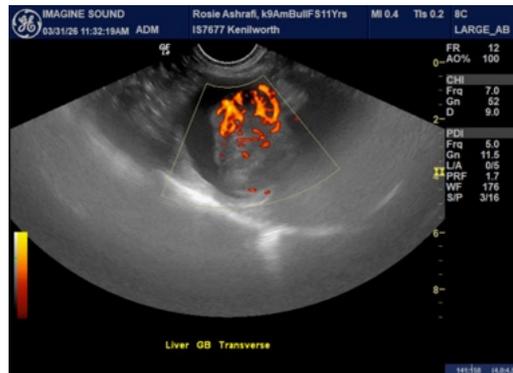

The information and recommendations provided are based on the images presented by the referring veterinarian/sonographer. No evaluation can be communicated regarding pathology that was not visible in the image/video clips provided.

Thank you for this referral. If the clinical or image interpretation does not parallel your findings or if I can be of any further assistance please contact me.

Remo Lobetti, BVSc, MMedVet (Med), PhD, Dipl. ECVIM (Internal Medicine)

info@sonopath.com