



PATIENT

Bodi Allison

SPECIES

Canine

BREED

Rottweiler

SEX

Intact male

AGE

3 years

WEIGHT

90 lbs

INTERPRETED BY

Remo Lobetti, BVSc,
MMedVet (Med),
PhD, Dipl. ECVIM

IMAGING PERFORMED BY

Dr. Tiffany Brady

HOSPITAL NAME

Shiloh VH

REFERRING VET

Dr. Andrews

INVOICE

72135

DATE

3/3/26

PRESENTING CLINICAL SIGNS

- Chronic small bowel diarrhea and weight loss for past 2-3 months
- Minimal response to Metronidazole and Propectalin
- Normal appetite, activity level
- Fecal PCR negative
- Radiographs performed today unremarkable CBC/Chem/UA/T4, 4 dx and GI Panel with Cortisol pending

ULTRASONOGRAPHIC EXAMINATION OF THE ABDOMEN

Urinary System

The urinary bladder is small with a normal thickness and smooth appearance of the wall. Normal anechoic urine with no sediment or uroliths evident.

Normal appearance of the trigone area, proximal urethra, and iliac blood vessels.

Normal appearance and size of the iliac lymph nodes. Ureters not visualized, which can be considered a normal finding.

Normal renal size (left measured 6.5 cm, right measured 7.1 cm), architecture, echogenic appearance, cortico-medullary differentiation, which maintains a 1:3 cortex to medulla ratio, pelvis, and capsule. No infarcts, mineralization or renoliths evident.

Normal size and appearance of the prostate with irregular curvilinear capsule. Normal appearance of the peri-prostatic tissue. The prostate measures 2.7 x 2.8 cm in size.

Adrenal Glands

The right adrenal glands were not clearly visualized, but appears to be of normal shape, echogenic appearance and size.

Spleen

Normal size and echogenic appearance. Smooth homogenous parenchyma and regular curvilinear capsule. Normal volume of the splenic vasculature without any overt congestion or thrombosis evident. No inflammatory, neoplastic, infarction, or infiltrative changes evident. The spleen measures 2.0 cm in width.

Liver

Normal size, echogenic appearance, portal markings, and regular curvilinear capsule. No nodules or masses evident. Normal appearance of the hepatic and portal vasculature.



PATIENT

Bodi Allison

SPECIES

Canine

BREED

Rottweiler

SEX

Intact male

AGE

3 years

WEIGHT

90 lbs

INTERPRETED BY

Remo Lobetti, BVSc,
MMedVet (Med),
PhD, Dipl. ECVIM

IMAGING PERFORMED BY

Dr. Tiffany Brady

HOSPITAL NAME

Shiloh VH

REFERRING VET

Dr. Andrews

INVOICE

72135

DATE

3/3/26

Gallbladder

The gallbladder is full containing normal anechoic bile. Normal thickness and echogenic appearance of the wall. Normal size and appearance of the cystic and common bile duct.

Gastrointestinal

Normal appearance of the stomach, duodenum, small intestine, ileo-cecal junction, and colon with no loss of layering, 1:3 muscularis to mucosa ratio, normal wall thickness and peristaltic activity, and no distension of the lumen. The small intestine measures up to 0.5 cm. Fecal material is present in the colon.

Pancreas

The visible sections of the pancreas are of normal size and echogenic appearance with a regular capsule. Normal echogenic appearance of the mesentery and fat surrounding the pancreas.

Free Abdomen

Normal mesenteric lymph nodes.

No ascites evident.

ULTRASONOGRAPHIC FINDINGS

- Normal ultrasound examination of the abdomen.

INTERPRETATION OF THE FINDINGS & FURTHER RECOMMENDATIONS

On this ultrasound there is no obvious etiology for the presenting clinical signs.

Although the GI tract appears ultrasonographically normal with the presenting clinical signs, an underlying enteropathy such as dietary hypersensitivity, inflammatory bowel disease, exocrine pancreatic insufficiency and with the breed of dog, primary intestinal lymphangectasia.

Further assessment would be based on the pending results, but could include endoscopy of the upper GI tract with biopsies.

Specific therapy would be dependent on an etiological diagnosis and needs to be based on the pending results.



PATIENT

Bodi Allison

SPECIES

Canine

BREED

Rottweiler

SEX

Intact male

AGE

3 years

WEIGHT

90 lbs

INTERPRETED BY

Remo Lobetti, BVSc,
MMedVet (Med),
PhD, Dipl. ECVIM

IMAGING PERFORMED BY

Dr. Tiffany Brady

HOSPITAL NAME

Shiloh VH

REFERRING VET

Dr. Andrews

INVOICE

72135

DATE

3/3/26



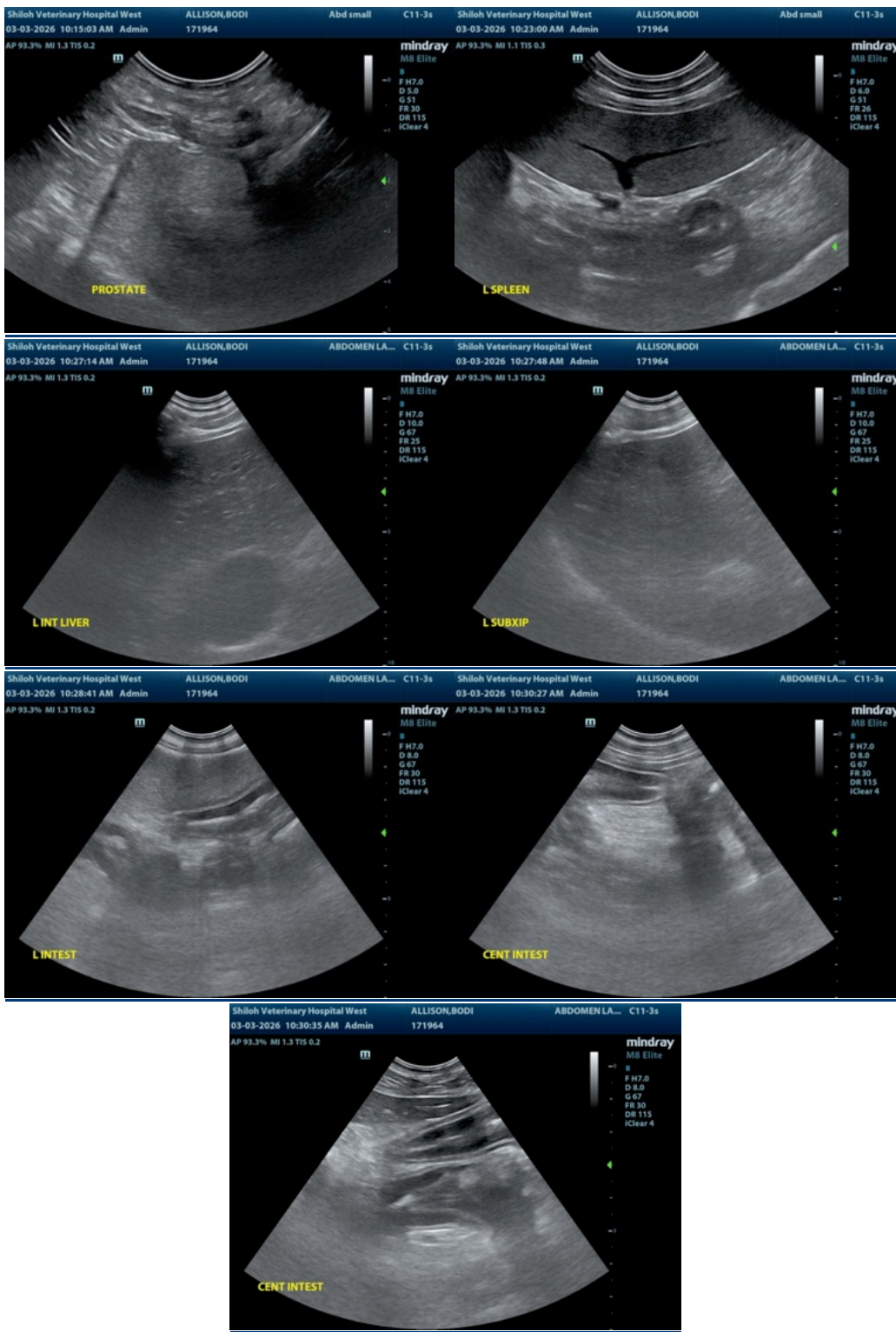

The information and recommendations provided are based on the images presented by the



PATIENT

Bodi Allison

SPECIES

Canine

BREED

Rottweiler

SEX

Intact male

AGE

3 years

WEIGHT

90 lbs

INTERPRETED BY

Remo Lobetti, BVSc,
MMedVet (Med),
PhD, Dipl. ECVIM

IMAGING PERFORMED BY

Dr. Tiffany Brady

HOSPITAL NAME

Shiloh VH

REFERRING VET

Dr. Andrews

INVOICE

72135

DATE

3/3/26

referring veterinarian/sonographer. No evaluation can be communicated regarding pathology that was not visible in the image/video clips provided.

Thank you for this referral. If the clinical or image interpretation does not parallel your findings or if I can be of any further assistance please contact me.

Remo Lobetti, BVSc, MMedVet (Med), PhD, Dipl. ECVIM (Internal Medicine)

info@sonopath.com