



## PATIENT

Freya Daniels

## SPECIES

Canine

## BREED

Labrador Retriever

## SEX

Spayed Female

## AGE

4

## WEIGHT

80.6

## INTERPRETED BY

Remo Lobetti, BVSc,  
MMedVet (Med),  
PhD, Dipl. ECVIM

## IMAGING PERFORMED BY

Dr. Amanda Favis

## HOSPITAL NAME

Ruidoso Animal Clinic

## REFERRING VET

Dr. Amanda Favis

## INVOICE

73854

## DATE

3/20/26

## PRESENTING CLINICAL SIGNS

Staging for MCT prior to surgical removal

Abnormal PE/Chem/CBC/UA Results: NSF

## ULTRASONOGRAPHIC EXAMINATION OF THE ABDOMEN

### *Urinary System*

Full urinary bladder with a normal thickness and smooth appearance of the wall. Normal anechoic urine with no sediment or uroliths evident.

Normal appearance of the trigone area, proximal urethra, and iliac blood vessels.

Normal appearance and size of the iliac lymph nodes. Ureters not visualized, which can be considered a normal finding.

Normal renal size, architecture, echogenic appearance, cortico-medullary differentiation, which maintains a 1:3 cortex to medulla ratio, pelvis, and capsule. No infarcts, mineralization or renoliths evident. Left measures 6.7 cm. Right measures 7.2 cm.

### *Adrenal Glands*

Normal shape, echogenic appearance, size, position, and appearance of the visible peri-adrenal vasculature. Left measures 0.56 cm and 0.51 cm in width. Right measures 0.87 cm in width.

### *Spleen*

Normal size (2.6 cm in width) and echogenic appearance. Smooth homogenous parenchyma and regular curvilinear capsule. Normal volume of the splenic vasculature without any overt congestion or thrombosis evident. No inflammatory, neoplastic, infarction, or infiltrative changes evident.

### *Liver*

Normal size, echogenic appearance, portal markings, and regular curvilinear capsule. No nodules or masses evident. Normal appearance of the hepatic and portal vasculature.

### *Gallbladder*

Full containing normal anechoic bile. Normal thickness and echogenic appearance of the wall. Normal size and appearance of the cystic and common bile duct.

### *Gastrointestinal*

Normal appearance of the stomach, duodenum, small intestine, ileo-cecal junction, and colon with no loss of layering, 1:3 muscularis to mucosa ratio, normal wall thickness and peristaltic activity, and no distension of the lumen.

### *Pancreas*

Visible sections presents normal size and echogenic appearance. Regular capsule. Normal echogenic appearance of the mesentery and fat surrounding the pancreas.



**PATIENT**

Freya Daniels

**SPECIES**

Canine

**BREED**

Labrador Retriever

**SEX**

Spayed Female

**AGE**

4

**WEIGHT**

80.6

**INTERPRETED BY**

Remo Lobetti, BVSc,  
MMedVet (Med),  
PhD, Dipl. ECVIM

**IMAGING PERFORMED BY**

Dr. Amanda Favis

**HOSPITAL NAME**

Ruidoso Animal Clinic

**REFERRING VET**

Dr. Amanda Favis

**INVOICE**

73854

**DATE**

3/20/26

**Free Abdomen**

Normal mesenteric lymph nodes.

No ascites evident.

**ULTRASONOGRAPHIC FINDINGS**

- Normal ultrasound examination of the abdomen.

**INTERPRETATION OF THE FINDINGS & FURTHER RECOMMENDATIONS**

On this ultrasound there is no obvious evidence of metastatic mast cell neoplasia.

Further assessment that could be considered to complete the metastatic screen would be FNA cytology of the liver and the spleen.





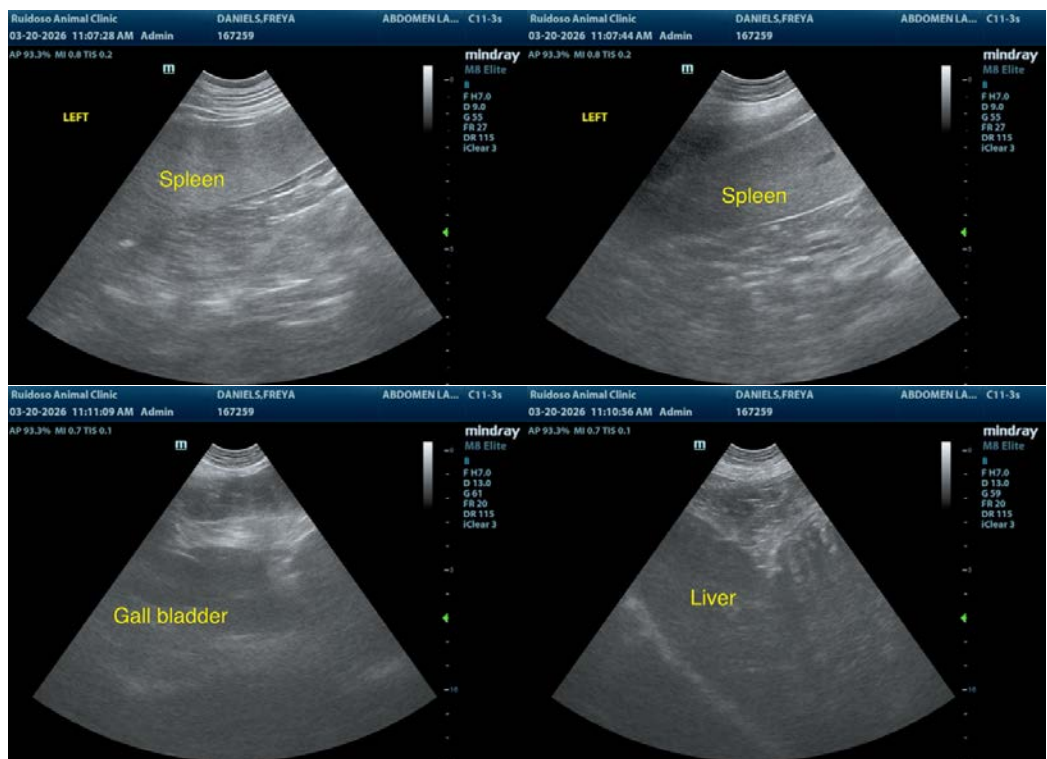

## PATIENT

Freya Daniels

## SPECIES

Canine

## BREED

Labrador Retriever

## SEX

Spayed Female

## AGE

4

## WEIGHT

80.6

## INTERPRETED BY

Remo Lobetti, BVSc,  
MMedVet (Med),  
PhD, Dipl. ECVIM

## IMAGING PERFORMED BY

Dr. Amanda Favis

## HOSPITAL NAME

Ruidoso Animal Clinic

## REFERRING VET

Dr. Amanda Favis

## INVOICE

73854

## DATE

3/20/26



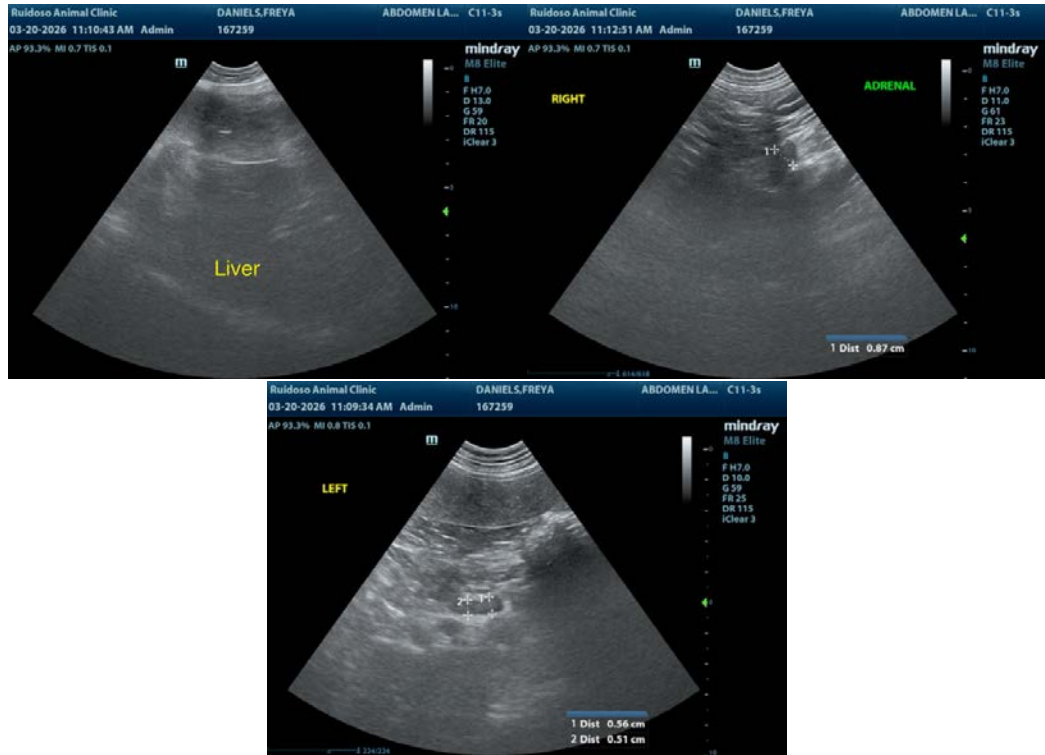

The information and recommendations provided are based on the images presented by the referring veterinarian. No evaluation can be communicated regarding pathology that was not visible in the image/video clips provided.

Thank you for this referral. If the clinical or image interpretation does not parallel your findings or if I can be of any further assistance, please contact me.

Remo Lobetti, BVSc, MMedVet (Med), PhD, Dipl. ECVIM (Internal Medicine)

[info@sonopath.com](mailto:info@sonopath.com)