



PATIENT

Cooper Neufeld

SPECIES

Canine

BREED

Pitbull

SEX

Neutered Male

AGE

8 Years

WEIGHT

63 Pounds

INTERPRETED BY

Remo Lobetti, BVSc,
 MMedVet (Med), PhD,
 Dipl. ECVIM

IMAGING PERFORMED BY

Kerri Becker

HOSPITAL NAME

Andover AH

REFERRING VET

Dr. Lawlor

INVOICE

36318

DATE

3/20/26

PRESENTING CLINICAL SIGNS

- WT loss, mild alp elev. PU/PD
- P lost 10lbs over 3 mon O reports. PUPD last few months PE unremarkable, save ocular irritation OS
- Abnormal PE/Chem/CBC/UA Results: ALP-175 amy-287 T4-3.4 UA ph-7.5 prot-2+ usg-1.037

ULTRASONOGRAPHIC EXAMINATION OF THE ABDOMEN

Urinary System

Full urinary bladder with a normal thickness and smooth appearance of the wall. Normal anechoic urine with no sediment or uroliths evident. Normal appearance of the trigone area, proximal urethra, and iliac blood vessels. Normal appearance and size of the iliac lymph nodes. Ureters not visualized, which can be considered a normal finding.

Small hypoechoic prostate was noted.

Normal renal size, architecture, echogenic appearance, cortico-medullary differentiation, which maintains a 1:3 cortex to medulla ratio, pelvis, and capsule. No infarcts, mineralization or renoliths evident. The left kidney measured 8.3 cm. The right kidney measured 6.8 cm. Normal color flow pattern was evident in both kidneys.

Adrenal Glands

Normal shape, echogenic appearance, size, position, and appearance of the visible peri-adrenal vasculature. The left adrenal gland measured 3.13 cm in length x 0.79 cm and 0.52 cm in width. The right adrenal gland measured 2.6 cm in length x 0.56 cm in width.

Spleen

Normal size (1.6 cm in width) and echogenic appearance. Smooth homogenous parenchyma and regular curvilinear capsule. Normal volume of the splenic vasculature without any overt congestion or thrombosis evident. No inflammatory, neoplastic, infarction, or infiltrative changes evident.

Liver

Normal size, echogenic appearance, portal markings, and regular curvilinear capsule. No nodules or masses evident. Normal appearance of the hepatic and portal vasculature.

Gallbladder

Full gallbladder, containing a scant amount of non-adhered hyperechogenic sediment. Normal thickness and echogenic appearance of the wall. Normal size and appearance of the cystic and common bile duct.

Gastrointestinal



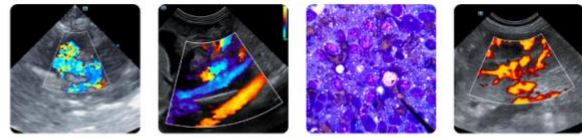

PATIENT

Cooper Neufeld

Normal appearance of the stomach, duodenum, small intestine, ileo-cecal junction, and colon with no loss of layering, 1:3 muscularis to mucosa ratio, normal wall thickness and peristaltic activity, and no distension of the lumen.

SPECIES

Canine

Pancreas

Visible sections of the pancreas are of normal size and echogenic appearance with a regular capsule. Normal echogenic appearance of the mesentery and fat surrounding the pancreas.

BREED

Pitbull

Free Abdomen

Normal mesenteric lymph nodes.

SEX

Neutered Male

No ascites evident.

ULTRASONOGRAPHIC FINDINGS

AGE

8 Years

- Normal. ultrasound examination of the abdomen

WEIGHT

63 Pounds

INTERPRETATION OF THE FINDINGS & FURTHER RECOMMENDATIONS

On this ultrasound, there is no obvious etiology for the weight loss. Although the GI tract appears ultrasonographically normal, with the weight loss, an underlying enteropathy, such as parasitic enteritis, dietary hypersensitivity, and inflammatory bowel disease should still be considered.

INTERPRETED BY

Remo Lobetti, BVSc,
MMedVet (Med), PhD,
Dipl. ECVIM

Further assessment would be fecal analysis, cobalamin and folate assay, and possibly endoscopy of the upper GI tract with biopsies.

Specific therapy would be dependent on an etiological diagnosis.

IMAGING PERFORMED BY

Kerri Becker

HOSPITAL NAME

Andover AH

REFERRING VET

Dr. Lawlor

INVOICE

36318

DATE

3/20/26



PATIENT

Cooper Neufeld

SPECIES

Canine

BREED

Pitbull

SEX

Neutered Male

AGE

8 Years

WEIGHT

63 Pounds

INTERPRETED BY

Remo Lobetti, BVSc,
 MMedVet (Med), PhD,
 Dipl. ECVIM

IMAGING PERFORMED BY

Kerri Becker

HOSPITAL NAME

Andover AH

REFERRING VET

Dr. Lawlor

INVOICE

36318

DATE

3/20/26





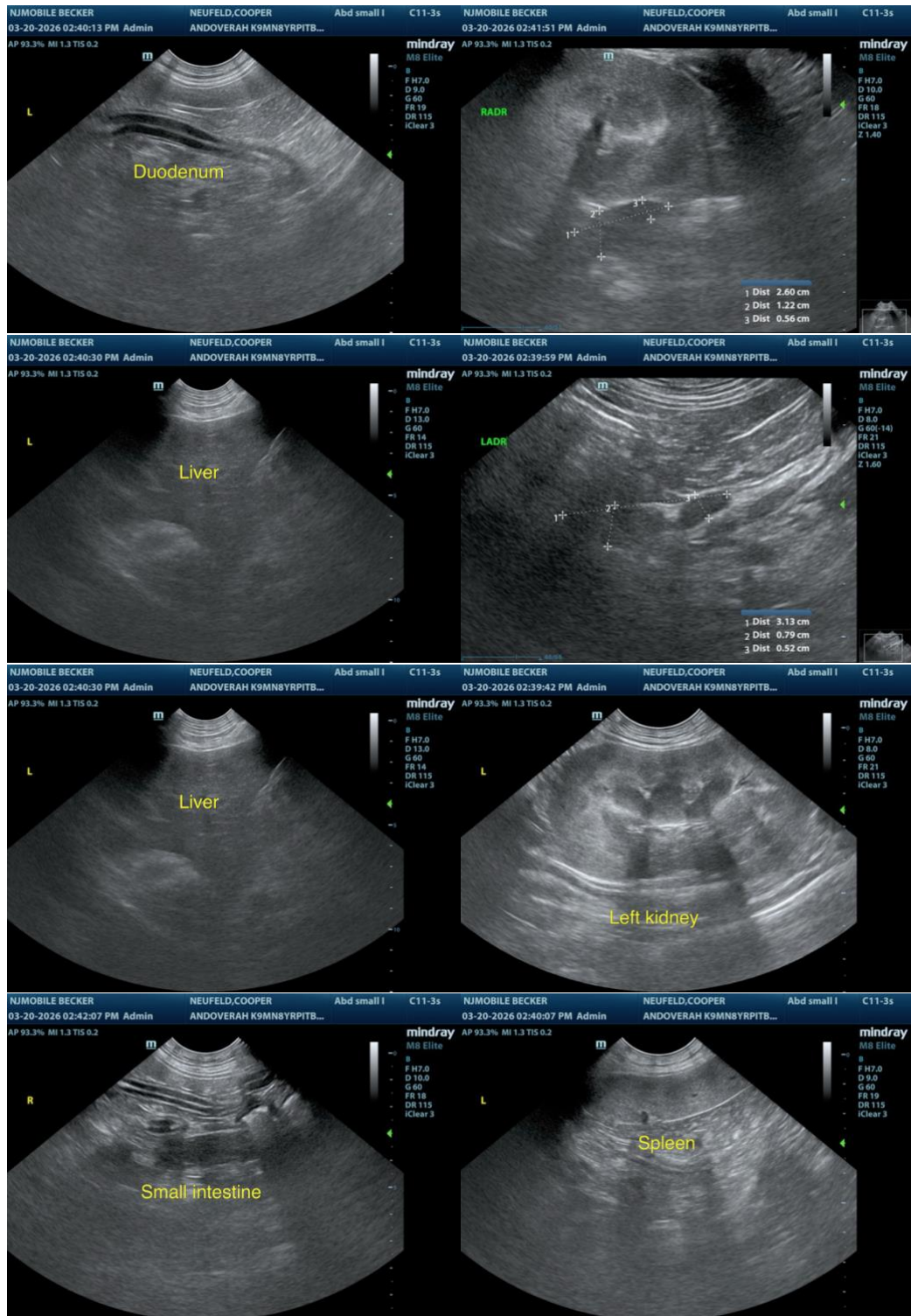

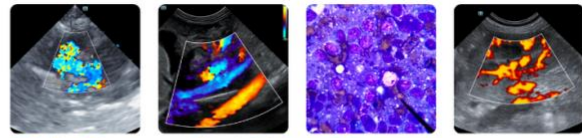

PATIENT

Cooper Neufeld

SPECIES

Canine

BREED

Pitbull

SEX

Neutered Male

AGE

8 Years

WEIGHT

63 Pounds

INTERPRETED BY

Remo Lobetti, BVSc,
MMedVet (Med), PhD,
Dipl. ECVIM

IMAGING PERFORMED BY

Kerri Becker

HOSPITAL NAME

Andover AH

REFERRING VET

Dr. Lawlor

INVOICE

36318

DATE

3/20/26



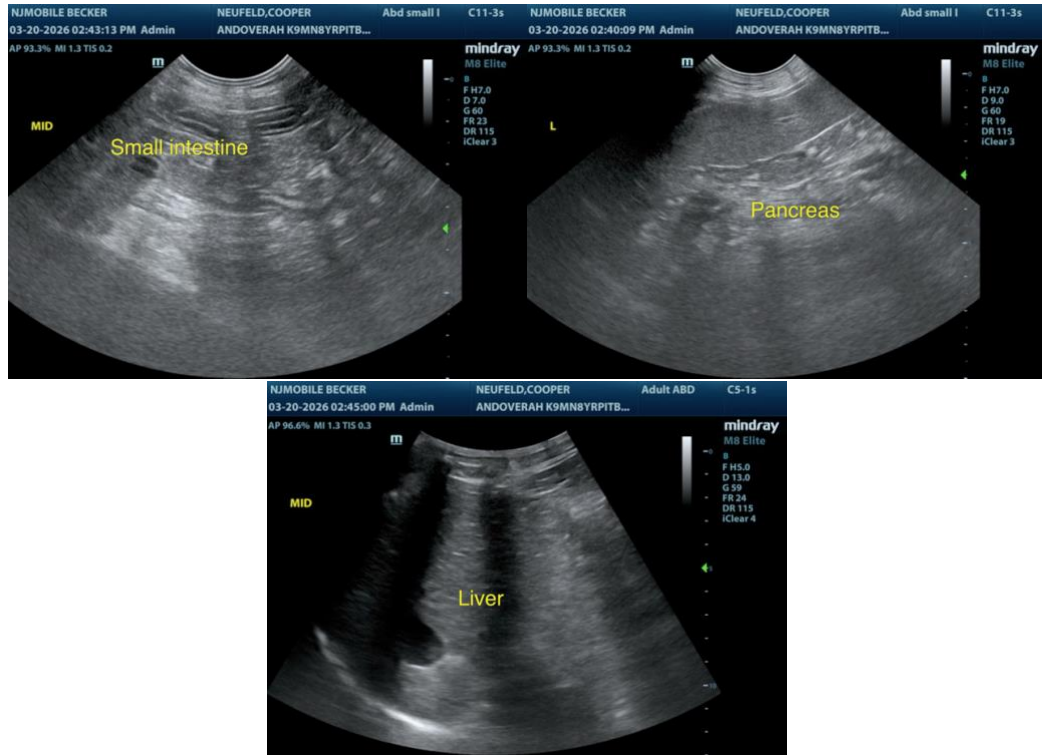

The information and recommendations provided are based on the images presented by the referring veterinarian/sonographer. No evaluation can be communicated regarding pathology that was not visible in the image/video clips provided.

Thank you for this referral. If the clinical or image interpretation does not parallel your findings or if I can be of any further assistance, please contact me.

Remo Lobetti, BVSc, MMedVet (Med), PhD, Dipl. ECVIM (Internal Medicine)

info@sonopath.com