



PATIENT

Lexy Lemons

SPECIES

Canine

BREED

Poodle Mix

SEX

Spayed female

AGE

8 years

WEIGHT

62 lbs

INTERPRETED BY

Remo Lobetti, BVSc,
MMedVet (Med),
PhD, Dipl. ECVIM

IMAGING PERFORMED BY

Dr. Cory Bassett

HOSPITAL NAME

All Creatures Small AH

REFERRING VET

Dr. Bassett

INVOICE

72124

DATE

3/2/26

PRESENTING CLINICAL SIGNS

- On routine annual bloodwork found kidney elevations (see below) much higher than last January. Confirmed with owner no chance of raisin or grape ingestion.
- P has lost 14 lbs since Jan 2025. O hasn't seen any symptoms of renal failure at home.
- Other than dental calculus no major medical history.
- Has kept up on vaccines throughout life including leptospirosis and Lyme.
- 2/27/26 CBC wnl; Chem - Crea 5.6 (0.5-1.8), BUN 83 (7-27), SDMA 88 (0-14), all else including cortisol wnl; Urine SpG 1.013 1/3/2025 CBC wnl; Chem - Crea 1.9, BUN 39, (SDMA not run); Urine SpG 1.023

ULTRASONOGRAPHIC EXAMINATION OF THE ABDOMEN

Urinary System

The urinary bladder is full with a normal thickness and smooth appearance of the wall. Normal anechoic urine with no sediment or uroliths evident.

Normal appearance of the trigone area, proximal urethra, and iliac blood vessels.

Normal appearance and size of the iliac lymph nodes. Ureters not visualized, which can be considered a normal finding.

Normal renal size (left measured 5.5 cm, right measured 5.2 cm), increased echogenic appearance, some loss of cortico-medullary differentiation, and normal pelvis and capsule. No infarcts, mineralization or renoliths evident. Normal color flow pattern is evident in both kidneys.

Adrenal Glands

The adrenal glands are not clearly visualized, but appear to be of normal shape, echogenic appearance and size.

Spleen

Normal size and echogenic appearance. Smooth homogenous parenchyma and regular curvilinear capsule. Normal volume of the splenic vasculature without any overt congestion or thrombosis evident. No inflammatory, neoplastic, infarction, or infiltrative changes evident. The spleen measured 2.3 cm in width.

Liver

Normal size, echogenic appearance, portal markings, and regular curvilinear capsule. No nodules or masses evident. Normal appearance of the hepatic and portal vasculature.



PATIENT

Lexy Lemons

SPECIES

Canine

BREED

Poodle Mix

SEX

Spayed female

AGE

8 years

WEIGHT

62 lbs

INTERPRETED BY

Remo Lobetti, BVSc,
MMedVet (Med),
PhD, Dipl. ECVIM

IMAGING PERFORMED BY

Dr. Cory Bassett

HOSPITAL NAME

All Creatures Small AH

REFERRING VET

Dr. Bassett

INVOICE

72124

DATE

3/2/26

Gallbladder

The gallbladder is small containing normal anechoic bile. Normal thickness and echogenic appearance of the wall. Normal size and appearance of the cystic and common bile duct.

Gastrointestinal

Normal appearance of the stomach, duodenum, small intestine, ileo-cecal junction, and colon with no loss of layering, 1:3 muscularis to mucosa ratio, normal wall thickness and peristaltic activity, and no distension of the lumen.

Pancreas

The visible sections of the pancreas are of normal size and echogenic appearance with a regular capsule. Normal echogenic appearance of the mesentery and fat surrounding the pancreas.

Free Abdomen

Normal mesenteric lymph nodes.

No ascites evident.

ULTRASONOGRAPHIC FINDINGS

- Renal disease.

INTERPRETATION OF THE FINDINGS & FURTHER RECOMMENDATIONS

The appearance of the kidneys would be consistent with chronic kidney disease and in line with the patient's history, urinalysis findings and blood work.

Further assessment of the renal disease (if not already done) would be urine culture, UPC and blood pressure.

Management of the renal disease would be feeding a renal diet, enteric phosphate binders as needed and possibly either an ace inhibitor or receptor blocker.



PATIENT

Lexy Lemons

SPECIES

Canine

BREED

Poodle Mix

SEX

Spayed female

AGE

8 years

WEIGHT

62 lbs

INTERPRETED BY

Remo Lobetti, BVSc,
MMedVet (Med),
PhD, Dipl. ECVIM

IMAGING PERFORMED BY

Dr. Cory Bassett

HOSPITAL NAME

All Creatures Small AH

REFERRING VET

Dr. Bassett

INVOICE

72124

DATE

3/2/26





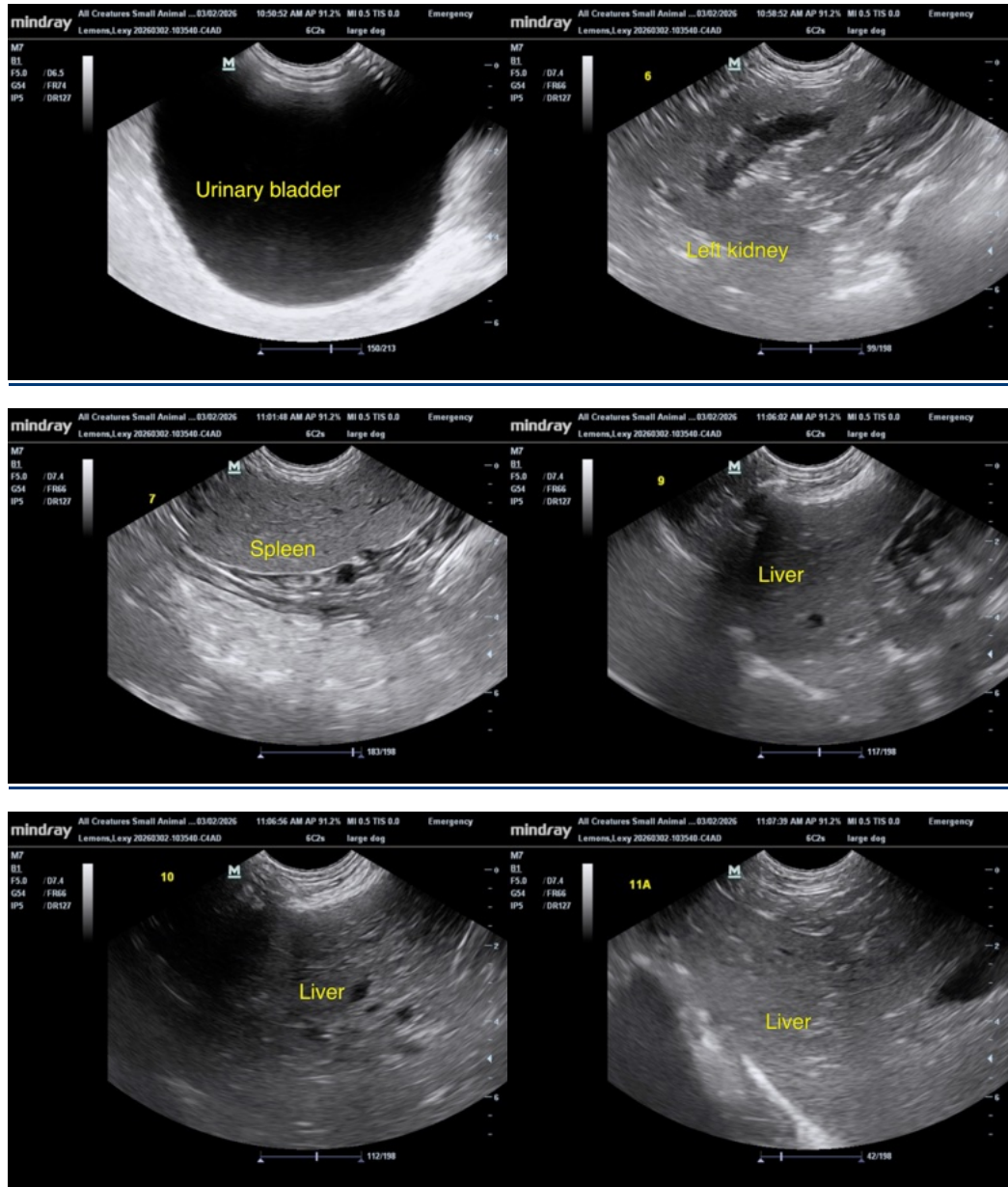

PATIENT

Lexy Lemons

SPECIES

Canine

BREED

Poodle Mix

SEX

Spayed female

AGE

8 years

WEIGHT

62 lbs

INTERPRETED BY

Remo Lobetti, BVSc,
MMedVet (Med),
PhD, Dipl. ECVIM

IMAGING PERFORMED BY

Dr. Cory Bassett

HOSPITAL NAME

All Creatures Small AH

REFERRING VET

Dr. Bassett

INVOICE

72124

DATE

3/2/26



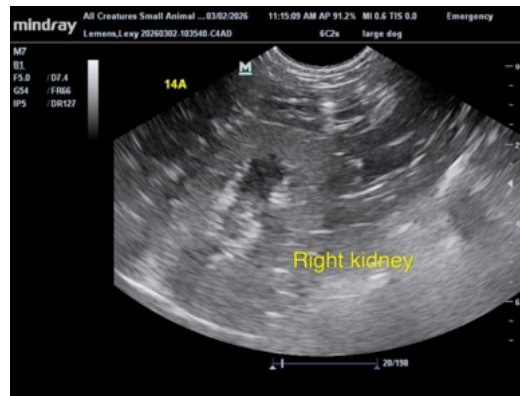

The information and recommendations provided are based on the images presented by the referring veterinarian/sonographer. No evaluation can be communicated regarding pathology that was not visible in the image/video clips provided.

Thank you for this referral. If the clinical or image interpretation does not parallel your findings or if I can be of any further assistance please contact me.

Remo Lobetti, BVSc, MMedVet (Med), PhD, Dipl. ECVIM (Internal Medicine)

info@sonopath.com