



PATIENT

Paisley Crupi

SPECIES

Feline

BREED

Domesetic Longhair

SEX

Spayed Female

AGE

17 Years 4 Months

WEIGHT

6.86

INTERPRETED BY

Remo Lobetti, BVSc,
MMedVet (Med),
PhD, Dipl. ECVIM

IMAGING PERFORMED BY

Dr. Robyn Lantz

HOSPITAL NAME

Eastgate Veterinary
Clinic

REFERRING VET

Dr. Robyn Lantz

INVOICE

73655

DATE

3/13/26

PRESENTING CLINICAL SIGNS

P has managed hyperthyroid. P also has kidney concerns. Elevated liver values. P has also been vocalizing at random times at night

Abnormal PE/Chem/CBC/UA Results: ALT (SGPT) 145 (HIGH) CALCIUM 11.2 (HIGH) SODIUM 160 (HIGH) CPK 927 (HIGH) Neutrophils 1,944 (LOW) 54 Lymphocytes 1,152 (LOW) 32 Urinalysis Protein 2+ (HIGH) Occult Blood 3+ (HIGH) RBC 21-50 (HIGH) Renal Tech Prediction POSITIVE

ULTRASONOGRAPHIC EXAMINATION OF THE ABDOMEN

Urinary System

Full urinary bladder with a normal thickness and smooth appearance of the wall. Normal anechoic urine with no sediment or uroliths evident.

Normal appearance of the trigone area, proximal urethra, and iliac blood vessels.

Normal appearance and size of the iliac lymph nodes. Ureters not visualized, which can be considered a normal finding.

Normal renal size (left 3.0 cm, right 3.1 cm), with increased echogenic appearance, some loss of cortico-medullary differentiation, and normal pelvis and capsule. No infarcts or renoliths evident. Bilateral pelvic mineralization evident, worse in the right kidney. Normal color flow pattern evident in both kidneys.

Adrenal Glands

Normal shape, echogenic appearance, size, position, and appearance of the visible peri-adrenal vasculature. Left measures 0.32 cm in width. Right measures 0.26 cm in width.

Spleen

Normal size (1.0 cm in width) and echogenic appearance. Smooth homogenous parenchyma and regular curvilinear capsule. Normal volume of the splenic vasculature without any overt congestion or thrombosis evident. No inflammatory, neoplastic, infarction, or infiltrative changes evident.

Liver

Normal size, echogenic appearance, portal markings, and regular curvilinear capsule. No nodules or masses evident. Normal appearance of the hepatic and portal vasculature.

Gallbladder

Full containing normal anechoic bile. Normal thickness and echogenic appearance of the wall. Normal size and appearance of the cystic and common bile duct.

Gastrointestinal

Normal appearance of the stomach, duodenum, small intestine, ileo-cecal junction, and colon with no loss of layering, 1:3 muscularis to mucosa ratio, normal wall thickness and peristaltic activity, and no distension of the lumen.



PATIENT

Paisley Crupi

SPECIES

Feline

BREED

Domesetic Longhair

SEX

Spayed Female

AGE

17 Years 4 Months

WEIGHT

6.86

INTERPRETED BY

Remo Lobetti, BVSc,
MMedVet (Med),
PhD, Dipl. ECVIM

IMAGING PERFORMED BY

Dr. Robyn Lantz

HOSPITAL NAME

Eastgate Veterinary
Clinic

REFERRING VET

Dr. Robyn Lantz

INVOICE

73655

DATE

3/13/26

Pancreas

Visible sections present normal size and echogenic appearance. Regular capsule. Normal echogenic appearance of the mesentery and fat surrounding the pancreas.

Free Abdomen

Normal mesenteric lymph nodes.

No ascites evident.

Thorax

Normal appearance of the heart. No pleural or pericardial effusion evident.

ULTRASONOGRAPHIC FINDINGS

- Renal disease.

INTERPRETATION OF THE FINDINGS & FURTHER RECOMMENDATIONS

The appearance of the kidneys would be consistent with chronic kidney disease. The pelvic mineralization can be ascribed to the chronic renal changes.

On this ultrasound there is no obvious evidence for the hypercalcemia. The elevated liver enzyme activity can be ascribed to the hyperthyroidism.

Further assessment that could be considered would be UPC and a hypercalcemia of malignancy panel.

Specific therapy would be dependent on an etiological diagnosis.





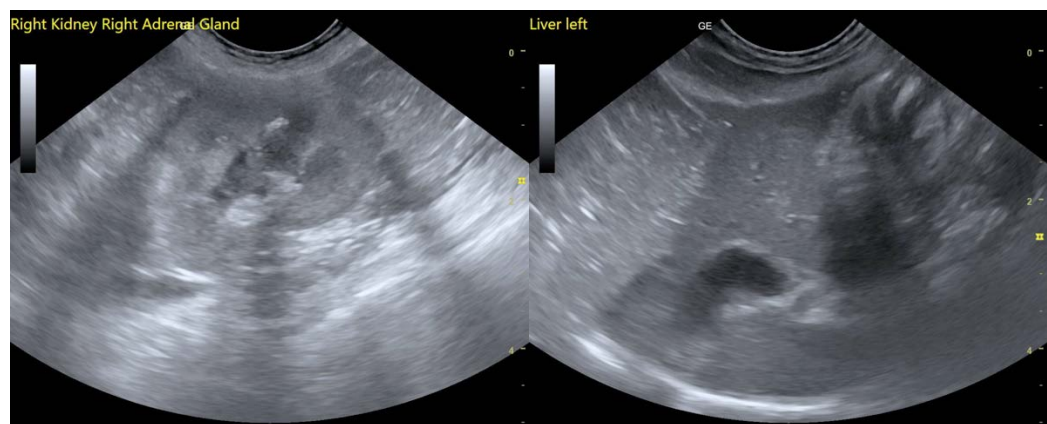

PATIENT

Paisley Crupi

SPECIES

Feline

BREED

Domesetic Longhair

SEX

Spayed Female

AGE

17 Years 4 Months

WEIGHT

6.86

INTERPRETED BY

Remo Lobetti, BVSc,
MMedVet (Med),
PhD, Dipl. ECVIM

IMAGING PERFORMED BY

Dr. Robyn Lantz

HOSPITAL NAME

Eastgate Veterinary
Clinic

REFERRING VET

Dr. Robyn Lantz

INVOICE

73655

DATE

3/13/26





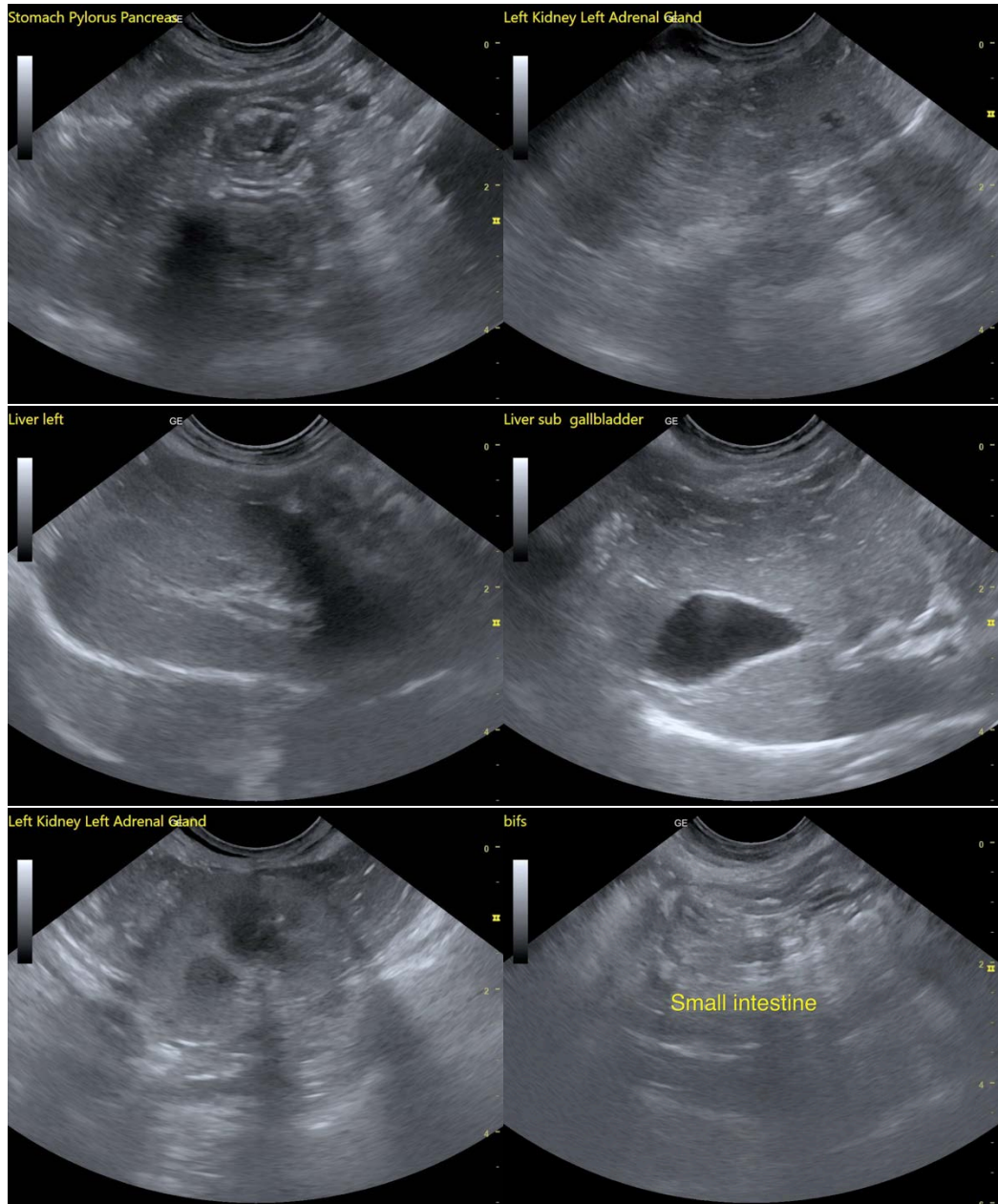

PATIENT

Paisley Crupi

SPECIES

Feline

BREED

Domesetic Longhair

SEX

Spayed Female

AGE

17 Years 4 Months

WEIGHT

6.86

INTERPRETED BY

Remo Lobetti, BVSc,
MMedVet (Med),
PhD, Dipl. ECVIM

IMAGING PERFORMED BY

Dr. Robyn Lantz

HOSPITAL NAME

Eastgate Veterinary
Clinic

REFERRING VET

Dr. Robyn Lantz

INVOICE

73655

DATE

3/13/26



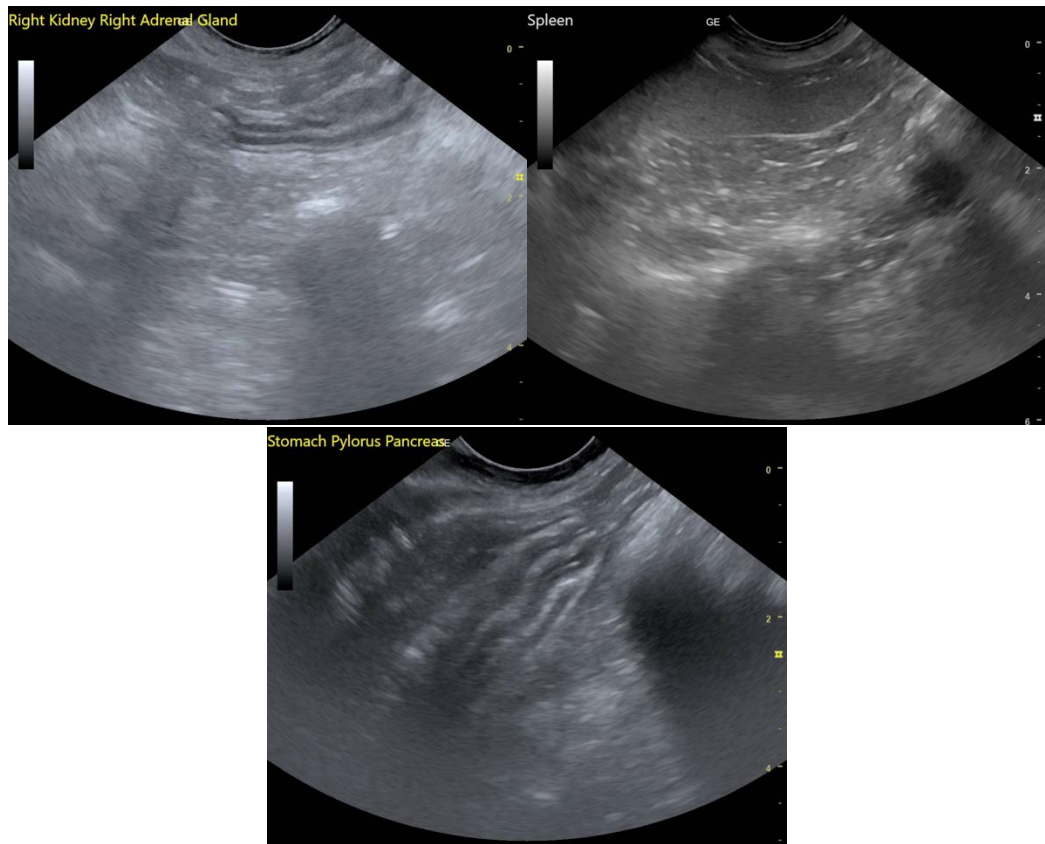

The information and recommendations provided are based on the images presented by the referring veterinarian. No evaluation can be communicated regarding pathology that was not visible in the image/video clips provided.

Thank you for this referral. If the clinical or image interpretation does not parallel your findings or if I can be of any further assistance, please contact me.

Remo Lobetti, BVSc, MMedVet (Med), PhD, Dipl. ECVIM (Internal Medicine)

info@sonopath.com