



PATIENT

Emmett Skaufel

SPECIES

Canine

BREED

Golden Retriever

SEX

Neutered male

AGE

11 years

WEIGHT

26.2 kg

INTERPRETED BY

Remo Lobetti, BVSc,
MMedVet (Med),
PhD, Dipl. ECVIM

IMAGING PERFORMED BY

Patti Mayfield

HOSPITAL NAME

Sunriver VC

REFERRING VET

Dr. Smith

INVOICE

73429

DATE

3/11/26

PRESENTING CLINICAL SIGNS

- 2/27/26: P had presented for acute vomiting and diarrhea. P had one urinary accident overnight. P was treated with SQ LRS, Cerenia, Provable, Psyllium Husk, and GI diet. Labwork showed pancreatitis.
- Incidental finding of gradual weight loss of 10 pounds over the last year.
- P does have a history of AGASACA completely excised from the left anal gland 08/2024.
- P had been seen the week prior on 2/20/26 for radiographs post vomiting a sock.
- 2/20/26: - Abdominal Rads: stomach and intestines appear empty with no signs of obstruction noted 2/27/26: - Thoracic Rads: NSF - CBC: WBC 19.9, NEU 16.577, MONO 1.333, EOS 0.1, otherwise WNL - CHEM: LIPASE 377, cPL 469, otherwise WNL - UA: BILI 2+, other WNL - T4: 3.2 - HWT: negative - Fecal: pending

ULTRASONOGRAPHIC EXAMINATION OF THE ABDOMEN

Urinary System

The urinary bladder is full with a normal thickness and smooth appearance of the wall. Normal anechoic urine with no sediment or uroliths evident.

Normal appearance of the trigone area, proximal urethra, and iliac blood vessels.

Normal appearance and size of the iliac lymph nodes. Ureters not visualized, which can be considered a normal finding.

Normal renal size (left measured 6.7 cm, right measured 6.5 cm), architecture, echogenic appearance, cortico-medullary differentiation, which maintains a 1:3 cortex to medulla ratio, pelvis, and capsule. No infarcts, mineralization or renoliths evident. Normal color flow pattern is evident in both kidneys.

The prostate is small and hypogenic measuring 1.1 cm in width.

Adrenal Glands

Normal shape, echogenic appearance, size, position, and appearance of the visible peri-adrenal vasculature. Left adrenal gland measured 2.79 cm in length x 0.6 cm and 0.64 cm in width. The right adrenal gland measured 2.38 cm in length x 1.01 cm in width.

Spleen

Normal size and echogenic appearance. Smooth homogenous parenchyma and regular curvilinear capsule. Normal volume of the splenic vasculature without any overt congestion or thrombosis evident. No inflammatory, neoplastic, infarction, or infiltrative changes evident. The spleen measured 2.4 cm in width.



PATIENT

Emmett Skaufel

SPECIES

Canine

BREED

Golden Retriever

SEX

Neutered male

AGE

11 years

WEIGHT

26.2 kg

INTERPRETED BY

Remo Lobetti, BVSc,
MMedVet (Med),
PhD, Dipl. ECVIM

IMAGING PERFORMED BY

Patti Mayfield

HOSPITAL NAME

Sunriver VC

REFERRING VET

Dr. Smith

INVOICE

73429

DATE

3/11/26

Liver

Normal size, echogenic appearance, portal markings, and regular curvilinear capsule. No nodules or masses evident. Normal appearance of the hepatic and portal vasculature.

Gallbladder

The gallbladder is full containing normal anechoic bile. Normal thickness and echogenic appearance of the wall. Normal size and appearance of the cystic and common bile duct.

Gastrointestinal

Normal appearance of the stomach, duodenum, small intestine, ileo-cecal junction, and colon with no loss of layering, 1:3 muscularis to mucosa ratio, normal wall thickness and peristaltic activity, and no distension of the lumen. Small amount of ingesta is present in the stomach compatible with a recent meal. Fecal material is present in the colon.

Pancreas

The visible sections of the pancreas are of normal size and echogenic appearance with a regular capsule. Normal echogenic appearance of the mesentery and fat surrounding the pancreas.

Free Abdomen

Normal mesenteric lymph nodes.

No ascites evident.

ULTRASONOGRAPHIC FINDINGS

- Normal ultrasound examination of the abdomen.

INTERPRETATION OF THE FINDINGS & FURTHER RECOMMENDATIONS

No specific therapy is recommended at this time.



PATIENT

Emmett Skaufel

SPECIES

Canine

BREED

Golden Retriever

SEX

Neutered male

AGE

11 years

WEIGHT

26.2 kg

INTERPRETED BY

Remo Lobetti, BVSc,
MMedVet (Med),
PhD, Dipl. ECVIM

IMAGING PERFORMED BY

Patti Mayfield

HOSPITAL NAME

Sunriver VC

REFERRING VET

Dr. Smith

INVOICE

73429

DATE

3/11/26





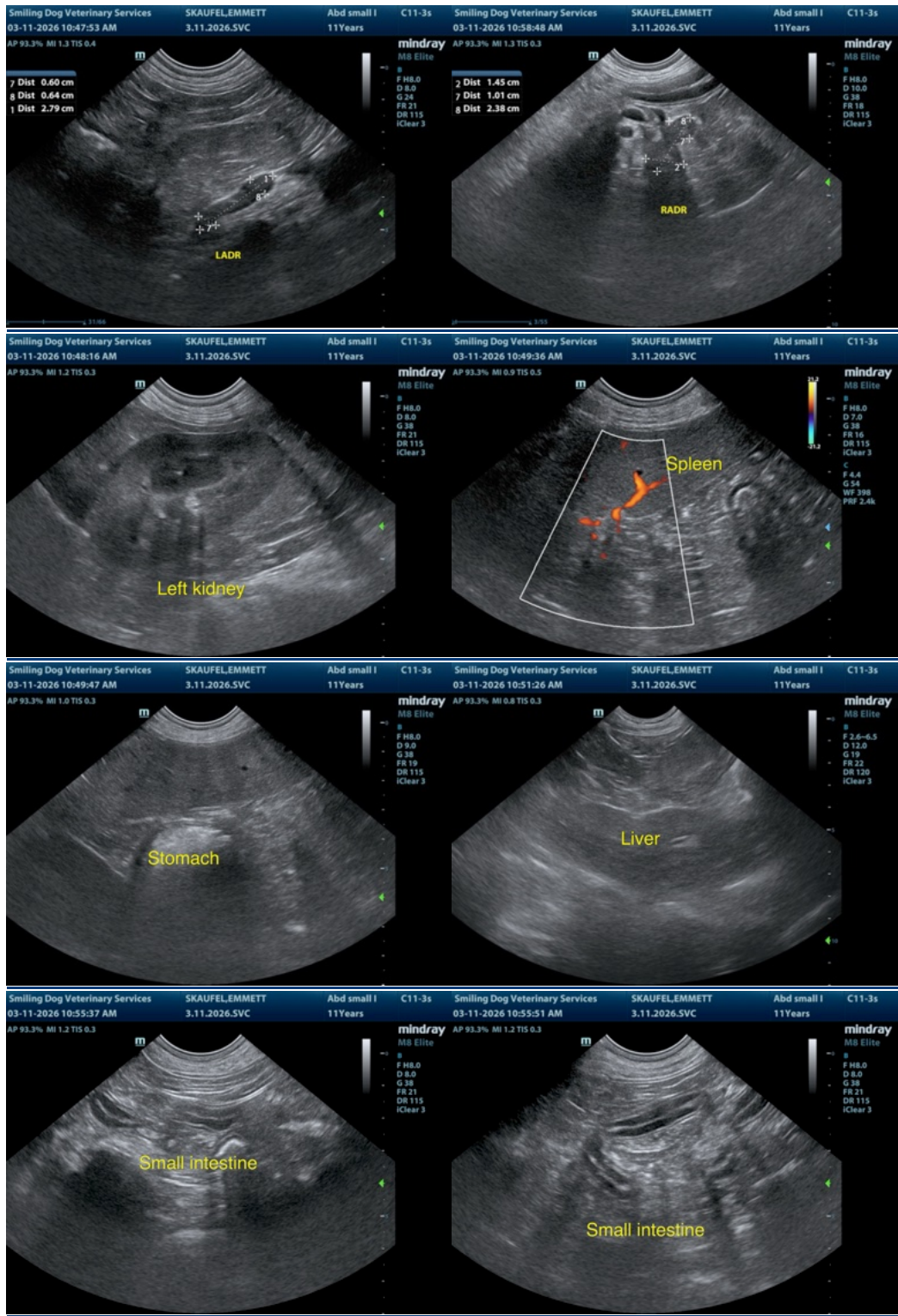

PATIENT

Emmett Skaufel

SPECIES

Canine

BREED

Golden Retriever

SEX

Neutered male

AGE

11 years

WEIGHT

26.2 kg

INTERPRETED BY

Remo Lobetti, BVSc,
MMedVet (Med),
PhD, Dipl. ECVIM

IMAGING PERFORMED BY

Patti Mayfield

HOSPITAL NAME

Sunriver VC

REFERRING VET

Dr. Smith

INVOICE

73429

DATE

3/11/26

The information and recommendations provided are based on the images presented by the referring veterinarian/sonographer. No evaluation can be communicated regarding pathology that was not visible in the image/video clips provided.

Thank you for this referral. If the clinical or image interpretation does not parallel your findings or if I can be of any further assistance please contact me.

Remo Lobetti, BVSc, MMedVet (Med), PhD, Dipl. ECVIM (Internal Medicine)

info@sonopath.com