



PATIENT

Benji Panciroli

SPECIES

Feline

BREED

Domestic Shorthair

SEX

Neutered Male

AGE

9 Years

WEIGHT

13

INTERPRETED BY

Remo Lobetti, BVSc,
MMedVet (Med),
PhD, Dipl. ECVIM

IMAGING PERFORMED BY

Dr. Sreenivasa
Maddineni

HOSPITAL NAME

West Babylon Animal
Hospital

REFERRING VET

Dr. Sreenivasa
Maddineni

INVOICE

73157

DATE

2/20/26

PRESENTING CLINICAL SIGNS

Lethargy, eating less for 1 week.

Abnormal PE/Chem/CBC/UA Results: Elevated liver enzymes - AST - 580 (10-100) - ALT - 1136 (10-100) - Alk Phos - 707(6-102) - T.Bilirubin - 6.9(0.1-0.4) - T4 - 8.1 (0.8-4.0)

ULTRASONOGRAPHIC EXAMINATION OF THE ABDOMEN

Urinary System

Full urinary bladder with a normal thickness and smooth appearance of the wall. Normal anechoic urine with no sediment or uroliths evident.

Normal appearance of the trigone area, proximal urethra, and iliac blood vessels.

Normal appearance and size of the iliac lymph nodes. Ureters not visualized, which can be considered a normal finding.

Normal renal size, architecture, echogenic appearance, cortico-medullary differentiation, which maintains a 1:3 cortex to medulla ratio, pelvis, and capsule. No infarcts, mineralization or renoliths evident. Left kidney measured 4.1 cm. Right kidney measured 3.8 cm.

Adrenal Glands

Normal shape, echogenic appearance, size, position, and appearance of the visible peri-adrenal vasculature. Left measures 0.84 cm in length x 0.35 cm and 0.32 cm in width. Right measures 0.50 cm in length x 0.40 cm and 0.35 cm in width.

Spleen

Normal size (0.90 cm in width) and echogenic appearance. Smooth homogenous parenchyma and regular curvilinear capsule. Normal volume of the splenic vasculature without any overt congestion or thrombosis evident. No inflammatory, neoplastic, infarction, or infiltrative changes evident.

Liver

Normal size, echogenic appearance, with increased portal markings, and a regular curvilinear capsule. No nodules or masses evident. Normal appearance of the hepatic and portal vasculature.

Gallbladder

Small containing normal anechoic bile and a small cholelith measuring approximately 0.60 cm in size. Normal thickness and echogenic appearance of the wall. Normal size and appearance of the cystic and common bile duct.

Gastrointestinal

Normal appearance of the stomach, duodenum, small intestine, ileo-cecal junction, and colon with no loss of layering, 1:3 muscularis to mucosa ratio, normal wall thickness and peristaltic activity, and no distension of the lumen. Stomach wall measures 0.41 cm. Small intestinal wall measures 0.26 cm. Fecal material present within the colon.



PATIENT

Benji Panciroli

SPECIES

Feline

BREED

Domestic Shorthair

SEX

Neutered Male

AGE

9 Years

WEIGHT

13

INTERPRETED BY

Remo Lobetti, BVSc,
MMedVet (Med),
PhD, Dipl. ECVIM

IMAGING PERFORMED BY

Dr. Sreenivasa
Maddineni

HOSPITAL NAME

West Babylon Animal
Hospital

REFERRING VET

Dr. Sreenivasa
Maddineni

INVOICE

73157

DATE

2/20/26

Pancreas

Visible sections presents normal size and echogenic appearance. Regular capsule. Normal echogenic appearance of the mesentery and fat surrounding the pancreas.

Free Abdomen

Normal mesenteric lymph nodes.

No ascites evident.

ULTRASONOGRAPHIC FINDINGS

- Hepatopathy.
- Cholelith.

INTERPRETATION OF THE FINDINGS & FURTHER RECOMMENDATIONS

Etiologies for the hepatopathy would be cholangiohepatitis complex, neutrophilic/lymphocytic cholangitis, acute hepatitis (toxins, viral, bacterial), and possibly infiltrative neoplasia.

The cholelith can be considered an incidental finding.

Further assessment would be FNA cytology of the liver. However, a tru-cut or wedge biopsy may be required for a final etiological diagnosis.

Specific therapy would be dependent on an etiological diagnosis.

Symptomatic management that could be considered would be fluid therapy as needed, correction of any electrolyte anomalies, course of antibiotics (penicillins, cephalosporins, quinolones) and Ursodiol. Pending response, a course of Prednisolone could also be considered.





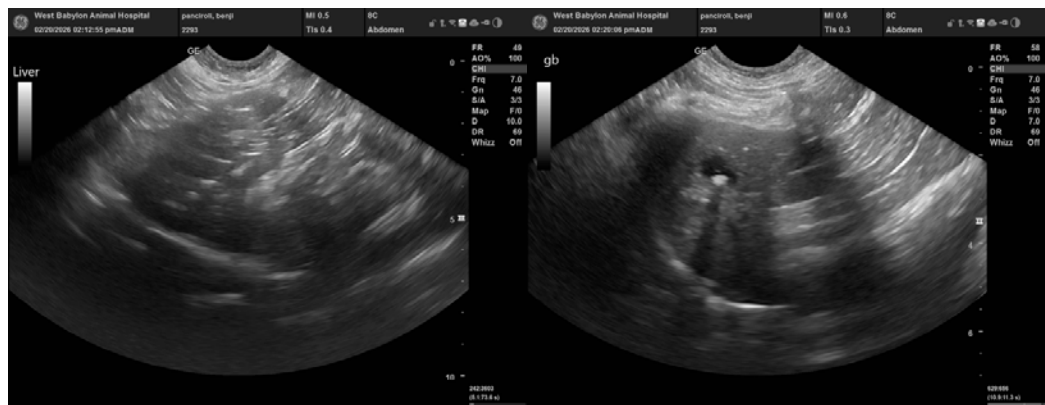

PATIENT

Benji Panciroli

SPECIES

Feline

BREED

Domestic Shorthair

SEX

Neutered Male

AGE

9 Years

WEIGHT

13

INTERPRETED BY

Remo Lobetti, BVSc,
MMedVet (Med),
PhD, Dipl. ECVIM

IMAGING PERFORMED BY

Dr. Sreenivasa
Maddineni

HOSPITAL NAME

West Babylon Animal
Hospital

REFERRING VET

Dr. Sreenivasa
Maddineni

INVOICE

73157

DATE

2/20/26





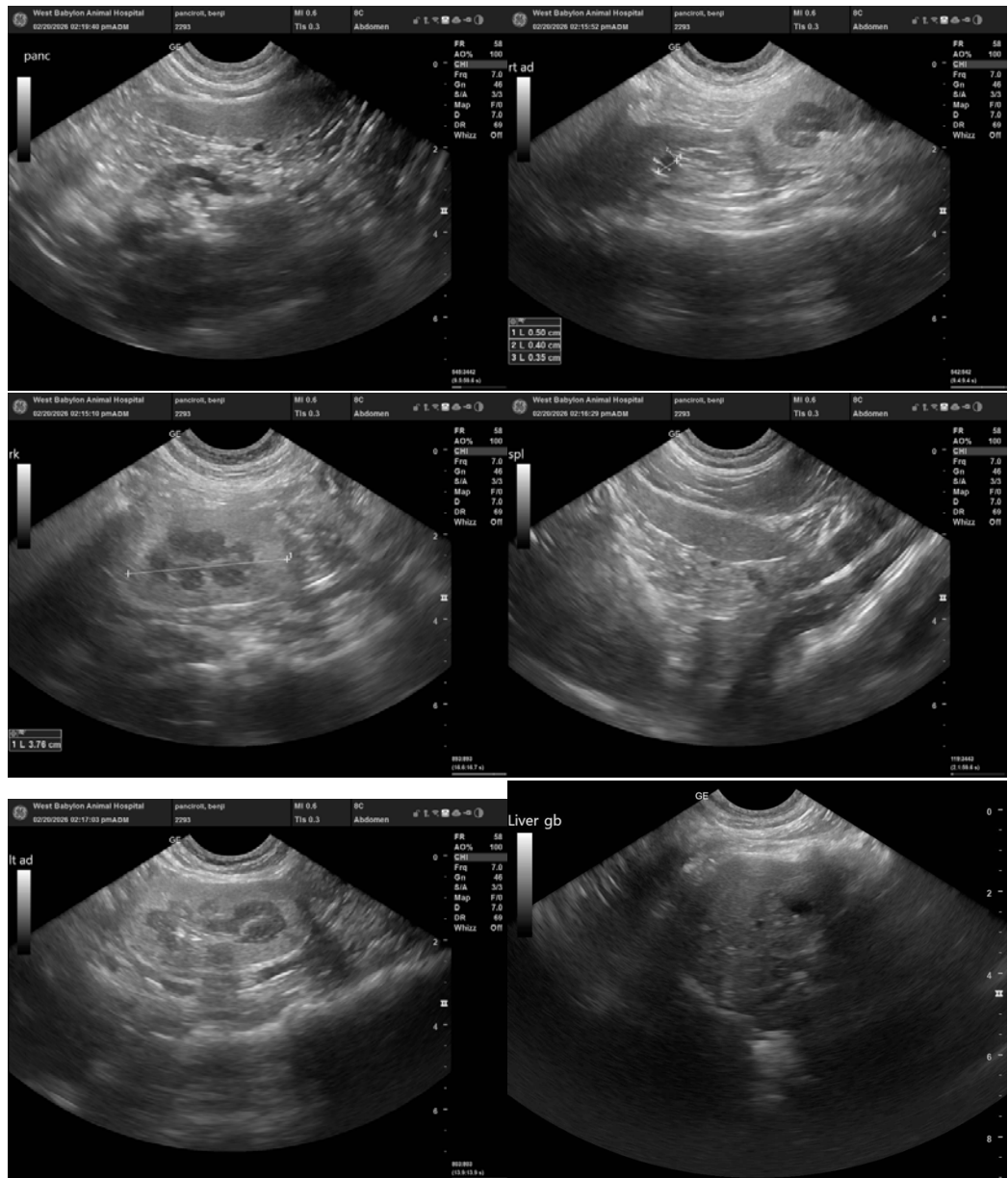

PATIENT

Benji Panciroli

SPECIES

Feline

BREED

Domestic Shorthair

SEX

Neutered Male

AGE

9 Years

WEIGHT

13

INTERPRETED BY

Remo Lobetti, BVSc,
MMedVet (Med),
PhD, Dipl. ECVIM

IMAGING PERFORMED BY

Dr. Sreenivasa
Maddineni

HOSPITAL NAME

West Babylon Animal
Hospital

REFERRING VET

Dr. Sreenivasa
Maddineni

INVOICE

73157

DATE

2/20/26



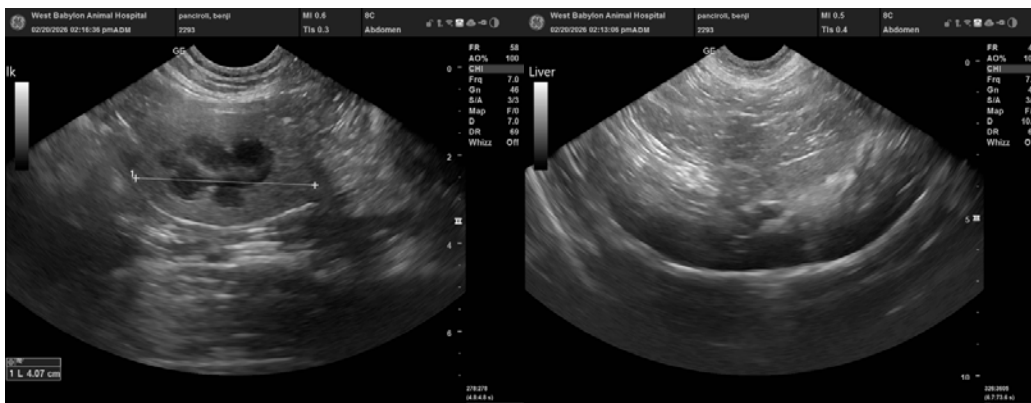

The information and recommendations provided are based on the images presented by the referring veterinarian. No evaluation can be communicated regarding pathology that was not visible in the image/video clips provided.

Thank you for this referral. If the clinical or image interpretation does not parallel your findings or if I can be of any further assistance, please contact me.

Remo Lobetti, BVSc, MMedVet (Med), PhD, Dipl. ECVIM (Internal Medicine)

info@sonopath.com