

PATIENT

Golanth Muller

SPECIES

Feline

BREED

DSH

SEX

Neutered Male

AGE

14

WEIGHT

6.45

INTERPRETED BY

Remo Lobetti, BVSc,
MMedVet (Med),
PhD, Dipl. ECVIM

IMAGING PERFORMED BY

Dr. Cassidy Stone

HOSPITAL NAME

Petroglyph Animal
Hospital

REFERRING VET

Dr. Cassidy Stone

INVOICE

72971

DATE

2/13/26

PRESENTING CLINICAL SIGNS

Chronic diarrhea P whole life, worse recently. Suspect IBD versus lymphoma

Abnormal PE/Chem/CBC/UA Results: Elevated SDMA and BUN - suspect from dehydration

ULTRASONOGRAPHIC EXAMINATION OF THE ABDOMEN

Urinary System

Full urinary bladder containing a scant amount of floating hyperechogenic sediment, with a normal thickness and smooth appearance of the wall.

Normal appearance of the trigone area, proximal urethra, and iliac blood vessels.

Normal appearance and size of the iliac lymph nodes. Ureters not visualized, which can be considered a normal finding.

Normal renal size, architecture, echogenic appearance, cortico-medullary differentiation, which maintains a 1:3 cortex to medulla ratio, pelvis, and capsule. No infarcts, mineralization or renoliths evident. Left kidney measures 3.3 cm. Right kidney measures 3.4 cm. Normal color flow pattern evident in both kidneys.

Adrenal Glands

Normal shape, echogenic appearance, size, position, and appearance of the visible peri-adrenal vasculature. Left measures 0.26 cm in width. Right measures 0.32 cm in width.

Spleen

Normal size (0.80 cm in width) and echogenic appearance. Smooth homogenous parenchyma and regular curvilinear capsule. Normal volume of the splenic vasculature without any overt congestion or thrombosis evident. No inflammatory, neoplastic, infarction, or infiltrative changes evident.

Liver

Normal size, echogenic appearance, portal markings, and regular curvilinear capsule. No nodules or masses evident. Normal appearance of the hepatic and portal vasculature.

Gallbladder

Full containing normal anechoic bile. Normal thickness and echogenic appearance of the wall. Normal size and appearance of the cystic and common bile duct.

Gastrointestinal

Normal appearance of the stomach, duodenum, small intestine, ileo-cecal junction, and colon with no loss of layering, 1:3 muscularis to mucosa ratio, normal wall thickness and peristaltic activity, and no distension of the lumen. Large amount of chyme present within the small intestine.

Pancreas

Visible section presents normal size and echogenic appearance. Regular capsule. Normal echogenic appearance of the mesentery and fat surrounding the pancreas.



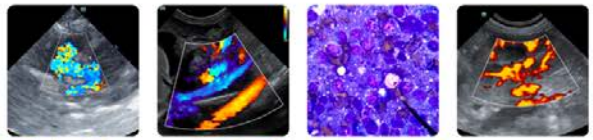

PATIENT

Free Abdomen

Golanth Muller

Normal mesenteric lymph nodes.

SPECIES

No ascites evident.

Feline

ULTRASONOGRAPHIC FINDINGS

- Normal ultrasound examination of the abdomen.

BREED

INTERPRETATION OF THE FINDINGS & FURTHER RECOMMENDATIONS

DSH

On this ultrasound, there is no obvious etiology for the presenting clinical signs. With the presenting clinical signs, and even though the GI tract appears ultrasonographically normal, an underlying enteropathy such as dietary hypersensitivity, inflammatory bowel disease, as well as exocrine pancreatic insufficiency should still be considered.

SEX

Neutered Male

Further assessment would include cobalamin, folate, and TLI assay, and endoscopy of the upper GI tract with biopsies.

AGE

14

Specific therapy would be dependent on an etiological diagnosis.

WEIGHT

6.45

Symptomatic management that could be considered would be feeding a novel protein/hypoallergenic diet, cobalamin supplementation, and if there is still not a satisfactory improvement, then a course of Prednisolone would then be indicated.

INTERPRETED BY

Remo Lobetti, BVSc,
MMedVet (Med),
PhD, Dipl. ECVIM

IMAGING PERFORMED BY

Dr. Cassidy Stone

HOSPITAL NAME

Petroglyph Animal
Hospital

REFERRING VET

Dr. Cassidy Stone

INVOICE

72971

DATE

2/13/26





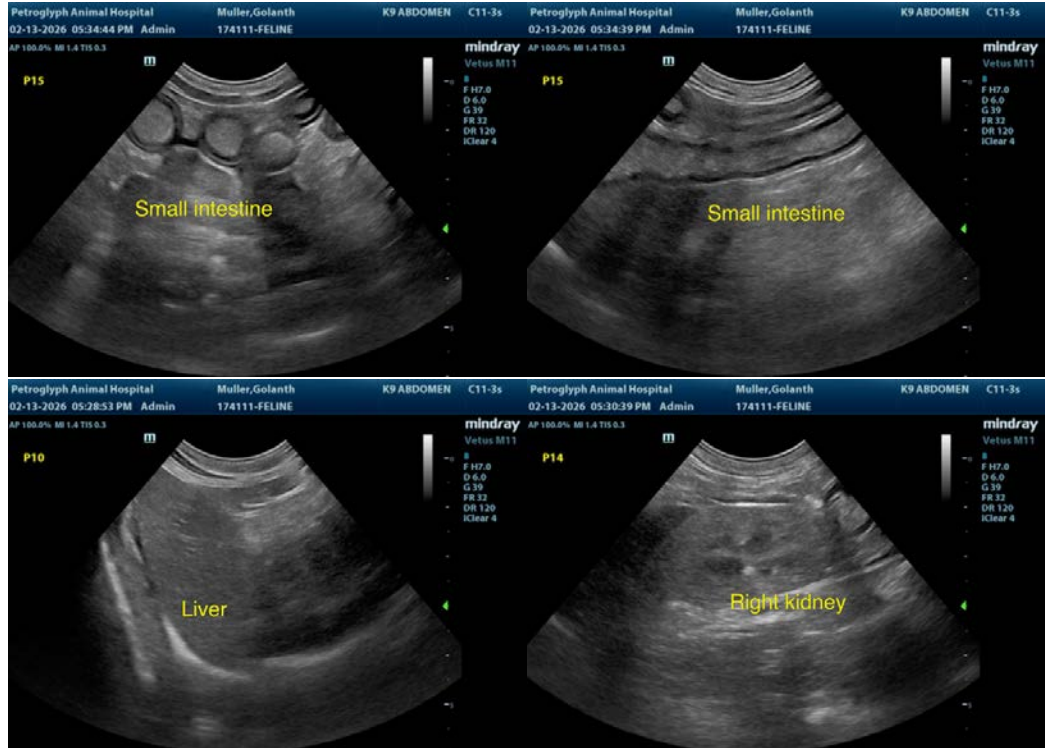

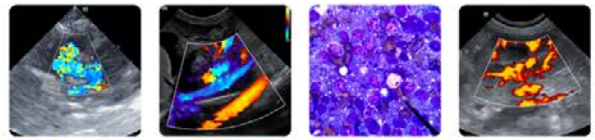

PATIENT

Golanth Muller

SPECIES

Feline

BREED

DSH

SEX

Neutered Male

AGE

14

WEIGHT

6.45

INTERPRETED BY

Remo Lobetti, BVSc,
MMedVet (Med),
PhD, Dipl. ECVIM

IMAGING PERFORMED BY

Dr. Cassidy Stone

HOSPITAL NAME

Petroglyph Animal
Hospital

REFERRING VET

Dr. Cassidy Stone

INVOICE

72971

DATE

2/13/26



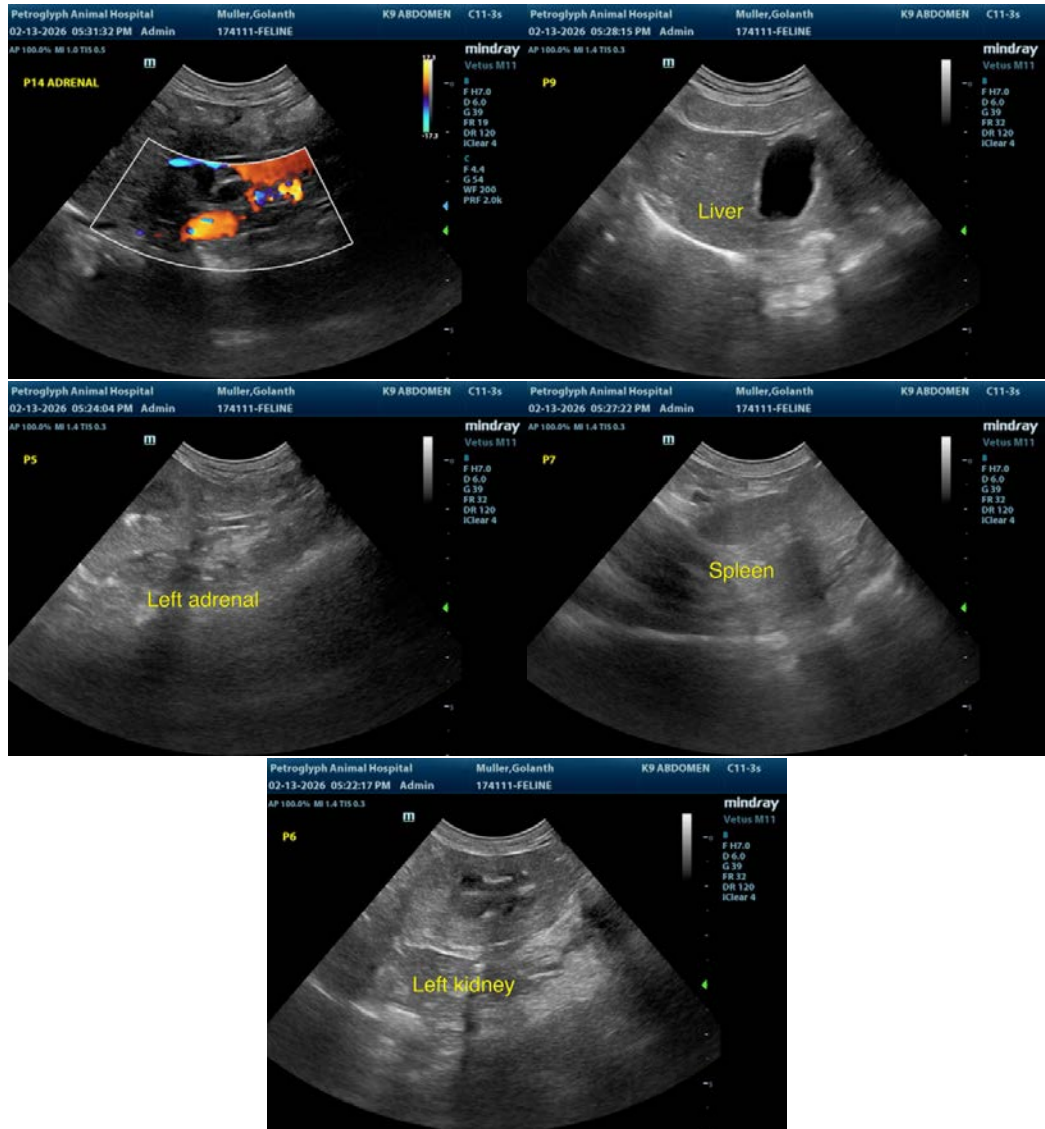

The information and recommendations provided are based on the images presented by the referring veterinarian. No evaluation can be communicated regarding pathology that was not visible in the image/video clips provided.

Thank you for this referral. If the clinical or image interpretation does not parallel your findings or if I can be of any further assistance, please contact me.

Remo Lobetti, BVSc, MMedVet (Med), PhD, Dipl. ECVIM (Internal Medicine)

info@sonopath.com