



PATIENT

Plushy Bartky

SPECIES

Canine

BREED

Chihuahua

SEX

Spayed Female

AGE

7

WEIGHT

7.5

INTERPRETED BY

Remo Lobetti, BVSc,
MMedVet (Med),
PhD, Dipl. ECVIM

IMAGING PERFORMED BY

Dr. Pascucci

HOSPITAL NAME

American Animal
Hospital

REFERRING VET

Dr. Pascucci

INVOICE

72770

DATE

12/26/25

PRESENTING CLINICAL SIGNS

Ovariectomy when she was younger. Apparently some of uterus was left behind- possible adhesions from prior c-sections? - Mucoïd vaginal discharge last few days.- r/o pyo - hx cystic calculi (eats RC SO diet but gets treats and table food). -started clavamox liquid

Abnormal PE/Chem/CBC/UA Results: ALP 226 and wnl CBC on 12/10/25

ULTRASONOGRAPHIC EXAMINATION OF THE ABDOMEN

Urinary System

Full urinary bladder with a normal thickness and smooth appearance of the wall. Normal anechoic urine with no sediment or uroliths evident.

Normal appearance of the trigone area, proximal urethra, and iliac blood vessels.

Normal appearance and size of the iliac lymph nodes. Ureters not visualized, which can be considered a normal finding.

Normal renal size, architecture, echogenic appearance, cortico-medullary differentiation, which maintains a 1:3 cortex to medulla ratio, pelvis, and capsule. No infarcts, mineralization or renoliths evident. Left kidney measures 3.2 cm. Right kidney measures 3.4 cm. Normal color flow pattern evident in both kidneys.

Reproductive System

Ovarian or uterine tissue not visualized.

Adrenal Glands

Normal shape, echogenic appearance, size, position, and appearance of the visible peri-adrenal vasculature. Left measures 0.28 cm and 0.30 cm in width. Right measures 0.29 cm in width.

Spleen

Normal size (0.90 cm in width) and echogenic appearance. Smooth homogenous parenchyma and regular curvilinear capsule. Normal volume of the splenic vasculature without any overt congestion or thrombosis evident. No inflammatory, neoplastic, infarction, or infiltrative changes evident.

Liver

Normal size, echogenic appearance, portal markings, and regular curvilinear capsule. No nodules or masses evident. Normal appearance of the hepatic and portal vasculature.

Gallbladder

Full containing a large amount of both adhered and non-adhered hyperechogenic sediment. Normal thickness and echogenic appearance of the wall. Normal size and appearance of the cystic and common bile duct.



PATIENT

Plushy Bartky

SPECIES

Canine

BREED

Chihuahua

SEX

Spayed Female

AGE

7

WEIGHT

7.5

INTERPRETED BY

Remo Lobetti, BVSc,
MMedVet (Med),
PhD, Dipl. ECVIM

IMAGING PERFORMED BY

Dr. Pascucci

HOSPITAL NAME

American Animal
Hospital

REFERRING VET

Dr. Pascucci

INVOICE

72770

DATE

12/26/25

Gastrointestinal

Normal appearance of the stomach, duodenum, small intestine, ileo-cecal junction, and colon with no loss of layering, 1:3 muscularis to mucosa ratio, normal wall thickness and peristaltic activity, and no distension of the lumen. Small amount of ingesta present within the stomach, as well as a large amount of gas.

Pancreas

Visible sections present normal size and echogenic appearance. Regular capsule. Normal echogenic appearance of the mesentery and fat surrounding the pancreas.

Free Abdomen

Normal mesenteric lymph nodes.

No ascites evident.

ULTRASONOGRAPHIC FINDINGS

- Emerging mucocele.

INTERPRETATION OF THE FINDINGS & FURTHER RECOMMENDATIONS

On this ultrasound there is no obvious etiology for the presenting clinical signs.

Initial management of the mucocele that could be considered would be the use of Ursodiol, with regular ultrasound monitoring and monitoring of liver enzyme activity.





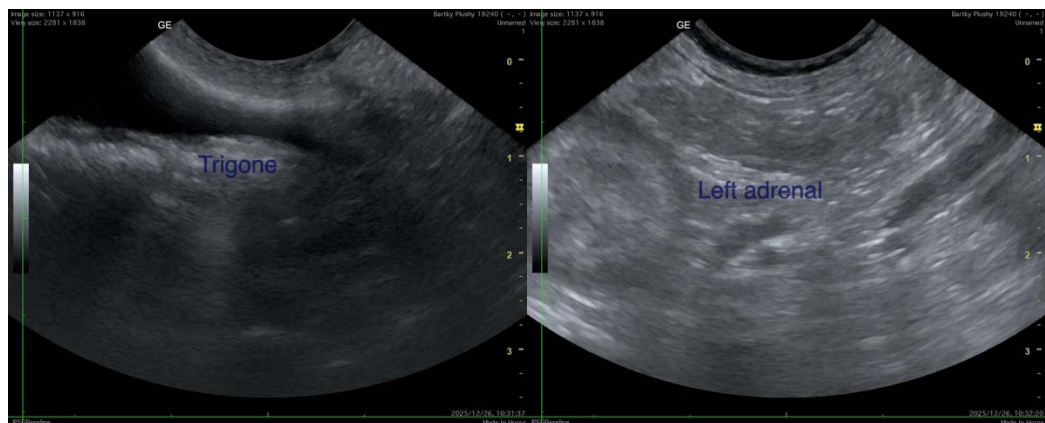

PATIENT

Plushy Bartky

SPECIES

Canine

BREED

Chihuahua

SEX

Spayed Female

AGE

7

WEIGHT

7.5

INTERPRETED BY

Remo Lobetti, BVSc,
MMedVet (Med),
PhD, Dipl. ECVIM

IMAGING PERFORMED BY

Dr. Pascucci

HOSPITAL NAME

American Animal
Hospital

REFERRING VET

Dr. Pascucci

INVOICE

72770

DATE

12/26/25





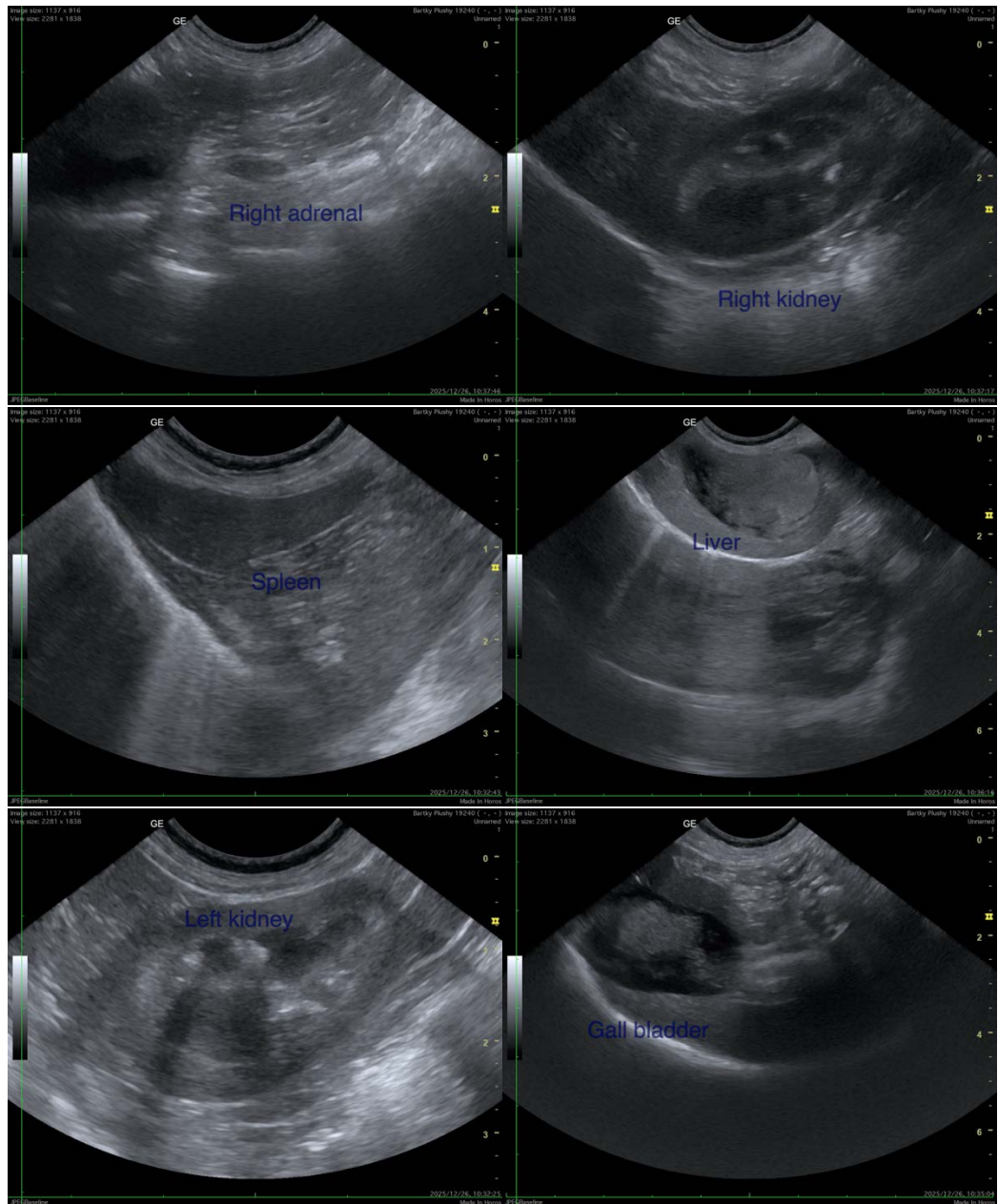

PATIENT

Plushy Bartky

SPECIES

Canine

BREED

Chihuahua

SEX

Spayed Female

AGE

7

WEIGHT

7.5

INTERPRETED BY

Remo Lobetti, BVSc,
MMedVet (Med),
PhD, Dipl. ECVIM

IMAGING PERFORMED BY

Dr. Pascucci

HOSPITAL NAME

American Animal
Hospital

REFERRING VET

Dr. Pascucci

INVOICE

72770

DATE

12/26/25



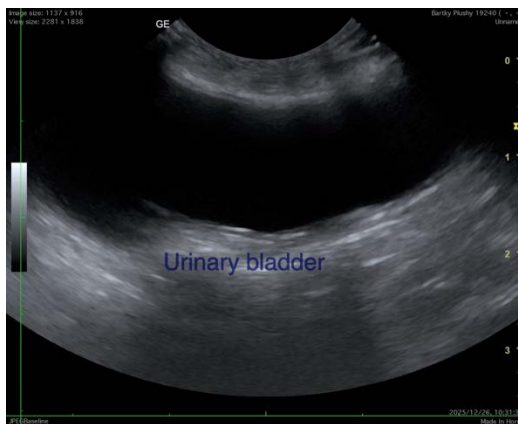

The information and recommendations provided are based on the images presented by the referring veterinarian. No evaluation can be communicated regarding pathology that was not visible in the image/video clips provided.

Thank you for this referral. If the clinical or image interpretation does not parallel your findings or if I can be of any further assistance, please contact me.

Remo Lobetti, BVSc, MMedVet (Med), PhD, Dipl. ECVIM (Internal Medicine)

info@sonopath.com