



PATIENT

Rush DeSantis

SPECIES

Feline

BREED

Domestic Shorthair

SEX

Neutered male

AGE

14 ½ years

WEIGHT

18 lbs

INTERPRETED BY

Remo Lobetti, BVSc,
MMedVet (Med),
PhD, Dipl. ECVIM

IMAGING PERFORMED BY

Dr. Tudor Suci

HOSPITAL NAME

Animal Clinic of
Queens

REFERRING VET

Dr. Mucera

INVOICE

69160

DATE

11/28/25

PRESENTING CLINICAL SIGNS

History: Anorexia for 1 week and abdominal distension.

Abnormal PE/Chem/CBC/UA Results: High BUN (65), creatinine (3.2) and SDMA (17.8). Leukocytosis (29.5), with mature neutrophilia (25,075) and monocytosis (885). Fluid analysis and cytology pending.

ULTRASONOGRAPHIC EXAMINATION OF THE ABDOMEN

Urinary System

The urinary bladder is full with a normal thickness and smooth appearance of the wall. Normal anechoic urine with no sediment or uroliths evident.

Normal appearance of the trigone area, proximal urethra, and iliac blood vessels.

Normal appearance and size of the iliac lymph nodes. Ureters not visualized, which can be considered a normal finding.

Normal renal size (left measured 4.1 cm, right measured 4.2 cm), increased echogenic appearance, some loss of cortico-medullary differentiation, and normal pelvis and capsule. No infarcts, mineralization or renoliths evident.

Adrenal Glands

The adrenal glands were not visualized.

Spleen

Normal size and echogenic appearance. Smooth homogenous parenchyma and regular curvilinear capsule. Normal volume of the splenic vasculature without any overt congestion or thrombosis evident. No inflammatory, neoplastic, infarction, or infiltrative changes evident. The spleen measured 0.9 cm in width.

Liver

Normal size, echogenic appearance, portal markings, and regular curvilinear capsule. A focal, mottled echogenic, non-vascularized mass in the cranial aspect of the left lobe measuring 1.4 x 1.7 cm in size. No nodules or additional masses evident. Normal appearance of the hepatic and portal vasculature.

Gallbladder

The gallbladder is full containing normal anechoic bile. Normal thickness and echogenic appearance of the wall. Normal size and appearance of the cystic and common bile duct.



PATIENT

Rush DeSantis

SPECIES

Feline

BREED

Domestic Shorthair

SEX

Neutered male

AGE

14 ½ years

WEIGHT

18 lbs

INTERPRETED BY

Remo Lobetti, BVSc,
MMedVet (Med),
PhD, Dipl. ECVIM

IMAGING PERFORMED BY

Dr. Tudor Suci

HOSPITAL NAME

Animal Clinic of
Queens

REFERRING VET

Dr. Mucera

INVOICE

69160

DATE

11/28/25

Gastrointestinal

Normal appearance of the stomach, duodenum, small intestine, ileo-cecal junction, and colon with no loss of layering, 1:3 muscularis to mucosa ratio, normal wall thickness and peristaltic activity, and no distension of the lumen.

Pancreas

The pancreas was poorly visualized, but the visible sections of the pancreas are of normal size and echogenic appearance with a regular capsule. Normal echogenic appearance of the mesentery and fat surrounding the pancreas.

Free Abdomen

Normal mesenteric lymph nodes.

A moderate amount of cellular ascites is present.

Nodular and hyperechogenic appearance of the mesentery.

ULTRASONOGRAPHIC FINDINGS

- Hepatic mass.
- Renal disease.
- Nodular mesentery.
- Ascites.

INTERPRETATION OF THE FINDINGS & FURTHER RECOMMENDATIONS

Etiologies for the hepatic mass would be organized hematoma, granuloma or abscess with neoplasia an important differential diagnosis.

The appearance of the kidneys is consistent with chronic kidney disease.

Etiologies for the hyperechogenic and nodular mesentery would be sterile peritonitis, bacterial peritonitis and abdominal carcinomatosis.

The ascites can be ascribed as secondary to the mesentery inflammation.

Further assessment would be analysis of the ascitic fluid and FNA cytology of the mesentery.

Specific therapy would be dependent on an etiological diagnosis.



PATIENT

Rush DeSantis

SPECIES

Feline

BREED

Domestic Shorthair

SEX

Neutered male

AGE

14 ½ years

WEIGHT

18 lbs

INTERPRETED BY

Remo Lobetti, BVSc,
MMedVet (Med),
PhD, Dipl. ECVIM

IMAGING PERFORMED BY

Dr. Tudor Suci

HOSPITAL NAME

Animal Clinic of
Queens

REFERRING VET

Dr. Mucera

INVOICE

69160

DATE

11/28/25





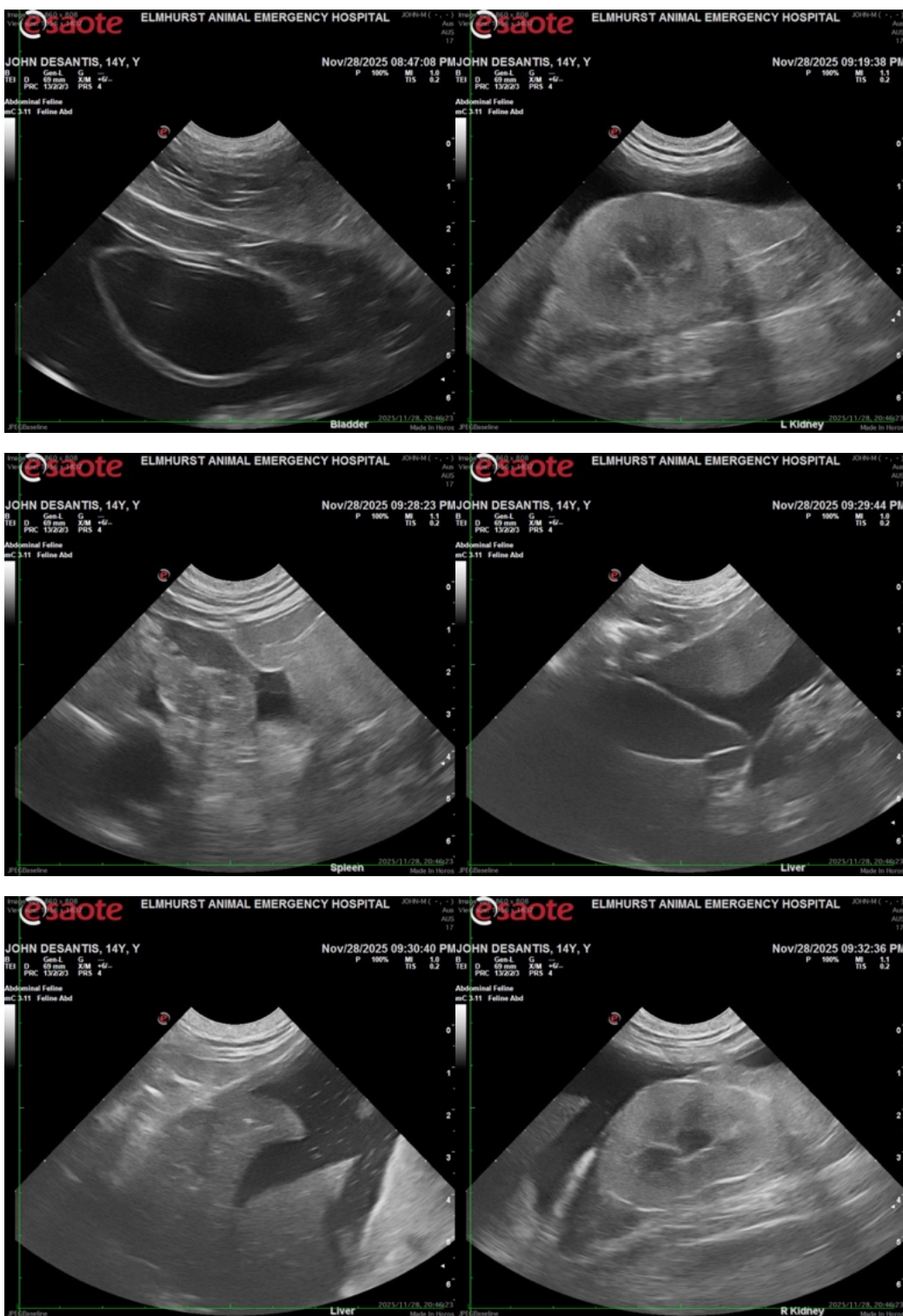

PATIENT

Rush DeSantis

SPECIES

Feline

BREED

Domestic Shorthair

SEX

Neutered male

AGE

14 ½ years

WEIGHT

18 lbs

INTERPRETED BY

Remo Lobetti, BVSc,
MMedVet (Med),
PhD, Dipl. ECVIM

IMAGING PERFORMED BY

Dr. Tudor Suciuc

HOSPITAL NAME

Animal Clinic of
Queens

REFERRING VET

Dr. Mucera

INVOICE

69160

DATE

11/28/25



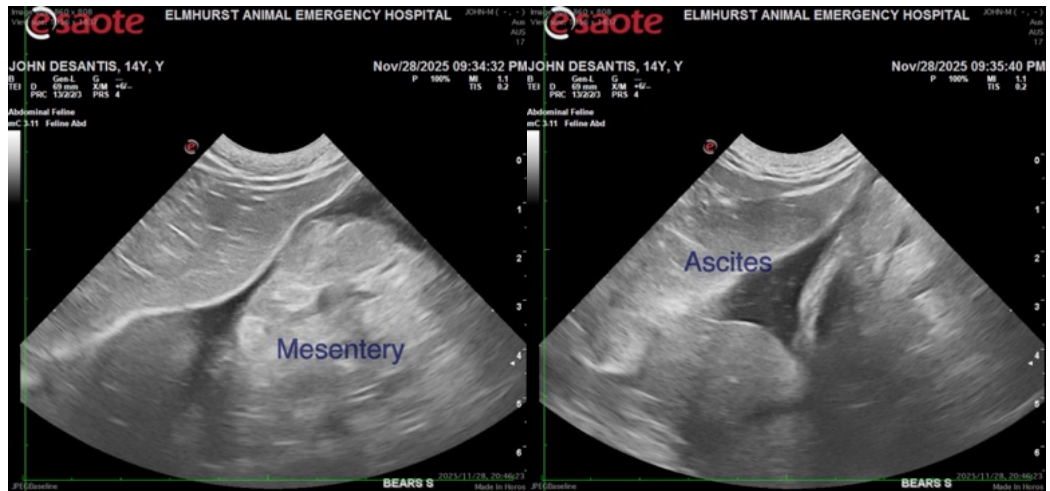

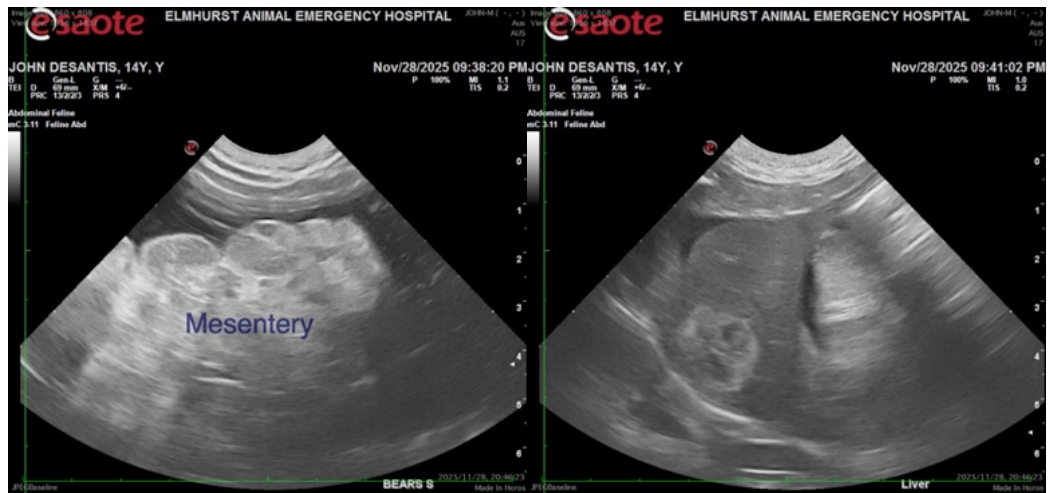

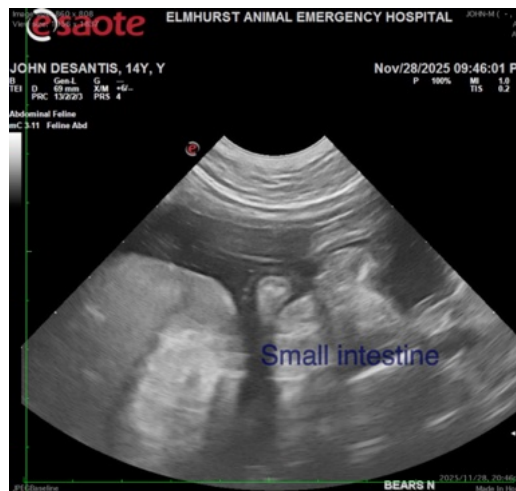

The information and recommendations provided are based on the images presented by the referring veterinarian/sonographer. No evaluation can be communicated regarding pathology



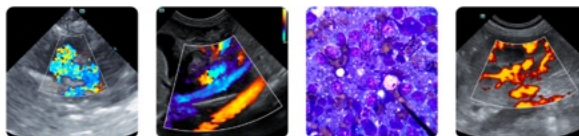

PATIENT

Rush DeSantis

SPECIES

Feline

BREED

Domestic Shorthair

SEX

Neutered male

AGE

14 ½ years

WEIGHT

18 lbs

INTERPRETED BY

Remo Lobetti, BVSc,
MMedVet (Med),
PhD, Dipl. ECVIM

IMAGING PERFORMED BY

Dr. Tudor Suci

HOSPITAL NAME

Animal Clinic of
Queens

REFERRING VET

Dr. Mucera

INVOICE

69160

DATE

11/28/25

that was not visible in the image/video clips provided.

Thank you for this referral. If the clinical or image interpretation does not parallel your findings or if I can be of any further assistance please contact me.

Remo Lobetti, BVSc, MMedVet (Med), PhD, Dipl. ECVIM (Internal Medicine)

info@sonopath.com