



## PATIENT

Inara Hill

## SPECIES

Feline

## BREED

American Shorthair

## SEX

Spayed female

## AGE

13 years

## WEIGHT

7.92 lbs

## INTERPRETED BY

Remo Lobetti, BVSc,  
MMedVet (Med),  
PhD, Dipl. ECVIM

## IMAGING PERFORMED BY

Dr. Leanna Boyd

## HOSPITAL NAME

Oakridge VC

## REFERRING VET

Dr. Boyd

## INVOICE

69134

## DATE

11/26/25

## PRESENTING CLINICAL SIGNS

History: Patient presented for vomiting and not being able to hold food down for the last 2 days but did eat this morning and was able to hold it down. Some weight loss. Currently taking methimazole for hyperthyroidism. No known foreign body ingestion, new foods or plants. R/O: obstruction vs gastroenteritis vs IBD vs GI neoplasia

## ULTRASONOGRAPHIC EXAMINATION OF THE ABDOMEN

### *Urinary System*

The urinary bladder is full with a normal thickness and smooth appearance of the wall. Normal anechoic urine with no sediment or uroliths evident.

Normal appearance of the trigone area, proximal urethra, and iliac blood vessels.

Normal appearance and size of the iliac lymph nodes. Ureters not visualized, which can be considered a normal finding.

Normal renal size (left measured 3.1 cm, right measured 3.4 cm), architecture, echogenic appearance, cortico-medullary differentiation, which maintains a 1:3 cortex to medulla ratio, pelvis, and capsule. No infarcts, mineralization or renoliths evident. Normal color flow pattern is evident in both kidneys.

### *Adrenal Glands*

Normal shape, echogenic appearance, size, position, and appearance of the visible peri-adrenal vasculature. Left adrenal gland measured 0.27 cm in width. The right adrenal gland measured 0.98 cm in length x 0.45 cm in width.

### *Spleen*

Normal size and echogenic appearance. Smooth homogenous parenchyma and regular curvilinear capsule. Normal volume of the splenic vasculature without any overt congestion or thrombosis evident. No inflammatory, neoplastic, infarction, or infiltrative changes evident. The spleen measured 1.0 cm in width. An incidental myelolipoma is present.

### *Liver*

Normal size, echogenic appearance, portal markings, and regular curvilinear capsule. No nodules or masses evident. Normal appearance of the hepatic and portal vasculature.

### *Gallbladder*

The gallbladder is small containing normal anechoic bile. Normal thickness and echogenic appearance of the wall. Normal size and appearance of the cystic and common bile duct.



**PATIENT**

Inara Hill

**SPECIES**

Feline

**BREED**

American Shorthair

**SEX**

Spayed female

**AGE**

13 years

**WEIGHT**

7.92 lbs

**INTERPRETED BY**

Remo Lobetti, BVSc,  
MMedVet (Med),  
PhD, Dipl. ECVIM

**IMAGING PERFORMED BY**

Dr. Leanna Boyd

**HOSPITAL NAME**

Oakridge VC

**REFERRING VET**

Dr. Boyd

**INVOICE**

69134

**DATE**

11/26/25

**Gastrointestinal**

Normal appearance of the stomach, duodenum, small intestine, ileo-cecal junction, and colon with no loss of layering, 1:3 muscularis to mucosa ratio, normal wall thickness and peristaltic activity, and no distension of the lumen. A moderate amount of ingesta is noted within the stomach. Chyme is present within the proximal small intestine. This is compatible with a recent meal.

**Pancreas**

The visible sections of the pancreas are of normal size and echogenic appearance with a regular capsule. Normal echogenic appearance of the mesentery and fat surrounding the pancreas.

**Free Abdomen**

Normal mesenteric lymph nodes.  
No ascites evident.

**ULTRASONOGRAPHIC FINDINGS**

- Normal ultrasound examination of the abdomen.

**INTERPRETATION OF THE FINDINGS & FURTHER RECOMMENDATIONS**

The most likely diagnosis for the presenting clinical signs would be acute gastritis such as dietary indiscretion, toxins and viral.





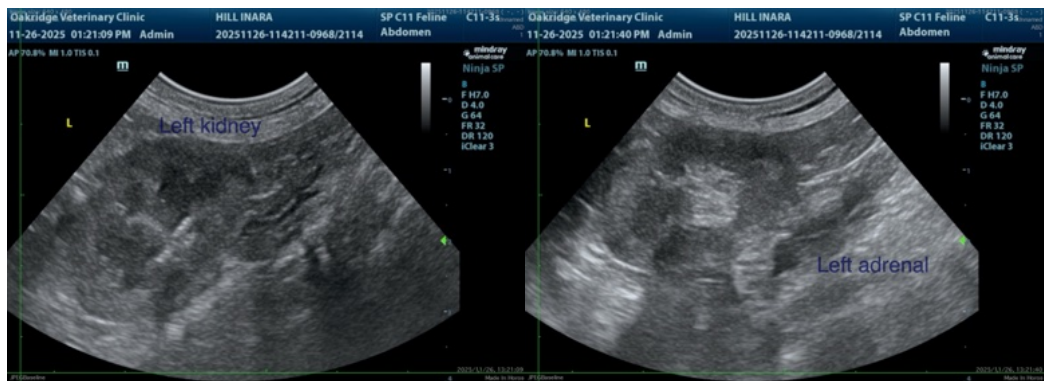

**PATIENT**

Inara Hill

**SPECIES**

Feline

**BREED**

American Shorthair

**SEX**

Spayed female

**AGE**

13 years

**WEIGHT**

7.92 lbs

**INTERPRETED BY**

Remo Lobetti, BVSc,  
MMedVet (Med),  
PhD, Dipl. ECVIM

**IMAGING PERFORMED BY**

Dr. Leanna Boyd

**HOSPITAL NAME**

Oakridge VC

**REFERRING VET**

Dr. Boyd

**INVOICE**

69134

**DATE**

11/26/25





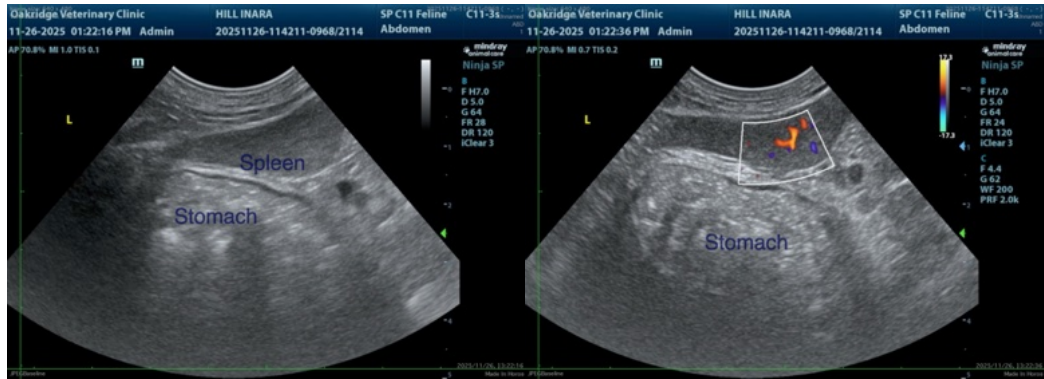

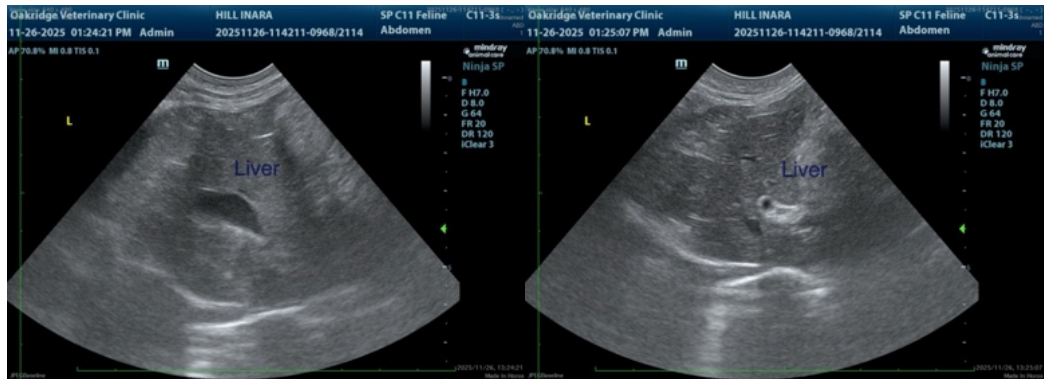

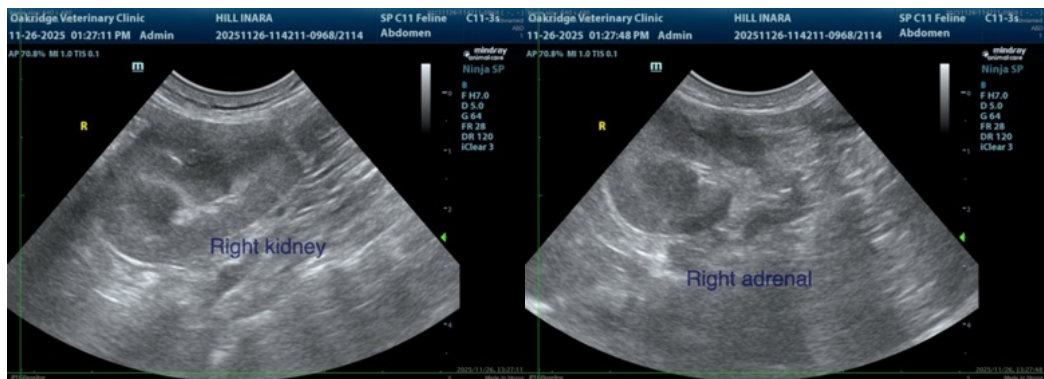

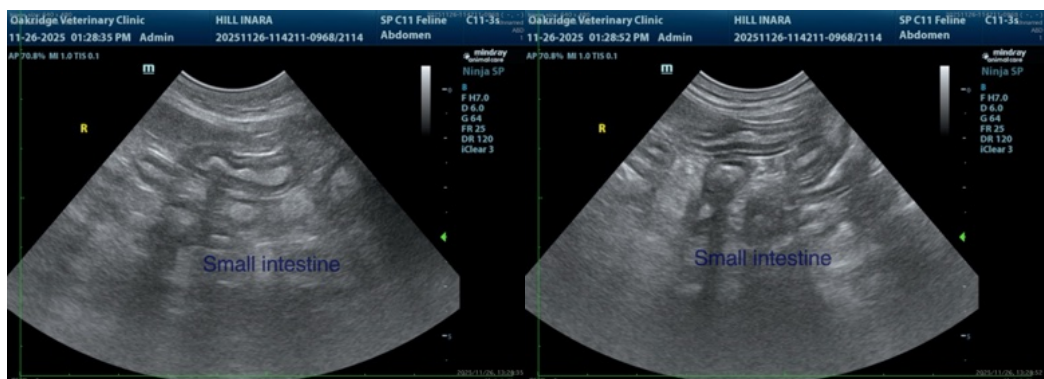

## PATIENT

Inara Hill

## SPECIES

Feline

## BREED

American Shorthair

## SEX

Spayed female

## AGE

13 years

## WEIGHT

7.92 lbs

## INTERPRETED BY

Remo Lobetti, BVSc,  
MMedVet (Med),  
PhD, Dipl. ECVIM

## IMAGING PERFORMED BY

Dr. Leanna Boyd

## HOSPITAL NAME

Oakridge VC

## REFERRING VET

Dr. Boyd

## INVOICE

69134

## DATE

11/26/25

The information and recommendations provided are based on the images presented by the referring veterinarian/sonographer. No evaluation can be communicated regarding pathology that was not visible in the image/video clips provided.

Thank you for this referral. If the clinical or image interpretation does not parallel your findings or if I can be of any further assistance please contact me.

Remo Lobetti, BVSc, MMedVet (Med), PhD, Dipl. ECVIM (Internal Medicine)

[info@sonopath.com](mailto:info@sonopath.com)