



PATIENT

Rhodie Van Schoor

SPECIES

Canine

BREED

Rhodesian Ridgeback

SEX

MN

AGE

6

WEIGHT

132

INTERPRETED BY

Remo Lobetti, BVSc,
MMedVet (Med),
PhD, Dipl. ECVIM

IMAGING PERFORMED BY

Dr. Michele
Pfannenstiel

HOSPITAL NAME

Mill Brook Animal
Clinic - VBF

REFERRING VET

Dr. Michele
Pfannenstiel

INVOICE

11217

DATE

1/30/2026

PRESENTING CLINICAL SIGNS

- Hx of heart murmur; anaphylaxis of unknown origin; hx of incompletely excised Soft tissue sarcoma and needs multiple masses removed. Hypothyroid, getting better controlled and has lost 8kg since starting weight management and has 15 to go

Abnormal PE/Chem/CBC/UA Results: Low liver enzymes; UTI (resolved); heart murmur.

ULTRASONOGRAPHIC EXAMINATION OF THE ABDOMEN

Urinary System

Full urinary bladder with a normal thickness and smooth appearance of the wall. Normal anechoic urine with no sediment or uroliths evident.

Normal appearance of the trigone area, proximal urethra, and iliac blood vessels.

Normal appearance and size of the iliac lymph nodes. Ureters not visualized, which can be considered a normal finding.

Normal renal size, architecture, echogenic appearance, cortico-medullary differentiation, which maintains a 1:3 cortex to medulla ratio, pelvis, and capsule. No infarcts, mineralization or renoliths evident. Left kidney measures 6.6 cm, and the right kidney measures 7.0 cm.

Reproductive System

Small, hypoechogenic prostate.

Adrenal Glands

The adrenal glands were not visualized.

Spleen

Normal size and echogenic appearance. Smooth homogenous parenchyma and regular curvilinear capsule. Normal volume of the splenic vasculature without any overt congestion or thrombosis evident. No inflammatory, neoplastic, infarction, or infiltrative changes evident. The spleen measures 2.5 cm in width.

Liver

Normal size, echogenic appearance, portal markings, and regular curvilinear capsule. No nodules or masses evident. Normal appearance of the hepatic and portal vasculature.

Gallbladder

Small containing normal anechoic bile. Normal thickness and echogenic appearance of the wall. Normal size and appearance of the cystic and common bile duct.

Gastrointestinal



PATIENT

Rhodie Van Schoor

SPECIES

Canine

BREED

Rhodesian Ridgeback

SEX

MN

AGE

6

WEIGHT

132

INTERPRETED BY

Remo Lobetti, BVSc,
MMedVet (Med),
PhD, Dipl. ECVIM

IMAGING PERFORMED BY

Dr. Michele
Pffannenstiel

HOSPITAL NAME

Mill Brook Animal
Clinic - VBF

REFERRING VET

Dr. Michele
Pffannenstiel

INVOICE

11217

DATE

1/30/2026

Normal appearance of the stomach, duodenum, small intestine, ileo-cecal junction, and colon with no loss of layering, 1:3 muscularis to mucosa ratio, normal wall thickness and peristaltic activity, and no distension of the lumen.

Pancreas

The pancreas was poorly visualized but visualized sections were normal in size and echogenic appearance. Regular capsule. Normal echogenic appearance of the mesentery and fat surrounding the pancreas.

Free Abdomen

Normal mesenteric lymph nodes.

No ascites evident.

ULTRASONOGRAPHIC FINDINGS

- Normal ultrasound examination of the abdomen.

INTERPRETATION OF THE FINDINGS & FURTHER RECOMMENDATIONS

On this ultrasound, there is no obvious evidence of metastatic neoplastic disease.





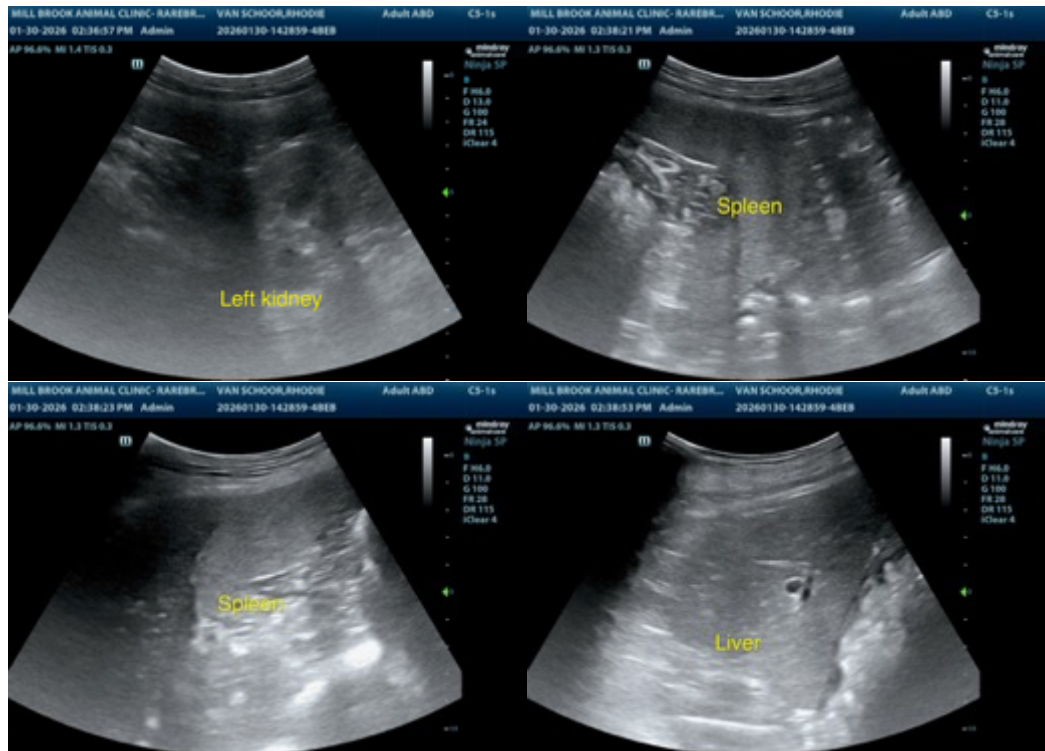

PATIENT

Rhodie Van Schoor

SPECIES

Canine

BREED

Rhodesian Ridgeback

SEX

MN

AGE

6

WEIGHT

132

INTERPRETED BY

Remo Lobetti, BVSc,
MMedVet (Med),
PhD, Dipl. ECVIM

IMAGING PERFORMED BY

Dr. Michele
Pfannenstiel

HOSPITAL NAME

Mill Brook Animal
Clinic - VBF

REFERRING VET

Dr. Michele
Pfannenstiel

INVOICE

11217

DATE

1/30/2026



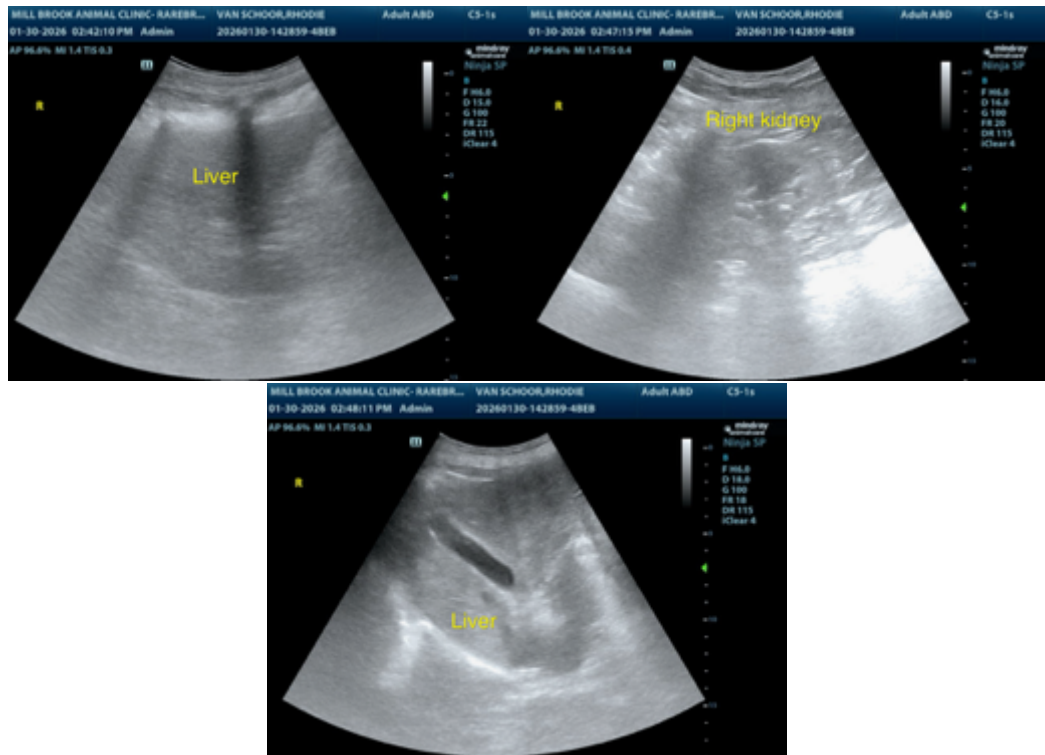

The information and recommendations provided are based on the images presented by the referring veterinarian. No evaluation can be communicated regarding pathology that was not visible in the image/video clips provided.

Thank you for this referral. If the clinical or image interpretation does not parallel your findings or if I can be of any further assistance, please contact me.

Remo Lobetti, BVSc, MMedVet (Med), PhD, Dipl. ECVIM (Internal Medicine)

info@sonopath.com