



PATIENT PRESENTING CLINICAL SIGNS

Tater Swift Sarcoma right elbow, met check
 Abnormal PE/Chem/CBC/UA Results: cbc chem ua TT4 all normal abnormal proBNP

SPECIES RADIOGRAPHIC STUDY OF THE THORAX & ABDOMEN

Canine Right/left lateral and ventrodorsal views of the thorax and abdomen totaling 6 images available for review.

BREED RADIOGRAPHIC FINDINGS

Doberman **Thorax**

SEX
 FS The degree of pulmonary inflation is moderate. A mild generalized bronchointerstitial lung pattern is seen and considered within age related normal limits. There are multiple age related incidental pulmonary osteomas. No evidence of interstitial pulmonary nodules or masses is seen. Note the presence of partial atelectasis of the right lung likely due to prior positioning of the patient in right lateral recumbency.

AGE
 9 Years Course and width of the trachea are considered within normal limits.

No evidence of mediastinal widening is noted.

The cardiac silhouette presents within normal limits. The vertebral heart score is 10.5.

INTERPRETED BY

Nele Eley, DVM
 Dr. med. Vet. DipECVDI

Multiple bridging spondyloses are seen within the cranial and caudal thoracic spine. Spondylotic changes are also noted in the thoracolumbar junction area and between L2 and L3.

Abdomen

HOSPITAL NAME

Northshore
 Veterinary Hospital

No abnormalities of the extraabdominal soft tissues are noted. The abdominal wall is smooth and thin.

The serosal detail is maintained throughout the peritoneal and retroperitoneal space.

The liver is appropriate in position, size and presents uniform opacity.

REFERRING VET

Brita Kiffney

The splenic head is in the anticipated position and within normal limits for size and opacity. The splenic body and tail are considered normal for position, size, shape and opacity.

INVOICE

53736

Both kidneys are seen and present with normal size, shape, delineation and opacity. The urinary bladder is in its anticipated position. No radiopaque calculi are noted throughout the upper and lower urinary tract.

Mild gastric aerophagia is noted.

DATE

8-25-22

The small intestinal loops are of even diameter and non-dilated, a small amount of gas is seen within the small intestinal loops and considered within normal limits.

The colon is seen in the expected position and presents with appropriate content.



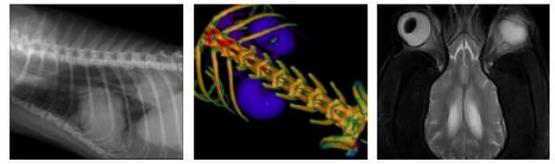

PATIENT

Tater Swift

SPECIES

Canine

BREED

Doberman

SEX

FS

AGE

9 Years

INTERPRETED BY

Nele Eley, DVM
Dr. med. Vet. DipECVDI

HOSPITAL NAME

Northshore
Veterinary Hospital

REFERRING VET

Brita Kiffney

INVOICE

53736

DATE

8-25-22

RADIOGRAPHIC DIAGNOSIS

- Partial lobar atelectasis of the right lung.
- No evidence of pulmonary metastatic disease.
- No evidence of abdominal organomegaly or mass effects.
- Multiple spondyloses.

INTERPRETATION OF THE FINDINGS & FURTHER RECOMMENDATIONS

The radiographic study reveals no evidence of pulmonary nodules or masses. The findings of the lung are considered within age related normal limits. The radiographic presentation of the cardiac silhouette is within normal limits. It has to be noted though that earlier stages of dilated cardiomyopathy, which the Doberman Pinscher is predisposed for, are typically radiographically occult and correlation with the clinical auscultation and pulse palpation is recommended. A presurgical cardiac echo could be considered in case of any abnormalities.



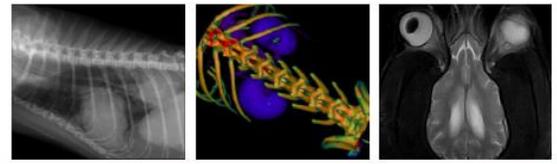

PATIENT

Tater Swift

SPECIES

Canine

BREED

Doberman

SEX

FS

AGE

9 Years

INTERPRETED BY

Nele Eley, DVM
Dr. med. Vet. DipECVDI

HOSPITAL NAME

Northshore
Veterinary Hospital

REFERRING VET

Brita Kiffney

INVOICE

53736

DATE

8-25-22



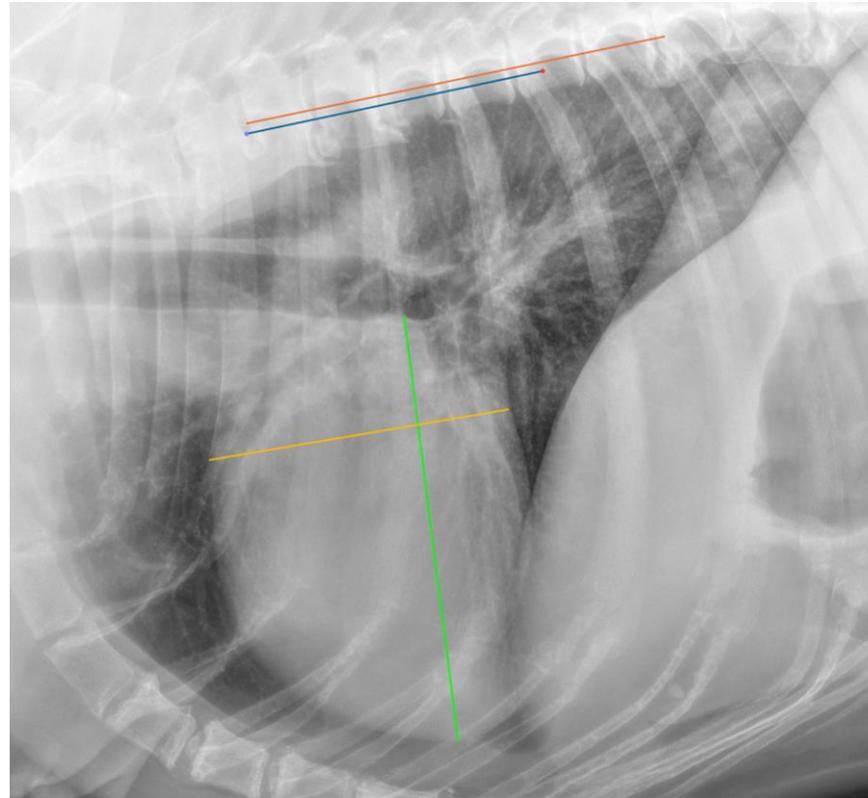

The information and recommendations provided are based on the images presented by the referring veterinarian/sonographer. No evaluation can be communicated regarding pathology that was not visible in the image/video clips provided.

Thank you for this referral. If the clinical or image interpretation does not parallel your findings or if I can be of any further assistance please contact me.

Nele Eley, DVM, Dr. med. vet., DipECVDI
European Specialist in Veterinary Diagnostic Imaging, Cert. Radiology,
Senior lecturer University of Giessen, Germany, Veterinary Faculty, Department of Radiology
Nele.Eley@sonopath.com