

**PATIENT**

Pip Flitner

PRESENTING CLINICAL SIGNS

~2 week history of intermittent lameness on LF leg. No known injury or trauma. No lameness noted during PE. No pain on palpation or changes to ROM in shoulder, elbow, carpal jt, or digits. Concern for periosteal reaction along radius/ulna Left>Right.
Abnormal PE/Chem/CBC/UA Results: Not obtained.

SPECIES

K9

RADIOGRAPHIC STUDY OF THE ELBOWS

Mediolateral and craniocaudal views of both elbows totaling 4 images available for review.

BREED

Rottweiler

RADIOGRAPHIC FINDINGS

Decreased opacity and blunted contour of the medial coronoid process of the left elbow is seen. There is extensive subtrochlear notch sclerosis of the ulna and periarticular bone remodeling.

SEX

FS

Similar changes are noted in the right elbow. They are, however, milder in degree. There is mild cranial contour blurring and subtrochlear notch sclerosis of the ulnar in the right elbow.

AGE

1

The irregular contour of the caudal cortex of the radius and cranial cortex of the ulna coincides with the anatomic position of the interosseous membrane and represents normal anatomy.

RADIOGRAPHIC DIAGNOSIS

- Bilateral medial coronoid pathology with early degenerative joint disease of the elbows – left more than right.

INTERPRETED BY

Nele Eley, DVM
Dr. med. Vet. DipECVDI

INTERPRETATION OF THE FINDINGS & FURTHER RECOMMENDATIONS

The radiographic study reveals medial coronoid pathology in both elbows. The findings are more pronounced in the left elbow and likely explain the patient's clinical signs. Consider arthroscopic revision of the elbows preceded by CT.

HOSPITAL NAME

East Bend Animal
Hospital

REFERRING VET

Dr. Dalton Webb

INVOICE

53232

DATE

8-2-22



PATIENT

Pip Flitner

SPECIES

K9

BREED

Rottweiler

SEX

FS

AGE

1

INTERPRETED BY

Nele Eley, DVM
Dr. med. Vet. DipECVDI

HOSPITAL NAME

East Bend Animal
Hospital

REFERRING VET

Dr. Dalton Webb

INVOICE

53232

DATE

8-2-22



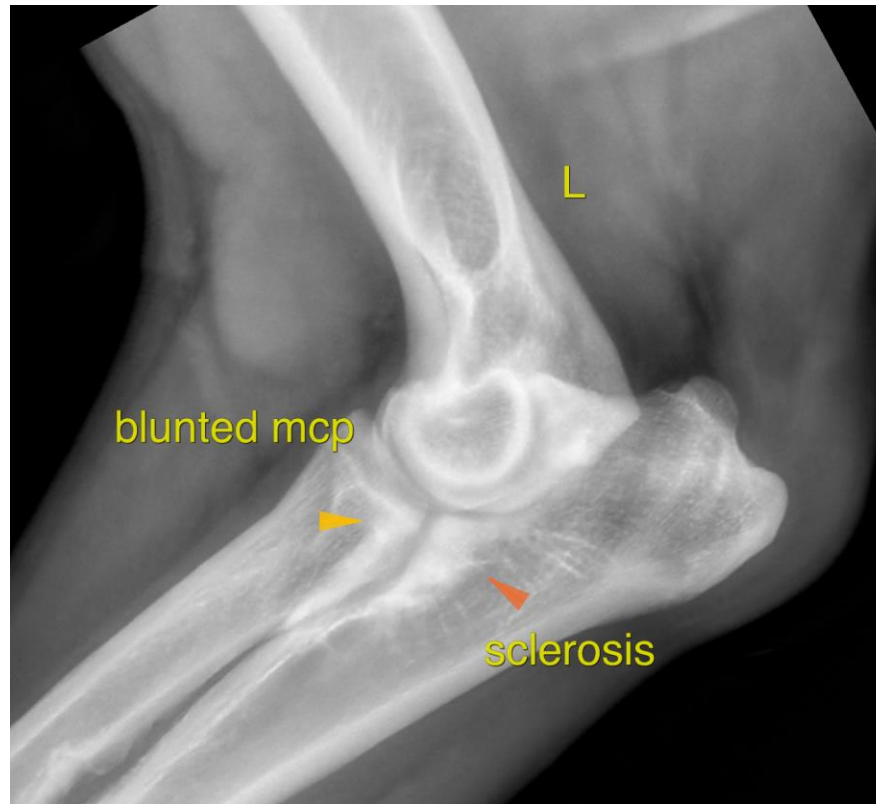

The information and recommendations provided are based on the images presented by the referring veterinarian/sonographer. No evaluation can be communicated regarding pathology that was not visible in the image/video clips provided.

Thank you for this referral. If the clinical or image interpretation does not parallel your findings or if I can be of any further assistance please contact me.

Nele Eley, DVM, Dr. med. vet., DipECVDI
European Specialist in Veterinary Diagnostic Imaging, Cert. Radiology,
Senior lecturer University of Giessen, Germany, Veterinary Faculty, Department of Radiology
Nele.Eley@sonopath.com