



PATIENT

Cisco Hill

PRESENTING CLINICAL SIGNS

fr painful, trouble walking, diarrhea, diarrhea getting worse since elevated ALT, RH lifting k, yelping since august 2nd. 1st time is normal in the morning and then gets progressively worse, straining to have BM at times, irritated back end from them cleaning, drinking fine, decreased appetite,

SPECIES

Canine

RADIOGRAPHIC STUDY OF THE THORAX & ABDOMEN

Right/left lateral and ventrodorsal views of the thorax and abdomen each totaling 6 images available for review.

BREED

Vizsla

RADIOGRAPHIC FINDINGS

Thorax

SEX

The surrounding bony structures are within normal limits.

Male

The heart is of normal size and shape and there is no evidence of cardiac chamber or vascular enlargement. The pulmonary vasculature is within normal limits.

AGE

12

A small extra pleural sign is seen level with the second and third sternbrae in the position of the sternal lymph nodes.

INTERPRETED BY

Nele Eley, DVM
Dr. med. Vet. DipECVDI

The trachea is normal in diameter and presents the anticipated course. The luminal outline of the trachea is smooth.

The bronchial tree presents with thin walls and tapers uniformly towards the periphery as expected.

HOSPITAL NAME

Rockaway Animal
Hospital

The lung parenchyma presents the expected architecture and opacity. The intrapulmonary vascular branching is seen up to the third order lung vessels.

The diaphragm is well delineated with even surface and the expected mild cranial bulging of the diaphragmatic cupola.

REFERRING VET

Dr. Maniar

Abdomen

Moderate degenerative lumbosacral stenosis with narrowed intervertebral disc space, vertebral end plate sclerosis, and spondylosis deformans is seen.

INVOICE

46996

A mass effect is seen in the caudal abdomen level with the urinary bladder and cranial of it. The descending colon appears to be compressed level with the urinary bladder neck. The urinary bladder neck cannot be clearly delineated.

Reduced serosal detail is seen in the caudal abdomen and blends into the center of the abdominal cavity.

DATE

8-17-21

There also appears to be potential for sublumbar lymphadenomegaly.

**PATIENT**

Cisco Hill

RADIOGRAPHIC DIAGNOSIS

- Caudal abdominal mass effects in the position of and cranial of the urinary bladder.
- Potential for sublumbar lymphadenomegaly.
- Presumed regional peritonitis versus regional peritoneal effusion.
- Moderate degenerative lumbosacral stenosis.
- Mild sternal lymphadenomegaly.

SPECIES

Canine

INTERPRETATION OF THE FINDINGS & FURTHER RECOMMENDATIONS**BREED**

Vizsla

The main finding appears to be the presence of soft tissue opaque mass effects in the caudal and ventral abdomen coinciding with the position of the urinary bladder and prostate as well as cranial of it. Primary differential diagnoses in a non-neutered male are prostatitis, prostatic cyst, prostatic abscesses, and neoplasia. Other mesenteric mass cannot be ruled out entirely. For the mass effect in the cranial position, however, this appears less likely. The potential for sublumbar lymphadenomegaly should be considered. Consider further definition by means of ultrasound as well as retrograde catheterization and full urinalysis as well as eventual sampling of the prostate and sublumbar lymph nodes.

SEX

Male

The sternal lymphadenomegaly may well be secondary to the abdominal pathology since the sternal lymph nodes drain part of the abdomen.

AGE

12

INTERPRETED BY

Nele Eley, DVM
Dr. med. Vet. DipECVDI

HOSPITAL NAME

Rockaway Animal
Hospital

REFERRING VET

Dr. Maniar

INVOICE

46996

DATE

8-17-21



PATIENT

Cisco Hill

SPECIES

Canine

BREED

Vizsla

SEX

Male

AGE

12



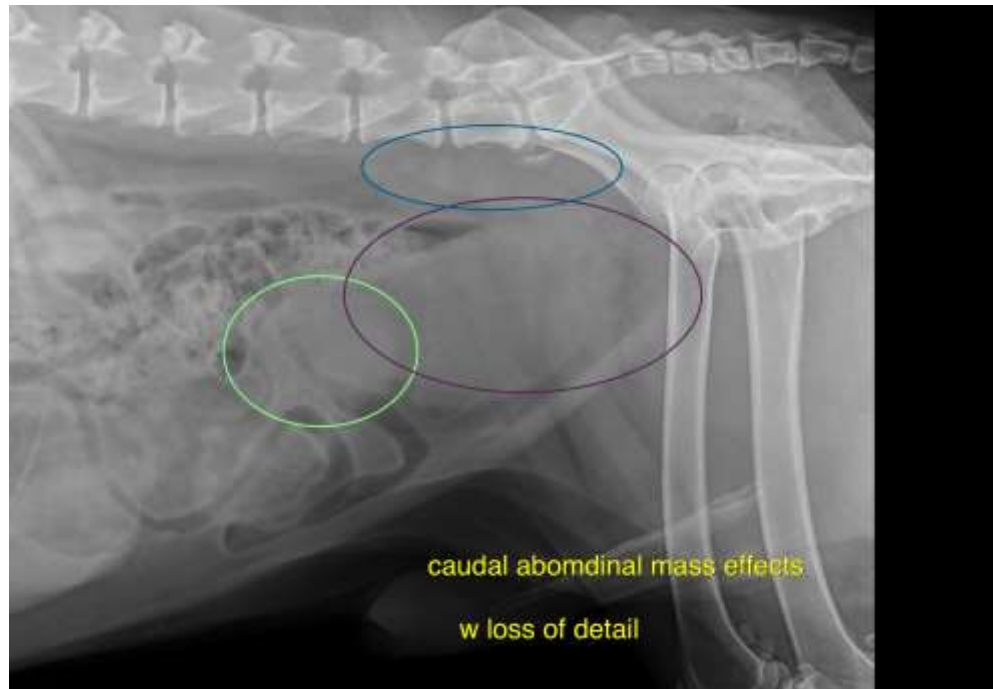

INTERPRETED BY

Nele Eley, DVM
Dr. med. Vet. DipECVDI

The information and recommendations provided are based on the images presented by the referring veterinarian. No evaluation can be communicated regarding pathology that was not visible in the image/video clips provided.

Thank you for this referral. If the clinical or image interpretation does not parallel your findings or if I can be of any further assistance please contact me.

HOSPITAL NAME

Rockaway Animal
Hospital

Nele Eley, DVM, Dr. med. vet., DipECVDI
European Specialist in Veterinary Diagnostic Imaging, Cert. Radiology,
Senior lecturer University of Giessen, Germany, Veterinary Faculty, Department of Radiology
Nele.Eley@sonopath.com

REFERRING VET

Dr. Maniar

INVOICE

46996

DATE

8-17-21