



**PATIENT PRESENTING CLINICAL SIGNS**

Brady Ibarra vomiting for 1 week, foam/bile no diarrhea no c/s P seems to be a little more lethargic P is eating but vomits afterwards O's did cut the grass recently in the backyard son's grandmother does feed bread to the P but P has not had it recently P also seems irritated, will go to chew on legs, run around like something is bothering the P O originally was here for DHPP vax

**SPECIES**

Canine

**RADIOGRAPHIC STUDY OF THE THORAX & ABDOMEN**

Right/left lateral and ventrodorsal views of the abdomen. Right/left lateral and ventrodorsal views of the thorax. Total of 6 images provided for review.

**BREED**

Mini Schnauzer x Poodle

**RADIOGRAPHIC FINDINGS**

**Abdomen**

The patient is mildly obese.

**SEX**

The surrounding bony structures are within normal limits.

Neutered Male

The abdominal wall is smooth and thin.

**AGE**

7 Years

The serosal detail is maintained throughout the peritoneal and retroperitoneal space.

The liver is appropriate in position and size and presents uniform opacity.

The splenic head is in the anticipated position and within normal limits for size and opacity. The splenic body and tail are considered normal for position, size, shape, and opacity.

**INTERPRETED BY**

Nele Eley (Ondreka), DVM Dr. med. vet., DipECVDI

Both kidneys are seen and present with normal size, shape, delineation, and opacity. The urinary bladder is in its anticipated position. No radiopaque calculi are noted throughout the upper and lower urinary tract.

**HOSPITAL NAME**

Animal Paradise

The stomach appears to be empty. The small intestinal loops are mildly dilated with gas. However, the dilation appears to be mild, even, and involve all parts of the small intestine. A mild amount of fecal material is seen in the descending colon.

**Thorax**

The surrounding bony structures are within normal limits.

**REFERRING VET**

Dr. Kristen Hellwarth

The heart is of normal size and shape and there is no evidence of cardiac chamber or vascular enlargement. The pulmonary vasculature is within normal limits.

The cranial mediastinum presents the expected soft tissue opacity. The mediastinal width is less than twice the width of the vertebral column at the same level.

**INVOICE**

24664

Severe cervical tracheal collapse is seen on the right lateral view of the thorax.

The bronchial tree presents with thin walls and tapers uniformly towards the periphery as expected.

**DATE**

8/13/21

The lung parenchyma presents the expected architecture and opacity. The intrapulmonary vascular branching is seen up to the third order lung vessels.



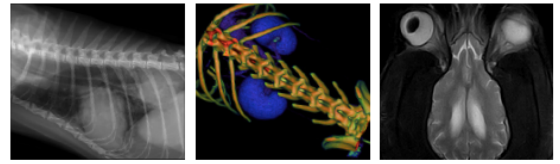

**PATIENT**

Brady Ibarra

The diaphragm is well delineated with even surface and the expected mild cranial bulging of the diaphragmatic cupola.

**RADIOGRAPHIC DIAGNOSIS**

**SPECIES**

Canine

- Cervical tracheal collapse
- Gastrointestinal maldigestion pattern with radiographic evidence of subileus/functional ileus

**INTERPRETATION OF FINDINGS & FURTHER RECOMMENDATIONS**

**BREED**

Mini Schnauzer x Poodle

The radiographic findings of the gastrointestinal tract support the presence of functional ileus. Subileus cannot be ruled out. No evidence of complete mechanical obstruction is seen. Consider further definition by means of abdominal ultrasound since hepatopathy, pathology of the biliary system or pancreas are potential underlying causes of the patient's clinical signs and radiographic changes, and their assessment if very limited on radiographs.

**SEX**

Neutered Male

**AGE**

7 Years



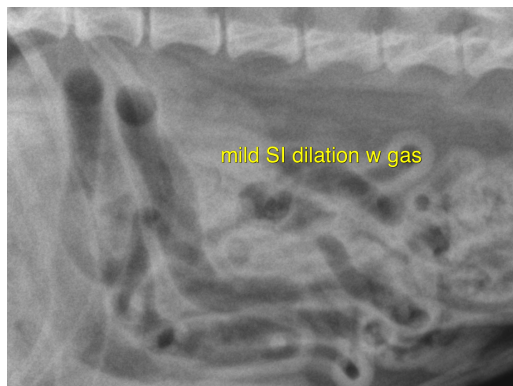

**INTERPRETED BY**

Nele Eley (Ondreka),  
DVM Dr. med. vet.,  
DipECVDI

**The information and recommendations provided are based on the images presented by the referring veterinarian. No evaluation can be communicated regarding pathology that was not visible in the image/video clips provided.**

**HOSPITAL NAME**

Animal Paradise

Thank you for this referral. If the clinical or image interpretation does not parallel your findings or if I can be of any further assistance please contact me.

**REFERRING VET**

Dr. Kristen Hellwarth

**Nele Eley (Ondreka)**, DVM, Dr. med. vet., DipECVDI  
European Specialist in Veterinary Diagnostic Imaging, Cert. Radiology,  
Senior lecturer University of Giessen/Germany, Veterinary Faculty, Department of Radiology.  
Nele.Eley@sonopath.com

**INVOICE**

24664

**DATE**

8/13/21