



PATIENT

Dexter Dang

SPECIES

Canine

BREED

Chihuahua X

SEX

Male Neuter

AGE

9 Years

INTERPRETED BY

Nele Eley, DVM
Dr. med. Vet. DipECVCI

HOSPITAL NAME

St. Catherine's Animal
Hospital

REFERRING VET

Dr. Jui Gokhale

INVOICE

52892

DATE

7-14-22

PRESENTING CLINICAL SIGNS

vomiting + bloody diarrhea for 6 days, throwing up all the food or water. Not up to date on vaccines, owner not sure about whether he got into anything in the house or not.
Abnormal PE/Chem/CBC/UA Results: PE- tense on abdominal palpation, rest is WNL, approximately 5% dehydrated BW- GGT & bilirubin elevated, elevated WBCs, pancreatitis on BW 173 (normal 0-125)

RADIOGRAPHIC STUDY OF THE THORAX & ABDOMEN

Right and left lateral whole body views totaling 2 images available for review. A 3rd file was not readable.

RADIOGRAPHIC FINDINGS

Thorax

The surrounding bony structures are within normal limits.

The extrathoracic soft tissues present homogeneous without abnormalities.

The caudal vena cava is thin, and the cardiac silhouette is upright and thin.

The cranial mediastinum presents the expected soft tissue opacity. The mediastinal width is less than twice the width of the vertebral column at the same level.

The trachea is normal in diameter and presents the anticipated course. The luminal outline of the trachea is smooth.

Mild esophageal aerophagia is noted.

The bronchial tree presents with thin walls and tapers uniformly towards the periphery as expected.

The lung parenchyma presents the expected architecture and opacity. The intrapulmonary vascular branching is seen up to the third order lung vessels.

The diaphragm is well delineated with even surface and the expected mild cranial bulging of the diaphragmatic cupola.

Abdomen

The patient has a transitional thoracolumbar vertebra with vestigial ribs.

No abnormalities of the extraabdominal soft tissues are noted. The abdominal wall is smooth and thin.

The serosal detail is maintained throughout the peritoneal and retroperitoneal space.

The liver is appropriate in position, size and presents uniform opacity.



PATIENT

Dexter Dang

The splenic head is in the anticipated position and within normal limits for size and opacity. The splenic body and tail are considered normal for position, size, shape and opacity.

SPECIES

Canine

Both kidneys are seen and present with normal size, shape, delineation and opacity. The urinary bladder is in its anticipated position. No radiopaque calculi are noted throughout the upper and lower urinary tract.

BREED

Chihuahua X

The small intestinal and gastric walls are subjectively thick and turgid in appearance. The small intestinal loops are evenly distributed throughout the mid abdomen. There is no evidence of abnormal dilation or plication of the small intestine. No evidence of radiopaque foreign material is seen within the stomach or small intestine.

The colon is mostly empty.

SEX

Male Neuter

- Suspect functional gastrointestinal ileus.
- Hypovolemia with microcardia and underperfusion of the lung.

INTERPRETATION OF THE FINDINGS & FURTHER RECOMMENDATIONS

AGE

9 Years

The radiographic study reveals no signs of mechanical intestinal ileus. Functional ileus appears most likely, subileus cannot be ruled out entirely. Correlate with the clinical findings and consider further definition by means of abdominal ultrasound should the clinical signs continue or deteriorate.

INTERPRETED BY

Nele Eley, DVM
Dr. med. Vet. DipECVDI

HOSPITAL NAME

St. Catherine's Animal
Hospital

REFERRING VET

Dr. Jui Gokhale

INVOICE

52892

DATE

7-14-22





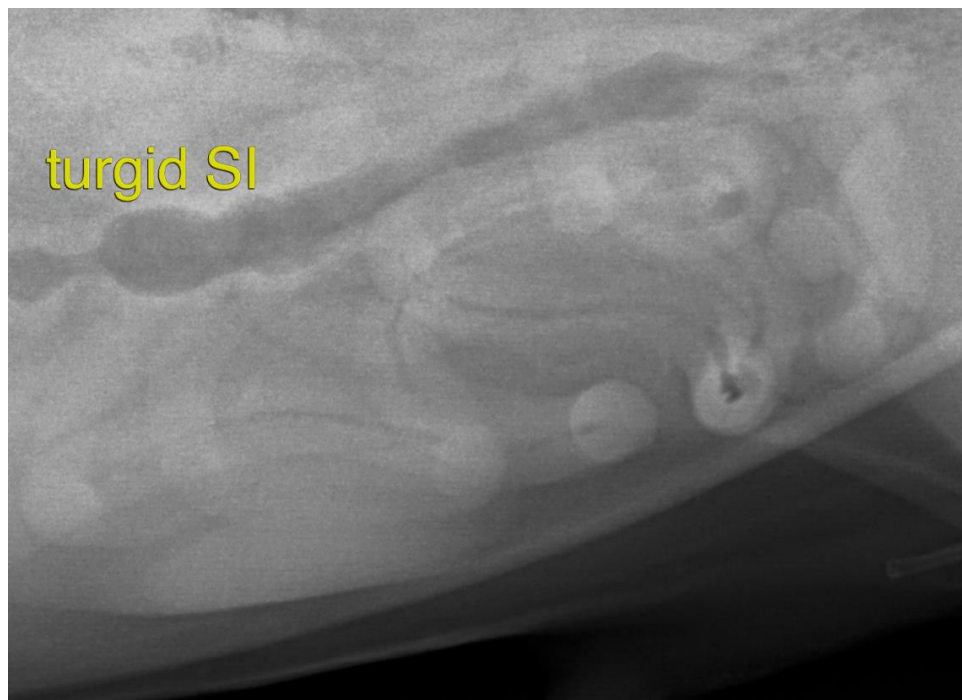

PATIENT

Dexter Dang

The information and recommendations provided are based on the images presented by the referring veterinarian/sonographer. No evaluation can be communicated regarding pathology that was not visible in the image/video clips provided.

SPECIES

Canine

Thank you for this referral. If the clinical or image interpretation does not parallel your findings or if I can be of any further assistance please contact me.

BREED

Chihuahua X

Nele Eley, DVM, Dr. med. vet., DipECVDI
European Specialist in Veterinary Diagnostic Imaging, Cert. Radiology,
Senior lecturer University of Giessen, Germany, Veterinary Faculty, Department of Radiology
Nele.Eley@sonopath.com

SEX

Male Neuter

AGE

9 Years

INTERPRETED BY

Nele Eley, DVM
Dr. med. Vet. DipECVDI

HOSPITAL NAME

St. Catherine's Animal
Hospital

REFERRING VET

Dr. Jui Gokhale

INVOICE

52892

DATE

7-14-22