



PATIENT

Dutchess Rocky

SPECIES

Canine

BREED

Beagle

SEX

FS

AGE

14

WEIGHT

13.3kg

INTERPRETED BY

Nele Eley (Ondreka),
DVM Dr. med. vet.,
DipECVDI

IMAGING PERFORMED BY

MR

HOSPITAL NAME

Green Dog Dental and
Wellness

REFERRING VET

Dr. Geist

INVOICE

74374

DATE

3-26-26

PRESENTING CLINICAL SIGNS

Routine thorax CT to check for metastasis prior to surgery - P has hx of mammary gland carcinoma

COMPUTED TOMOGRAPHIC STUDY OF THE THORAX

Plain and post contrast studies are available for review.

COMPUTED TOMOGRAPHIC FINDINGS

The lungs and mediastinum within the imaged field present no evidence of pulmonary nodules, masses, or lymphadenopathy.

The pleural space presents no effusion or abnormal fluid accumulations.

The heart and great vessels are normal in size and morphology.

Motion artifacts are noted due to respiration.

Ventral portions of the thorax were not fully included in the scan.

COMPUTED TOMOGRAPHIC DIAGNOSIS

- No evidence of metastatic disease within the visualized thoracic field.
- Limited evaluation of ventral thorax due to incomplete inclusion.

INTERPRETATION OF FINDINGS & FURTHER RECOMMENDATIONS

Evidence of metastatic disease is not present within the visualized thoracic field.

Consider full thoracic radiographs or repeat CT to ensure complete evaluation of ventral lung fields and cranial thorax.





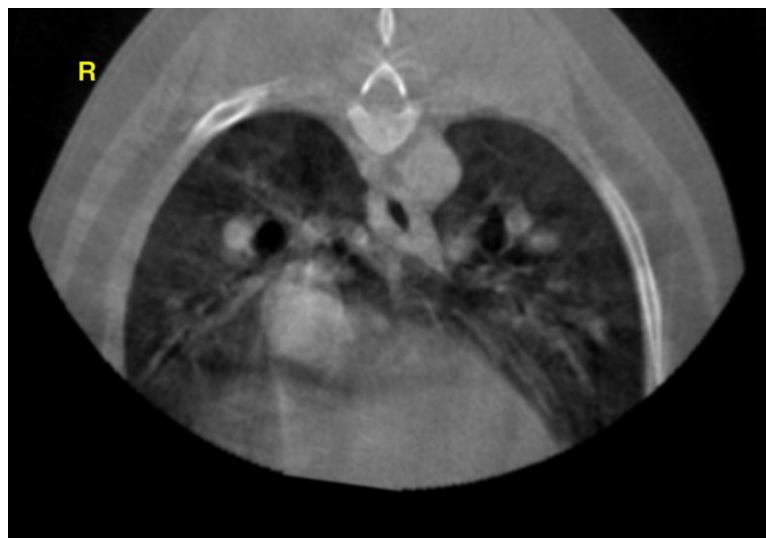

PATIENT

Dutchess Rocky

SPECIES

Canine

BREED

Beagle

SEX

FS

AGE

14

WEIGHT

13.3kg

INTERPRETED BY

Nele Eley (Ondreka),
DVM Dr. med. vet.,
DipECVDI

IMAGING PERFORMED BY

MR

HOSPITAL NAME

Green Dog Dental and
Wellness

REFERRING VET

Dr. Geist

INVOICE

74374

DATE

3-26-26

The information and recommendations provided are based on the images presented by the referring veterinarian. No evaluation can be communicated regarding pathology that was not visible in the image/video clips provided.

Thank you for this referral. If the clinical or image interpretation does not parallel your findings or if I can be of any further assistance please contact me.

Nele Eley (Ondreka), DVM, Dr. med. vet., DipECVDI

European Specialist in Veterinary Diagnostic Imaging, Cert. Radiology,

Senior lecturer University of Giessen/Germany, Veterinary Faculty, Department of Radiology.

info@sonopath.com