



PATIENT PRESENTING CLINICAL SIGNS

Jinx Samson Jinx diarrhea for 3-4 days and 3-4 times per day watery. Pregnant.
Abnormal PE/Chem/CBC/UA Results: Bloodwork unremarkable

SPECIES RADIOGRAPHIC STUDY OF THE ABDOMEN

Feline Right lateral and ventrodorsal views totaling 2 images available for review.

RADIOGRAPHIC FINDINGS

BREED Domestic Shorthair The abdominal cavity is distended.

Enlargement of the left uterine horn with one mature fetus is seen. No signs of fetal avitality are identified.

SEX Female The abdominal serosal detail is maintained.

The stomach contains a mild amount of gas.

AGE 18 Months The small intestinal loops are evenly distributed throughout the mid abdomen. There is no evidence of abnormal dilation, plication, or radiopaque foreign material.

The colon contains a mild amount of fecal matter and gas.

INTERPRETED BY The mamils are enlarged.

Nele Eley, DVM
Dr. med. Vet. DipECVDI

RADIOGRAPHIC DIAGNOSIS

- Mature pregnancy with no signs of avitality.
- No radiographic evidence of mechanical ileus or peritonitis.

HOSPITAL NAME

St. Catherine's Animal Hospital

INTERPRETATION OF THE FINDINGS & FURTHER RECOMMENDATIONS

The radiographic findings are considered within normal limits. No evidence of mechanical small intestinal ileus is identified. Functional ileus appears likely based on the clinical history of the patient.

REFERRING VET

Dr. Mena The pregnancy with a single fetus appears to be mature and vital based on radiographic criteria.

INVOICE

51186

DATE

3-25-22



PATIENT

Jinx Samson

SPECIES

Feline

BREED

Domestic Shorthair

SEX

Female

AGE

18 Months

INTERPRETED BY

Nele Eley, DVM
Dr. med. Vet. DipECVDI

HOSPITAL NAME

St. Catherine's Animal
Hospital



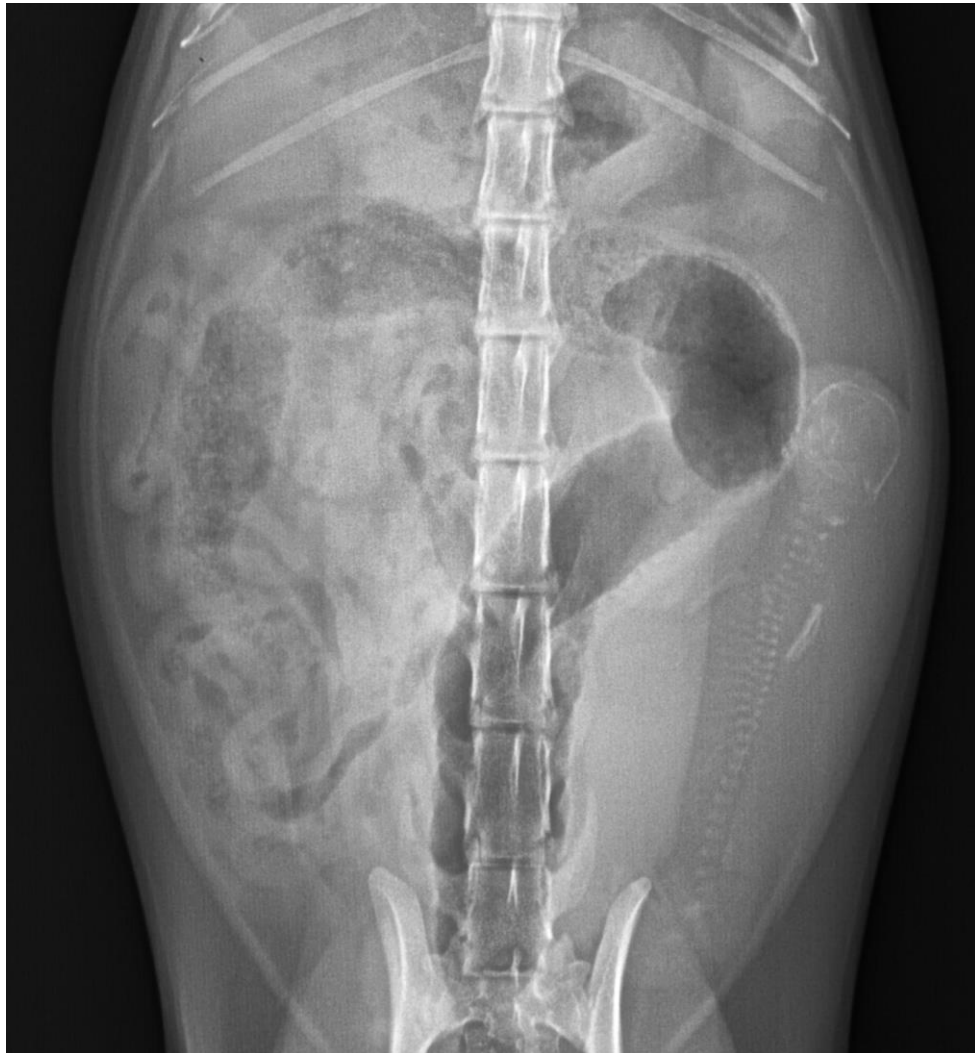

REFERRING VET

Dr. Mena

The information and recommendations provided are based on the images presented by the referring veterinarian/sonographer. No evaluation can be communicated regarding pathology that was not visible in the image/video clips provided.

INVOICE

51186

Thank you for this referral. If the clinical or image interpretation does not parallel your findings or if I can be of any further assistance please contact me.

DATE

3-25-22

Nele Eley, DVM, Dr. med. vet., DipECVDI
European Specialist in Veterinary Diagnostic Imaging, Cert. Radiology,
Senior lecturer University of Giessen, Germany, Veterinary Faculty, Department of Radiology
Nele.Eley@sonopath.com