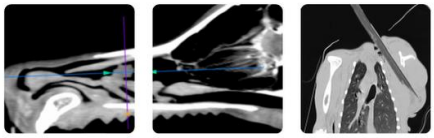

PATIENT

Luna Bear Virayodhin

SPECIES

Canine

BREED

Chow Chow

SEX

Female Spayed

AGE

7

WEIGHT

55

INTERPRETED BY

Nele Eley (Ondreka), DVM Dr. med. vet., DipECVDI

IMAGING PERFORMED BY

Dr. Kristin Potenzone DVM

HOSPITAL NAME

Legacy Animal Hospital

REFERRING VET

Dr. Kristin Potenzone DVM

INVOICE

74006

DATE

3-2-26

PRESENTING CLINICAL SIGNS

- disoriented - suspected neurological (hx of seizure), no circling no nystagmus, Cp decreased bilateral front limbs

Abnormal PE/Chem/CBC/UA Results: hepatopathy (chronic from anti seizure meds)

RADIOGRAPHIC STUDY OF THE THORAX & ABDOMEN

Right/left lateral and ventrodorsal views of the thorax and abdomen each totaling 6 images available for review.

RADIOGRAPHIC FINDINGS

Thorax

The skeletal structures are within age related normal limits.

No evidence of masses, fluid, or gas is seen.

The heart is of normal size and shape and there is no evidence of cardiac chamber or vascular enlargement. The VHS is 9.3 which is within normal limits. The pulmonary vasculature is within normal limits.

The cranial mediastinum presents the expected soft tissue opacity. The mediastinal width is less than twice the width of the vertebral column at the same level.

The trachea is normal in diameter and presents the anticipated course. The luminal outline of the trachea is smooth.

The bronchial tree presents with thin walls and tapers uniformly towards the periphery as expected.

The lung parenchyma presents the expected architecture and opacity. The intrapulmonary vascular branching is seen up to the third order lung vessels.

The diaphragm is well delineated with even surface and the expected mild cranial bulging of the diaphragmatic cupola.

Abdomen

The surrounding bony structures are within normal limits.

No evidence of masses, fluid, or gas is seen.

The abdominal wall is smooth and thin.

The serosal detail is maintained throughout the peritoneal and retroperitoneal space.

The liver is appropriate in position, size and presents uniform opacity.

The splenic head is in the anticipated position and within normal limits for size and opacity. The splenic body and tail are considered normal for position, size, shape and opacity.

PATIENT

Luna Bear Virayodhin

SPECIES

Canine

BREED

Chow Chow

SEX

Female Spayed

AGE

7

WEIGHT

55

INTERPRETED BY

Nele Eley (Ondreka), DVM Dr. med. vet., DipECVDI

IMAGING PERFORMED BY

Dr. Kristin Potenzone DVM

HOSPITAL NAME

Legacy Animal Hospital

REFERRING VET

Dr. Kristin Potenzone DVM

INVOICE

74006

DATE

3-2-26

Both kidneys are seen and present with normal size, shape, delineation and opacity. The urinary bladder is in its anticipated position. No radiopaque calculi are noted throughout the upper and lower urinary tract.

The stomach is in its anticipated position and presents normal content.

The small intestinal loops are of even diameter and non-dilated, a small amount of gas is seen within the small intestinal loops and considered within normal limits.

The colon is seen in the expected position and presents with appropriate content.

The patient's body condition score is elevated.

RADIOGRAPHIC DIAGNOSIS

- Thorax and abdomen radiographically normal for age.
- Elevated body condition score.

INTERPRETATION OF FINDINGS & FURTHER RECOMMENDATIONS

The radiographic presentation of the thorax and abdomen is within age related normal limits. Continued monitoring of neurologic signs is recommended. Additional neurologic imaging such as CT or MRI could be considered if clinical signs persist or worsen.

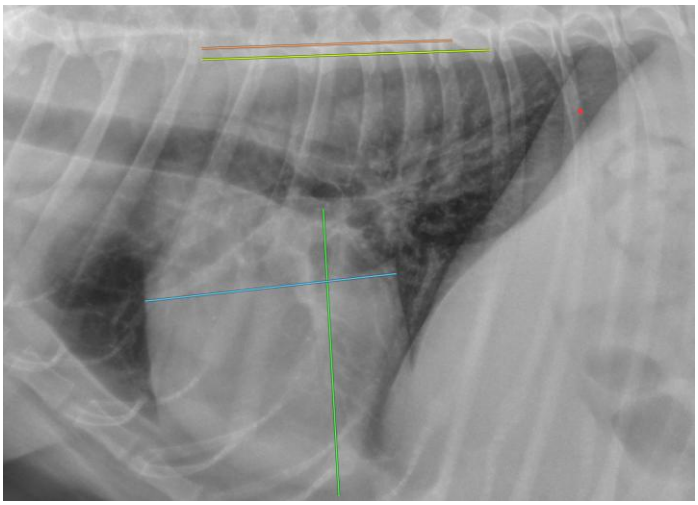

The information and recommendations provided are based on the images presented by the referring veterinarian. No evaluation can be communicated regarding pathology that was not visible in the image/video clips provided.

Thank you for this referral. If the clinical or image interpretation does not parallel your findings or if I can be of any further assistance please contact me.

Nele Eley (Ondreka), DVM, Dr. med. vet., DipECVDI
European Specialist in Veterinary Diagnostic Imaging, Cert. Radiology,
Senior lecturer University of Giessen/Germany, Veterinary Faculty, Department of Radiology.
info@sonopath.com