



PATIENT

Joe Rescue Foundation

PRESENTING CLINICAL SIGNS

Right sided head tilt for several months. No obvious cp deficits. Eating/drinking normal. Normal output.
Abnormal PE/Chem/CBC/UA Results: SDMA 16

SPECIES

Feline

COMPUTED TOMOGRAPHIC STUDY OF THE HEAD

Plain and post contrast studies available for review.

BREED

Domestic Longhair

COMPUTED TOMOGRAPHIC FINDINGS

The brain presents no deviation from normal anatomy and symmetry. The grey and white matter distinction and the neuroparenchymal attenuation are as expected. The distribution of contrast enhancement is within normal limits throughout the parenchyma and meninges. The ventricular system is non-dilated and within the limits of the expected volume and symmetry.

SEX

Neutered Male

Thin and smoothly folded conchae and turbinates with even smooth mucosal lining.

Asymmetry of the frontal sinuses with reduced volume of the left frontal sinus is seen.

AGE

9 Years

Both temporomandibular joints present congruent joint spaces with even subchondral bone surfaces and are considered within normal limits.

Both tympanic bullae are aerated, the mucosal lining is not seen, the bony wall is smooth and thin. The external auditory meatuses present within normal limits.

INTERPRETED BY

Nele Eley, DVM
Dr. med. Vet. DipECVDI

The submandibular and medial retropharyngeal lymph nodes are small and elongated with a normal short-to-long-axis-ratio is < 0.5, the attenuation and contrast enhancement pattern is uniform.

HOSPITAL NAME

Neel Veterinary Hospital

The salivary glands present within normal limits.

The visible dentition is within normal limits.

COMPUTED TOMOGRAPHIC DIAGNOSIS

- Structurally normal CT study of the brain, middle, and inner ear.

REFERRING VET

Dr. Deepan Kishore

INTERPRETATION OF THE FINDINGS & FURTHER RECOMMENDATIONS

The CT study reveals no evidence of structural pathology of the brain, middle, or inner ear as underlying cause of the patient's clinical signs. Geriatric/idiopathic vestibular syndrome appears to be one potential differential diagnosis. Complementary csf analysis could be performed in order to screen for inflammatory/infectious, metabolic/toxic, neurodegenerative, or other pathology that is not necessarily associated with structural changes.

INVOICE

50144

DATE

2-7-22



PATIENT

Joe Rescue
Foundation

SPECIES

Feline

BREED

Domestic Longhair

SEX

Neutered Male

AGE

9 Years

INTERPRETED BY

Nele Eley, DVM
Dr. med. Vet. DipECVDI

HOSPITAL NAME

Neel Veterinary
Hospital

REFERRING VET

Dr. Deepan Kishore

INVOICE

50144

DATE

2-7-22



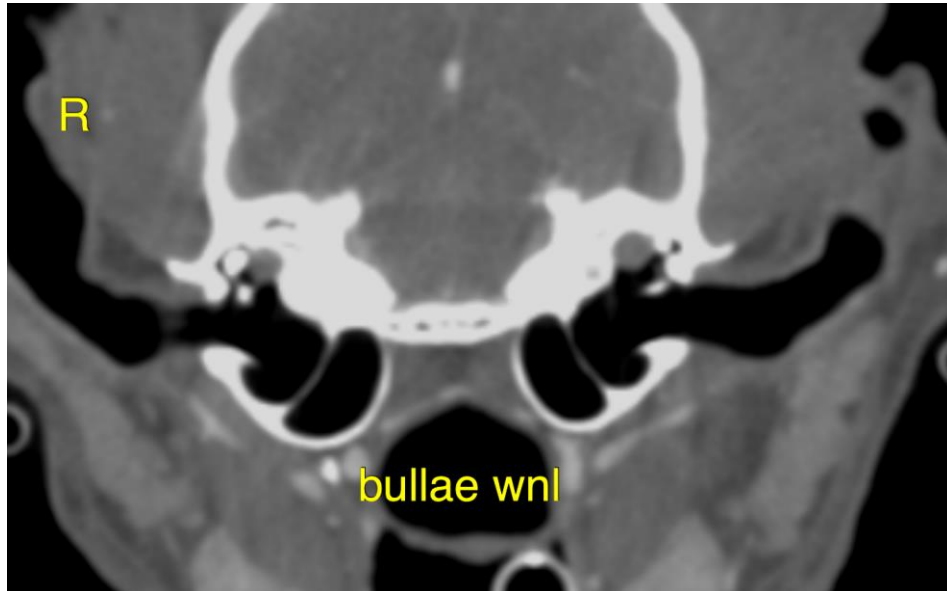

The information and recommendations provided are based on the images presented by the referring veterinarian/sonographer. No evaluation can be communicated regarding pathology that was not visible in the image/video clips provided.

Thank you for this referral. If the clinical or image interpretation does not parallel your findings or if I can be of any further assistance please contact me.

Nele Eley, DVM, Dr. med. vet., DipECVDI
European Specialist in Veterinary Diagnostic Imaging, Cert. Radiology,
Senior lecturer University of Giessen, Germany, Veterinary Faculty, Department of Radiology
Nele.Eley@sonopath.com