



PATIENT PRESENTING CLINICAL SIGNS

Bernie Cooper wheezing heard on auscultation, no heart murmur
 Abnormal PE/Chem/CBC/UA Results: bw unremarkable

SPECIES RADIOGRAPHIC STUDY OF THE THORAX

Canine Right/left lateral and ventrodorsal views totaling 3 images available for review.

RADIOGRAPHIC FINDINGS

Mild spondyloses are seen in the mid and caudal thoracic spine.

BREED

The extrathoracic soft tissues present homogeneous without abnormalities.

Bluetick Coonhound
 Mix

SEX

The heart is of normal size and shape and there is no evidence of cardiac chamber or vascular enlargement. The pulmonary vasculature is within normal limits. The vertebral heart score is 9 which is within normal limits.

Male

The cranial mediastinum presents the expected soft tissue opacity. The mediastinal width is less than twice the width of the vertebral column at the same level.

AGE

10 Years

The trachea is normal in diameter and presents the anticipated course. The luminal outline of the trachea is smooth.

INTERPRETED BY

Nele Eley, DVM
 Dr. med. Vet. DipECVDI

The degree of pulmonary inflation is moderate. A mild generalized bronchointerstitial lung pattern is evenly distributed throughout the lung. Multiple age related and incidental pulmonary osteomas are seen.

The diaphragm is well delineated with even surface and the expected mild cranial bulging of the diaphragmatic cupola.

HOSPITAL NAME

St. Catherine's Animal
 Hospital

RADIOGRAPHIC DIAGNOSIS

- Normal age related lung and bronchial tree.
- No radiographic evidence of cardiovascular pathology.
- Mild spondyloses.

REFERRING VET

Dr. Mina

INTERPRETATION OF THE FINDINGS & FURTHER RECOMMENDATIONS

The visible airways present within age related normal limits. No structural evidence of interstitial or alveolar pathology is seen. The mild bronchointerstitial lung pattern and the pulmonary osteomas are considered normal age related findings. The presence of upper airway pathology including laryngeal malfunction should be considered. Radiographic signs of acute inflammatory and infectious bronchopulmonary disease can lag behind the radiographic changes so that acute bronchopneumopathy cannot be ruled out entirely. However, there is no structural radiographic evidence for this at this point.

INVOICE

50570

DATE

2-25-22



PATIENT

Bernie Cooper

SPECIES

Canine

BREED

Bluetick Coonhound
Mix

SEX

Male

AGE

10 Years

INTERPRETED BY

Nele Eley, DVM
Dr. med. Vet. DipECVDI

HOSPITAL NAME

St. Catherine's Animal
Hospital

REFERRING VET

Dr. Mina

INVOICE

50570

DATE

2-25-22



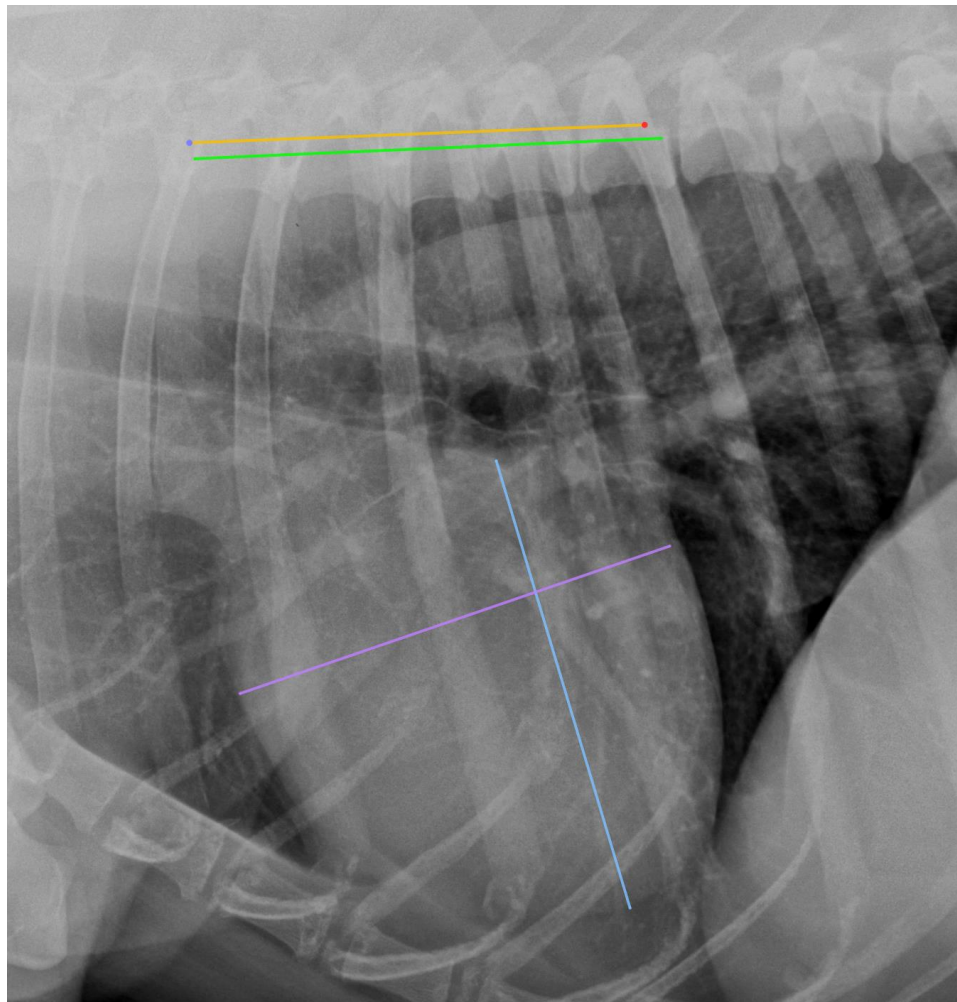

The information and recommendations provided are based on the images presented by the referring veterinarian/sonographer. No evaluation can be communicated regarding pathology that was not visible in the image/video clips provided.

Thank you for this referral. If the clinical or image interpretation does not parallel your findings or if I can be of any further assistance please contact me.

Nele Eley, DVM, Dr. med. vet., DipECVDI
European Specialist in Veterinary Diagnostic Imaging, Cert. Radiology,
Senior lecturer University of Giessen, Germany, Veterinary Faculty, Department of Radiology
Nele.Eley@sonopath.com