



PATIENT PRESENTING CLINICAL SIGNS

MUSHY FACE RUBEO
Reason for Visit: NOT URINATING OR DEFACATING History: Going into litter box but no urine or feces present x 6 days. Anorexia though ate last night Took to emergency hospital Monday, diagnosed with a UTI, gave antibiotic injection (? convenia) and pain injection. Has seen no improvement since. No hematuria, no pollakiuria, unsure if stranguria Per owner had normal labwork other than UTI on monday

SPECIES
Feline
Abnormal PE/Chem/CBC/UA Results: Hydration: N Mentation: BAR, resists restraint, no signs of aggression just very fearful EENT: N Oral Cavity: mm pm crt 1-2 sec, unable to examine teeth Lymph Nodes: N Skin: No skin tent, flaky skin CV/Respiratory: tachycardic Abd/GI: Urinary bladder small. Moderately firm compressible stool throughout colon that gets less compressible and larger in distal descending colon Uro/Perineum: N Musculoskeletal: BCS 4/9 Neurological: N

BREED RADIOGRAPHIC STUDY OF THE ABDOMEN

DSH
Right lateral and ventrodorsal views totaling 2 images available for review.

SEX RADIOGRAPHIC FINDINGS

SF
The surrounding bony structures are within normal limits.

AGE
No abnormalities of the extraabdominal soft tissues are noted. The abdominal wall is smooth and thin.

8 Years, 10 Months
The serosal detail is maintained throughout the peritoneal and retroperitoneal space.

INTERPRETED BY
The liver is appropriate in position, size and presents uniform opacity.

Nele Eley, DVM
Dr. med. Vet. DipECVDI
The splenic head is in the anticipated position and within normal limits for size and opacity. The splenic tail is not seen.

HOSPITAL NAME
Both kidneys are seen and present with normal size, shape, delineation and opacity. The urinary bladder is in its anticipated position. No radiopaque calculi are noted throughout the upper and lower urinary tract.

DPC Veterinary Hospital
The stomach is in its anticipated position and presents normal content.

REFERRING VET
The small intestinal loops are of even diameter and non-dilated, a small amount of gas is seen within the small intestinal loops and considered within normal limits.

Dr. Feldt
A large amount of inspissated fecal matter is seen within the ascending, transverse, and descending colon. No overt dilation of the colon and no evidence of stricture or stenosis is seen.

INVOICE RADIOGRAPHIC DIAGNOSIS

- 50520
- Normal radiographic appearance of the urinary bladder.
 - Constipation.

DATE

2-23-22



PATIENT

MUSHY FACE
RUBEO

INTERPRETATION OF THE FINDINGS & FURTHER RECOMMENDATIONS

The radiographic study reveals constipation of the colon accentuating the descending colon. The fecal matter is inspissated to the degree of mineral opacity.

SPECIES

Feline

No radiographic abnormality of the urinary system was seen even though nonradiopaque calculi, cystitis, and other pathology cannot be ruled out entirely by means of radiographs. Further definition by means of ultrasound and full urinalysis could be considered should urination not be observed continuously.

BREED

DSH

SEX

SF

AGE

8 Years, 10 Months

INTERPRETED BY

Nele Eley, DVM
Dr. med. Vet. DipECVDI



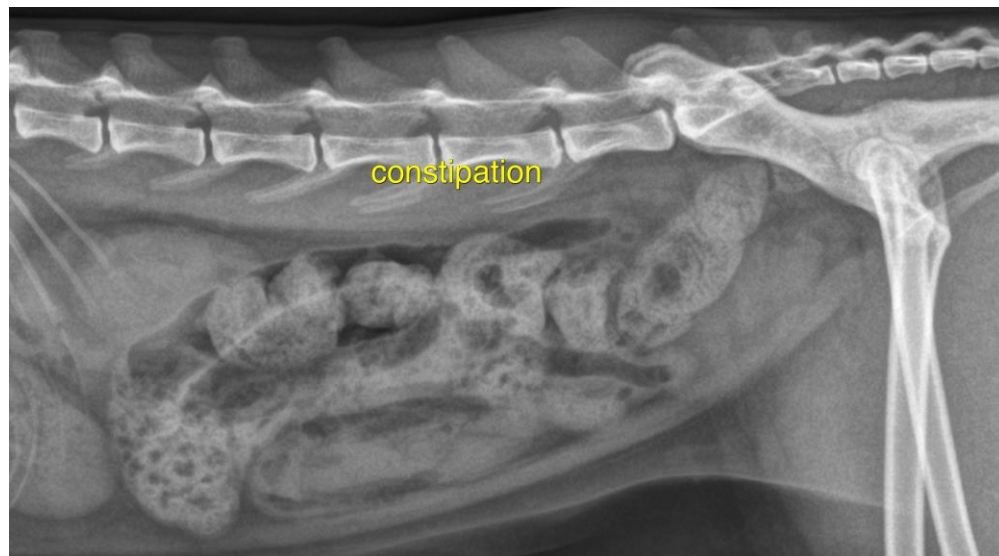

HOSPITAL NAME

DPC Veterinary
Hospital

The information and recommendations provided are based on the images presented by the referring veterinarian/sonographer. No evaluation can be communicated regarding pathology that was not visible in the image/video clips provided.

Thank you for this referral. If the clinical or image interpretation does not parallel your findings or if I can be of any further assistance please contact me.

REFERRING VET

Dr. Feldt

Nele Eley, DVM, Dr. med. vet., DipECVDI
European Specialist in Veterinary Diagnostic Imaging, Cert. Radiology,
Senior lecturer University of Giessen, Germany, Veterinary Faculty, Department of Radiology
Nele.Eley@sonopath.com

INVOICE

50520

DATE

2-23-22