

**PATIENT**

Carlos Allesandro

PRESENTING CLINICAL SIGNS

Lameness (chronic) for 9 months..
Abnormal PE/Chem/CBC/UA Results: WNL

SPECIES

Canine

RADIOGRAPHIC STUDY OF THE RIGHT SHOULDER & RIGHT ELBOW

Mediolateral views of the right shoulder and right elbow totaling 2 images available for review.

BREED

Greyhound

RADIOGRAPHIC FINDINGS**Right Shoulder**

The right shoulder joint is congruent. The subchondral bone surfaces of the glenoid cavity and humeral head are intact. There is no evidence of periarticular bone remodeling. The greater and lesser humeral tubercles present within normal limits.

SEX

Male / N

Right Elbow

The cranial contour and opacity of the medial coronoid process are considered within normal limits. The elbow joint spaces are congruent. There is no evidence of osteoarthritis or subchondral bone lesions. No evidence of aggressive bone disease is seen.

AGE

5 Years

RADIOGRAPHIC DIAGNOSIS

- Radiographically normal right shoulder and right elbow.

INTERPRETED BY

Nele Eley, DVM
Dr. med. Vet. DipECVDI

INTERPRETATION OF THE FINDINGS & FURTHER RECOMMENDATIONS

The radiographic study reveals no evidence of osseous or articular pathology in the right shoulder or right elbow that would explain the patient's clinical signs. Musculotendinous injury and cervical neurologic disease appear to be potential differential diagnoses in this patient.

HOSPITAL NAME

New Bridge
Veterinary Practice

REFERRING VET

Dr. Abina Glennon

INVOICE

50416

DATE

2-19-22



PATIENT

Carlos Allesandro

SPECIES

Canine

BREED

Greyhound

SEX

Male / N

AGE

5 Years

INTERPRETED BY

Nele Eley, DVM
Dr. med. Vet. DipECVDI

HOSPITAL NAME

New Bridge
Veterinary Practice

REFERRING VET

Dr. Abina Glennon

INVOICE

50416

DATE

2-19-22



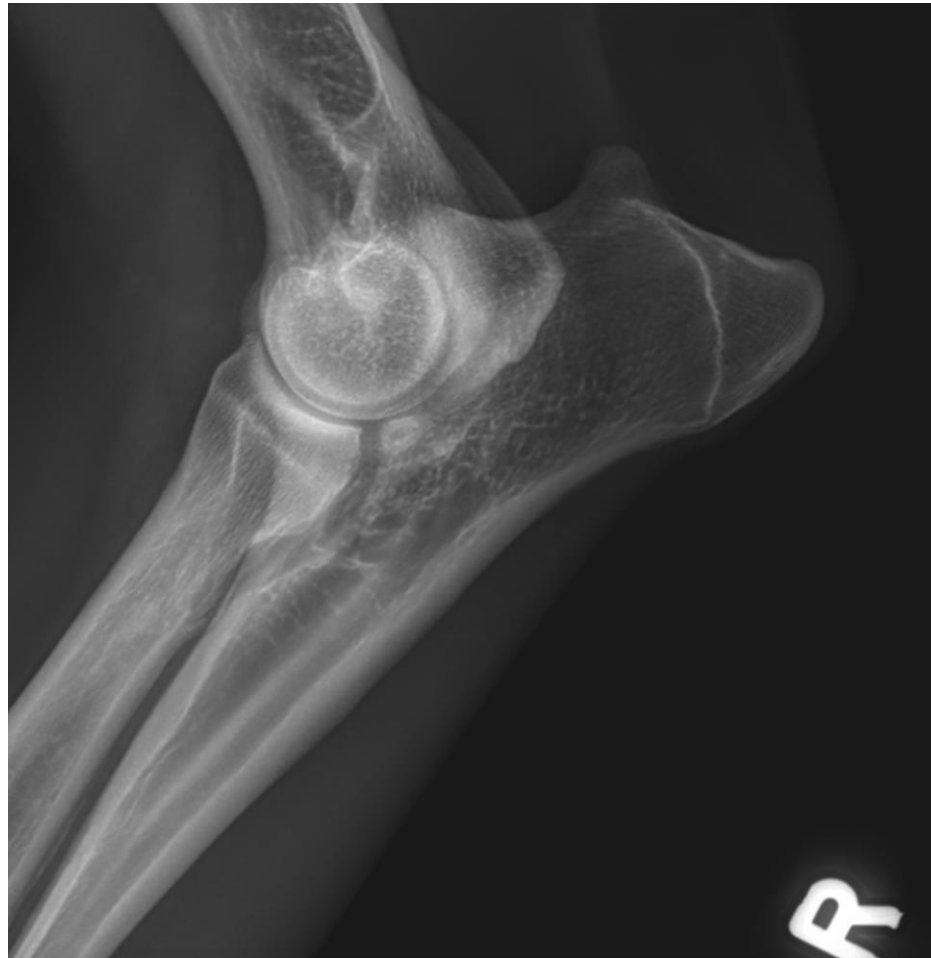

The information and recommendations provided are based on the images presented by the referring veterinarian/sonographer. No evaluation can be communicated regarding pathology that was not visible in the image/video clips provided.

Thank you for this referral. If the clinical or image interpretation does not parallel your findings or if I can be of any further assistance please contact me.

Nele Eley, DVM, Dr. med. vet., DipECVDI
European Specialist in Veterinary Diagnostic Imaging, Cert. Radiology,
Senior lecturer University of Giessen, Germany, Veterinary Faculty, Department of Radiology
Nele.Eley@sonopath.com