



PATIENT PRESENTING CLINICAL SIGNS

Charlie Duncan Poor appetite, lethargy, weight loss since 2/2/23. History of seizures Was PU/PD but that is improved - Now profoundly lethargic
SPECIES Abnormal PE/Chem/CBC/UA Results: CBC: Significant eosinophilia, otherwise unremarkable
 Canine Chemistry: Unremarkable 3v abdominal rads: Unremarkable, discussed sending off but ultimately declined Fecal: Negative 4DX: Negative Keppra 500 mg BID, Sertraline 25 mg 1.5 tabs SID, Gabapentin, Calming powder

RADIOGRAPHIC STUDY OF THE ABDOMEN

BREED Right/left lateral and ventrodorsal views of the abdomen totaling 3 images available for review.
 Mix

RADIOGRAPHIC FINDINGS

SEX A 1 cm sized wire shaped metal opacity is seen in the cranial abdomen superimposed onto the stomach.

MN No abnormalities of the extraabdominal soft tissues are noted. The abdominal wall is smooth and thin.

AGE The serosal detail is maintained throughout the peritoneal and retroperitoneal space.

13 The liver is appropriate in position, size and presents uniform opacity.

INTERPRETED BY The splenic head is in the anticipated position and within normal limits for size and opacity. The splenic body and tail are considered normal for position, size, shape and opacity.

Nele Eley, DVM
 Dr. med. Vet. DipECVDI

Both kidneys are seen and present with normal size, shape, delineation and opacity. The urinary bladder is in its anticipated position. No radiopaque calculi are noted throughout the upper and lower urinary tract.

HOSPITAL NAME The stomach contains a mild amount of gas.

Northshore
 Veterinary Hospital

Mild gas content is noted within the small intestine. The small intestinal loops are evenly distributed throughout the mid abdomen with no evidence of abnormal dilation, plication, or radiopaque foreign material.

REFERRING VET The colon presents within normal limits.

Brita Kiffney Mild bilateral stifle osteoarthritis is noted.

INVOICE RADIOGRAPHIC DIAGNOSIS

- 56770
- Wire type foreign material in the cranial abdomen – unlikely to be of clinical significance.
 - Otherwise normal radiographic presentation of the abdomen.

DATE INTERPRETATION OF THE FINDINGS & FURTHER RECOMMENDATIONS

2-15-23 No abdominal mass effect or organomegaly can be identified. Sensitivity of radiographs is limited regarding the evaluation of the adrenal glands and other small abdominal structures. There is no



PATIENT

evidence of mechanical gastrointestinal ileus or reduced serosal detail.

Charlie Duncan

The short wire type foreign object is unlikely to be associated with the clinical signs and may be situated within the lumen or wall of the stomach or within the liver. Typically these wire type foreign objects are nonreactive and inert.

SPECIES

Canine

BREED

Mix

SEX

MN

AGE

13

INTERPRETED BY

Nele Eley, DVM
Dr. med. Vet. DipECVDI



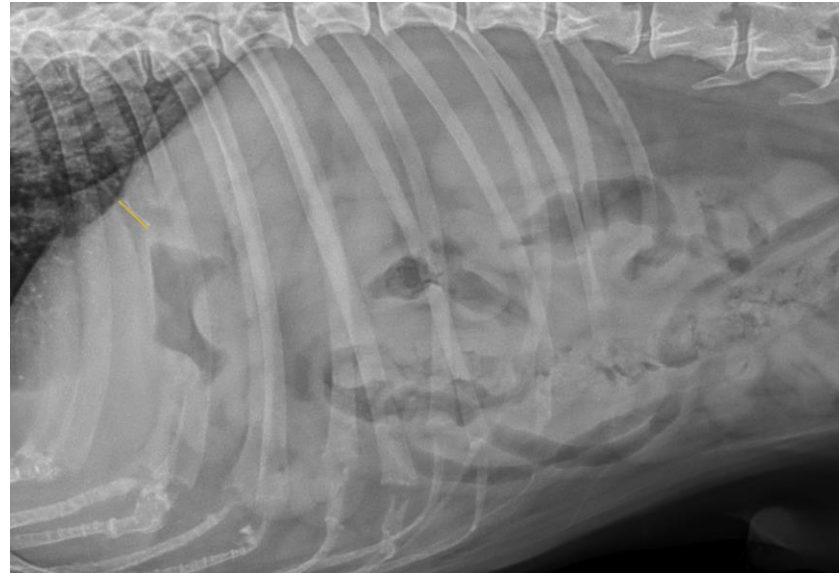

HOSPITAL NAME

Northshore
Veterinary Hospital

REFERRING VET

Brita Kiffney

The information and recommendations provided are based on the images presented by the referring veterinarian/sonographer. No evaluation can be communicated regarding pathology that was not visible in the image/video clips provided.

Thank you for this referral. If the clinical or image interpretation does not parallel your findings or if I can be of any further assistance please contact me.

Nele Eley, DVM, Dr. med. vet., DipECVDI
European Specialist in Veterinary Diagnostic Imaging, Cert. Radiology,
Senior lecturer University of Giessen, Germany, Veterinary Faculty, Department of Radiology
Nele.Eley@sonopath.com

INVOICE

56770

DATE

2-15-23