



PATIENT PRESENTING CLINICAL SIGNS

HAPPY BABICH P recently diagnosed with COPD 3 weeks ago at clinic in Delray. O says P has been coughing for a while before then, P is not lethargic, P is still eating (O knows that appetite is likely d/t steroids), P coughs all night long. P is currently taking 1) Theophylline 1/2 tab TID, 2) Erythromycin 1/4 tab BID, and 3) Temaril P 1 tab BID. Told O it doesn't sound like P is in an emergent situation, but he does sound very uncomfortable. Physical Examination Key -- (N= Normal, A= Abnormal)

SPECIES Canine

BREED Poodle Mix

CV/Respiratory: Normal heart rate and rhythm, no murmur, pulses strong and synchronous, normal bronchovesicular sounds. EENT: Clear OU and AU. No nasal discharge. cough on tracheal palpation. Oral cavity: nsf Musculoskeletal: BCS = 5/9. Ambulatory x 4 Uro/Perineum: No significant lesions Abd/GI: Soft, non-painful. No masses or fluid wave palpated Lymph Nodes: No peripheral lymphadenopathy Neurological: Alert and appropriate. No significant abnormalities Skin: Good hair coat. No ectoparasites seen Mentation: BAR Hydration: N hydration Rectal: No masses, normal stool, no bleeding

SEX RADIOGRAPHIC STUDY OF THE THORAX & ABDOMEN

Neutered Male 3 whole body images in right/left lateral and ventrodorsal positions available for review.

RADIOGRAPHIC FINDINGS

AGE Thorax

15 Years, 4 Months The surrounding bony structures are within normal limits.

INTERPRETED BY The extrathoracic soft tissues present homogeneous without abnormalities.

Nele Eley, DVM
Dr. med. Vet. DipECVDI The heart is of normal size and shape and there is no evidence of cardiac chamber or vascular enlargement. The pulmonary vasculature is within normal limits. The vertebral heart score is 8.7.

HOSPITAL NAME The cranial mediastinum presents the expected soft tissue opacity. The mediastinal width is less than twice the width of the vertebral column at the same level.

DPC Veterinary Hospital The trachea is normal in diameter and presents the anticipated course. The luminal outline of the trachea is smooth.

REFERRING VET A moderate generalized bronchial lung pattern with mild peribronchial cuffing and early cylindrical bronchiectasis is seen.

Dr. Torres The diaphragm is well delineated with even surface and the expected mild cranial bulging of the diaphragmatic cupola.

INVOICE Abdomen

48810 The surrounding bony structures are within normal limits.

DATE No abnormalities of the extraabdominal soft tissues are noted. The abdominal wall is smooth and thin.

12-6-21 The serosal detail is maintained throughout the peritoneal and retroperitoneal space.



PATIENT

The liver is appropriate in position, size and presents uniform opacity.

HAPPY BABICH

The splenic head is in the anticipated position and within normal limits for size and opacity. The splenic body and tail are considered normal for position, size, shape and opacity.

SPECIES

Both kidneys are seen and present with normal size, shape, delineation and opacity. The urinary bladder is in its anticipated position. No radiopaque calculi are noted throughout the upper and lower urinary tract.

Canine

The stomach is in its anticipated position and presents normal content.

BREED

The small intestinal loops are of even diameter and non-dilated, a small amount of gas is seen within the small intestinal loops and considered within normal limits.

Poodle Mix

The colon is seen in the expected position and presents with appropriate content.

SEX

RADIOGRAPHIC DIAGNOSIS

Neutered Male

- Moderate chronic lower airway pattern with cylindrical bronchiectasis.

AGE

INTERPRETATION OF THE FINDINGS & FURTHER RECOMMENDATIONS

15 Years, 4 Months

The radiographic findings suggest potential for chronic lower airway disease. Consider eosinophilic / allergic bronchopneumopathy a potential versus infectious bronchitis such as viral, bacterial, and less likely parasitic, or protozoal. Lower airway endoscopy with airway sampling would be ideal in the further definition for this patient.

INTERPRETED BY

Nele Eley, DVM
Dr. med. Vet. DipECVDI

HOSPITAL NAME

DPC Veterinary
Hospital

REFERRING VET

Dr. Torres

INVOICE

48810

DATE

12-6-21



PATIENT

HAPPY BABICH

SPECIES

Canine

BREED

Poodle Mix

SEX

Neutered Male

AGE

15 Years, 4 Months

INTERPRETED BY

Nele Eley, DVM
Dr. med. Vet. DipECVDI

HOSPITAL NAME

DPC Veterinary
Hospital

REFERRING VET

Dr. Torres

INVOICE

48810

DATE

12-6-21



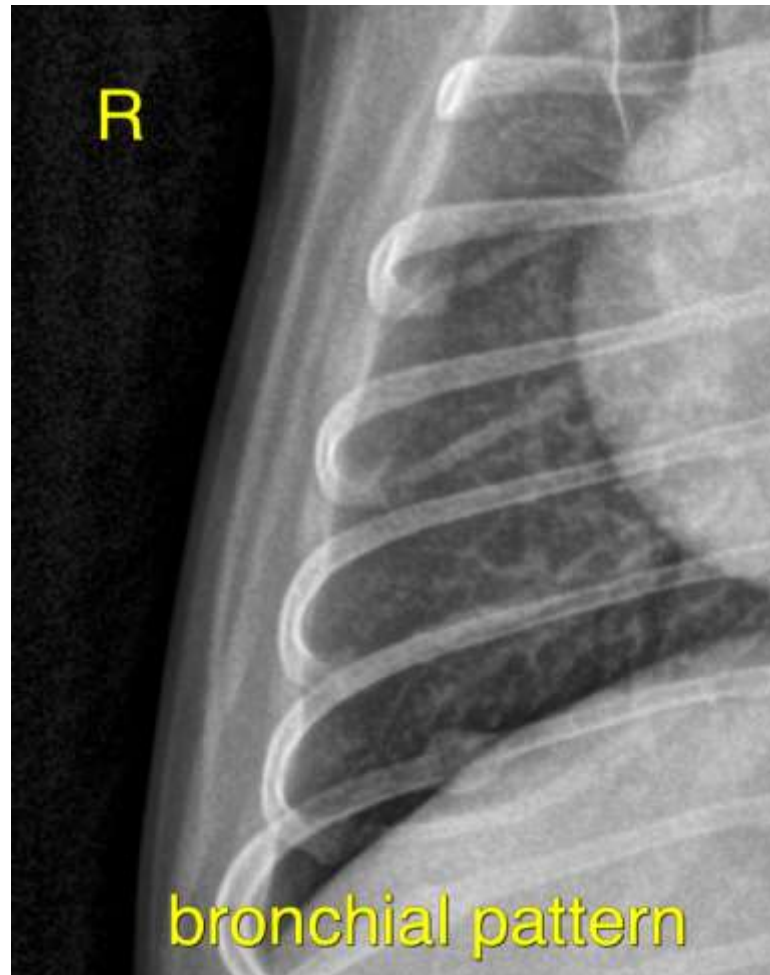

The information and recommendations provided are based on the images presented by the referring veterinarian. No evaluation can be communicated regarding pathology that was not visible in the image/video clips provided.

Thank you for this referral. If the clinical or image interpretation does not parallel your findings or if I can be of any further assistance please contact me.

Nele Eley, DVM, Dr. med. vet., DipECVDI
European Specialist in Veterinary Diagnostic Imaging, Cert. Radiology,
Senior lecturer University of Giessen, Germany, Veterinary Faculty, Department of Radiology
Nele.Eley@sonopath.com