



PATIENT

Sandi Ritchie

SPECIES

Canine

BREED

Chihuahua

SEX

Spayed Female

AGE

11Y

WEIGHT

18

INTERPRETED BY

Nele Eley (Ondreka),
DVM Dr. med. vet.,
DipECVDI

IMAGING PERFORMED BY

WS

HOSPITAL NAME

Aloha Pet & Bird
Hospital

REFERRING VET

Dr. Lopez

INVOICE

72880

DATE

12-4-25

PRESENTING CLINICAL SIGNS

Bilateral nasal discharge- r/o chronic rhinitis, mass occupying mass (neoplasia/fungal), tooth abscess, FB
- Sneezing - Moderate gingivitis - Grade 2 dental disease - Multiple SQ lipomas

COMPUTED TOMOGRAPHIC STUDY OF THE THORAX & ABDOMEN

Plain studies are available for review.

COMPUTED TOMOGRAPHIC FINDINGS

Thorax

The bony and surrounding soft tissue structures are within normal limits.

The sternal, cranial mediastinal and tracheobronchial lymph nodes are small elongated with a normal short-to-long-axis-ratio.

The cardiovascular structures including the pulmonary vasculature are within normal limits.

The bronchial tree presents with regular branching and tapers uniformly towards the periphery as expected, the bronchial walls are thin and smooth. The bronchus-to-artery ratio is within normal limits.

A 5mm sized thin walled bulla is seen in the parenchyma of the right middle lung lobe. No other pulmonary lesions are noted.

Small incidental gas pockets are seen within the esophageal lumen; there is no evidence of abnormal dilation.

Abdomen

The serosal fat presents normal attenuation behavior. There is no evidence of peritoneal effusion or peritonitis.

Both kidneys present within normal limits for size, shape and organ architecture.

The adrenal glands are within normal limits for size, shape and organ architecture.

Both liver and spleen present with normal shape, even surface, and uniformly attenuating parenchyma.

A moderate amount of mineral attenuating material is present in the moderately distended gallbladder.

The pancreas is evenly contoured and within normal limits.

The position, delineation, wall and content of the gastrointestinal tract are considered within normal limits throughout.

The patient's body condition score is significantly elevated.

COMPUTED TOMOGRAPHIC DIAGNOSIS

- Single small bulla in the right middle lung lobe.
- Nonobstructive biliary microlithiasis.
- No evidence of thoracic or abdominal neoplasia on plain CT.



PATIENT

Sandi Ritchie

SPECIES

Canine

BREED

Chihuahua

SEX

Spayed Female

AGE

11Y

WEIGHT

18

INTERPRETED BY

Nele Eley (Ondreka),
DVM Dr. med. vet.,
DipECVDI

IMAGING PERFORMED BY

WS

HOSPITAL NAME

Aloha Pet & Bird
Hospital

REFERRING VET

Dr. Lopez

INVOICE

72880

DATE

12-4-25

INTERPRETATION OF FINDINGS & FURTHER RECOMMENDATIONS

The plain CT study of the thorax and abdomen demonstrates mild incidental findings such as the single small pulmonary bulla and biliary microlithiasis but does not reveal masses, effusions, or other structural abnormalities in the thorax or abdomen. The biliary microliths are currently nonobstructive but may predispose to future cholestatic events or cholecystitis.





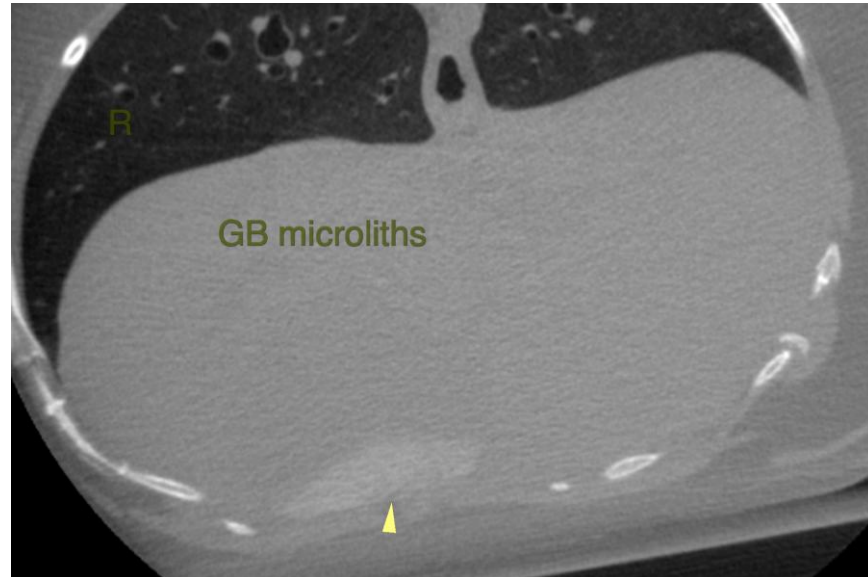

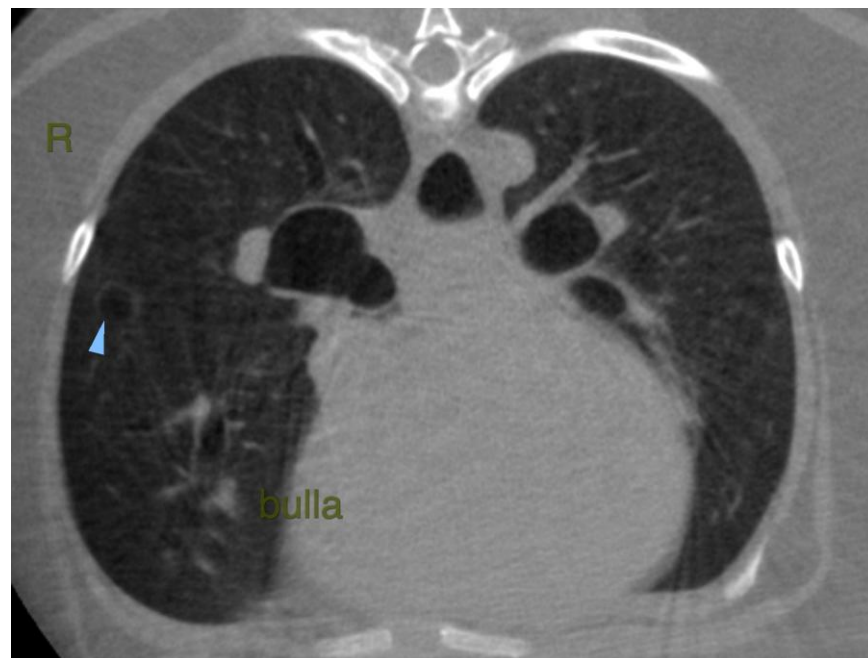

PATIENT

Sandi Ritchie

SPECIES

Canine

BREED

Chihuahua

SEX

Spayed Female

AGE

11Y

WEIGHT

18

INTERPRETED BY

Nele Eley (Ondreka),
DVM Dr. med. vet.,
DipECVDI

IMAGING PERFORMED BY

WS

HOSPITAL NAME

Aloha Pet & Bird
Hospital

REFERRING VET

Dr. Lopez

INVOICE

72880

DATE

12-4-25

The information and recommendations provided are based on the images presented by the referring veterinarian. No evaluation can be communicated regarding pathology that was not visible in the image/video clips provided.

Thank you for this referral. If the clinical or image interpretation does not parallel your findings or if I can be of any further assistance please contact me.

Nele Eley (Ondreka), DVM, Dr. med. vet., DipECVDI

European Specialist in Veterinary Diagnostic Imaging, Cert. Radiology,
Senior lecturer University of Giessen/Germany, Veterinary Faculty, Department of Radiology.

info@sonopath.com