



**PATIENT**

Bailey Adams

**PRESENTING CLINICAL SIGNS**

LH lameness. Suspect partial unstable CCL injury based on clinical exam.  
Abnormal PE/Chem/CBC/UA Results: N/A

**SPECIES**

Canine

**ULTRASONOGRAPHIC FINDINGS**

**Left Stifle**

A moderate amount of effusion is seen in the infrapatellar recess. Mild heterogeneity of the infrapatellar fat pad is noted.

**BREED**

Beagle

The cranial cruciate ligament presents thickened and ill-defined with partially disrupted echoarchitecture. Regional synovial swelling is noted.

**SEX**

FS

**ULTRASONOGRAPHIC DIAGNOSIS**

- Cranial cruciate ligament injury of the left stifle with synovialitis and effusion.

**AGE**

11 Years

**INTERPRETATION OF THE FINDINGS & FURTHER RECOMMENDATIONS**

The ultrasonographic study confirms presence of cranial cruciate ligament pathology in the left stifle. The findings are compatible with partial rupture of the cranial cruciate ligament. Surgical intervention should be considered in order to address the presumed biomechanical instability and prevent further damage to the articular structures such as the menisci and other.

**INTERPRETED BY**

Nele Eley, DVM  
Dr. med. Vet. DipECVDI

**HOSPITAL NAME**

Foxfield Veterinary  
Services

**REFERRING VET**

A.Rodriguez

**INVOICE**

49204

**DATE**

12-22-21

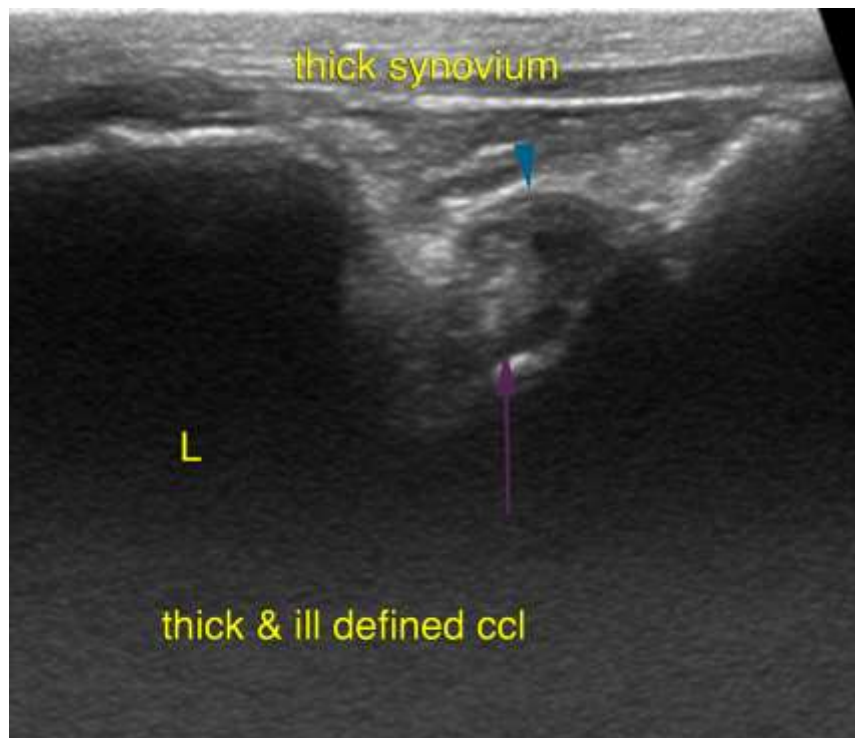



**PATIENT**

Bailey Adams

The information and recommendations provided are based on the images presented by the referring veterinarian. No evaluation can be communicated regarding pathology that was not visible in the image/video clips provided.

**SPECIES**

Canine

Thank you for this referral. If the clinical or image interpretation does not parallel your findings or if I can be of any further assistance please contact me.

**BREED**

Beagle

**Nele Eley**, DVM, Dr. med. vet., DipECVDI  
European Specialist in Veterinary Diagnostic Imaging, Cert. Radiology,  
Senior lecturer University of Giessen, Germany, Veterinary Faculty, Department of Radiology  
Nele.Eley@sonopath.com

**SEX**

FS

**AGE**

11 Years

**INTERPRETED BY**

Nele Eley, DVM  
Dr. med. Vet. DipECVDI

**HOSPITAL NAME**

Foxfield Veterinary  
Services

**REFERRING VET**

A.Rodriguez

**INVOICE**

49204

**DATE**

12-22-21