



PATIENT

Gracie Smith

PRESENTING CLINICAL SIGNS

Swollen L hock. Plywood fell on leg

SPECIES

Canine

RADIOGRAPHIC STUDY OF THE LEFT TARSAL JOINTS

Dorsoplantar and mediolateral views totaling 2 images available for review.

BREED

Chihuahua

RADIOGRAPHIC FINDINGS

Moderate soft tissue swelling is noted level with the tarsocrural joint accentuating the lateral aspect.

There are three submillimeter sized isolated osseous structures, one of which is directly distal of the lateral malleolus. The two others are lateral of the calcaneus.

SEX

Female (S)

RADIOGRAPHIC DIAGNOSIS

- Lateral tarsocrural soft tissue swelling with potential for lateral collateral ligament injury.

AGE

1/1/2013

INTERPRETATION OF THE FINDINGS & FURTHER RECOMMENDATIONS

The radiographic findings suggest potential for injury of the lateral collateral ligament in the left tarsus with small avulsion fragments. Consider further verification by means of stressed radiographs under general anesthesia to rule out lateral tarsal instability.

INTERPRETED BY

Nele Eley, DVM
Dr. med. Vet. DipECVDI

HOSPITAL NAME

Cottage Grove
Veterinary Clinic

REFERRING VET

Damewood

INVOICE

48736

DATE

12-2-21



PATIENT

Gracie Smith

SPECIES

Canine

BREED

Chihuahua

SEX

Female (S)

AGE

1/1/2013

INTERPRETED BY

Nele Eley, DVM
Dr. med. Vet. DipECVDI

HOSPITAL NAME

Cottage Grove
Veterinary Clinic

REFERRING VET

Damewood

INVOICE

48736

DATE

12-2-21



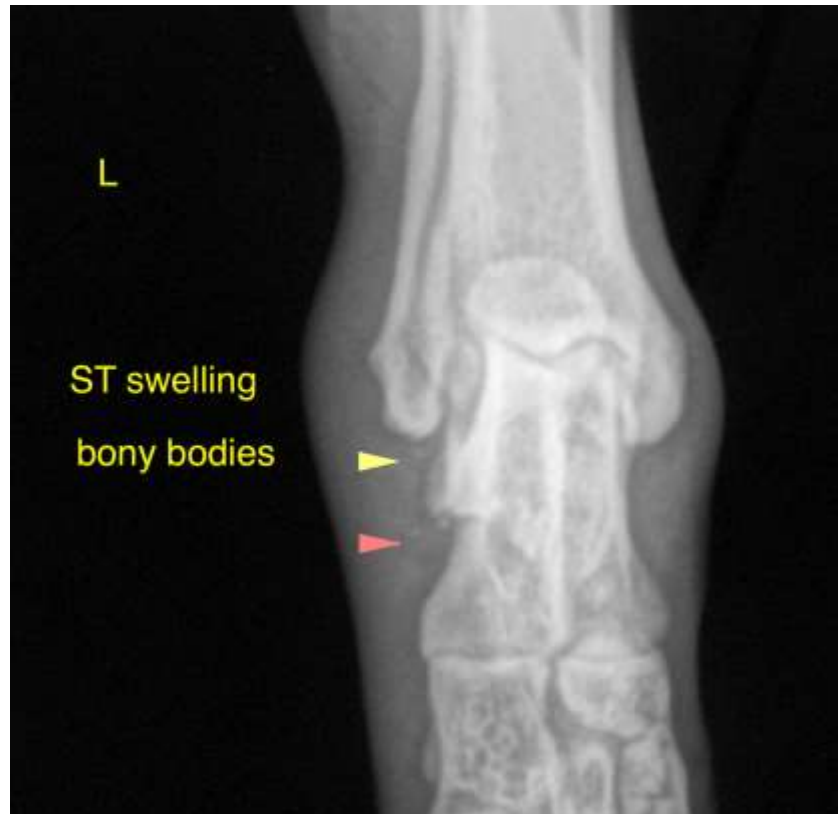

The information and recommendations provided are based on the images presented by the referring veterinarian. No evaluation can be communicated regarding pathology that was not visible in the image/video clips provided.

Thank you for this referral. If the clinical or image interpretation does not parallel your findings or if I can be of any further assistance please contact me.

Nele Eley, DVM, Dr. med. vet., DipECVDI
European Specialist in Veterinary Diagnostic Imaging, Cert. Radiology,
Senior lecturer University of Giessen, Germany, Veterinary Faculty, Department of Radiology
Nele.Eley@sonopath.com