



PATIENT

Amber Crescimanno

PRESENTING CLINICAL SIGNS

Met check CT taken prior to mammary mass removal

SPECIES

Canine

COMPUTED TOMOGRAPHIC STUDY OF THE ABDOMEN & THORAX

Plain study of the thorax and plain and post contrast studies of the abdomen available for review.

BREED

Pembroke Welsh
Corgi

Abdomen

A spindle shaped approximately 2 x 1 cm sized soft tissue attenuating subcutaneous nodule is seen in the cranioventral abdominal wall to the right of the midline medial and caudal to the second right mammary complex. The nodule presents strong heterogeneous contrast enhancement. See image below.

SEX

Female Spayed

Small cortical renal cysts are seen on both kidneys.

AGE

10 Years

Multiple faintly hyperenhancing splenic nodules are noted.

There is a small 4mm sized left divisional hypoenhancing liver nodule.

The adrenal glands, gastrointestinal tract, and abdominal lymph nodes present within normal limits.

INTERPRETED BY

Nele Eley, DVM
Dr. med. Vet. DipECVDI

Thorax

The bony and surrounding soft tissue structures are within normal limits.

The sternal, cranial mediastinal and tracheobronchial lymph nodes are small elongated with a normal short-to-long-axis-ratio.

HOSPITAL NAME

Catskill Veterinary
Services, PLLC

The cardiovascular structures including the pulmonary vasculature are within normal limits.

The bronchial tree presents with regular branching and tapers uniformly towards the periphery as expected, the bronchial walls are thin and smooth. The bronchus-to-artery ratio is within normal limits.

REFERRING VET

Dr. Janis McGill

The lung parenchyma presents the expected architecture and attenuation behavior.

Small incidental gas pockets are seen within the esophageal lumen, there is no evidence of abnormal dilation.

INVOICE

55714

COMPUTED TOMOGRAPHIC DIAGNOSIS

- Soft tissue nodule medial and caudal to the second right mammary complex.
- No evidence of pulmonary metastatic disease.
- Splenic nodules.
- Single small hepatic nodule/cyst.

DATE

12-19-22



PATIENT

- Cortical renal cysts.

Amber Crescimanno

INTERPRETATION OF THE FINDINGS & FURTHER RECOMMENDATIONS

SPECIES

The CT study reveals a subcutaneous soft tissue nodule in the region of the second right mammary complex. Additional smaller nodules of the mammary gland cannot be ruled out. Correlation with the clinical palpation recommended.

Canine

At this time, there is no evidence of metastatic disease to the lung.

BREED

The splenic nodules are more likely to represent benign nodular hyperplasia or extramedullary hematopoiesis rather than metastatic disease even though this cannot be ruled out entirely. Ultrasound guided fine needle aspiration could be considered for further definition.

Pembroke Welsh
Corgi

The single hypoenhancing nodule within the left division of the liver is likely to represent an uncomplicated liver cyst. Cyst adenoma or other neoplasia cannot be ruled out entirely but is by far less likely.

SEX

Female Spayed

AGE

10 Years

INTERPRETED BY

Nele Eley, DVM
Dr. med. Vet. DipECVDI

HOSPITAL NAME

Catskill Veterinary
Services, PLLC

REFERRING VET

Dr. Janis McGill

INVOICE

55714

DATE

12-19-22





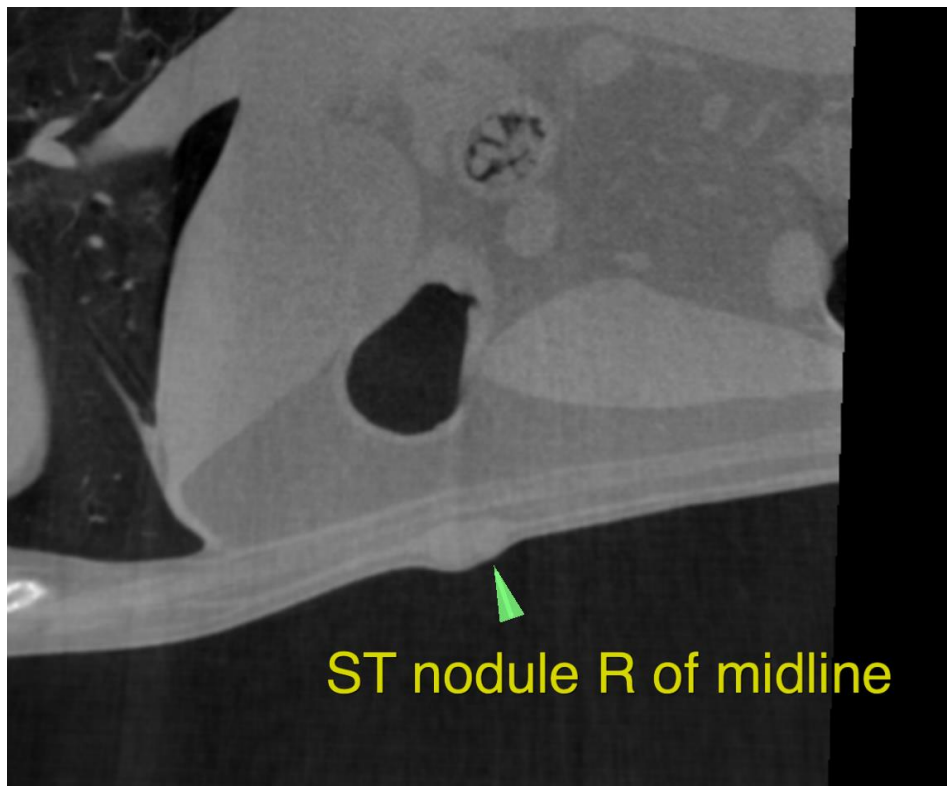

PATIENT

Amber Crescimanno

SPECIES

Canine

BREED

Pembroke Welsh
Corgi

SEX

Female Spayed

AGE

10 Years



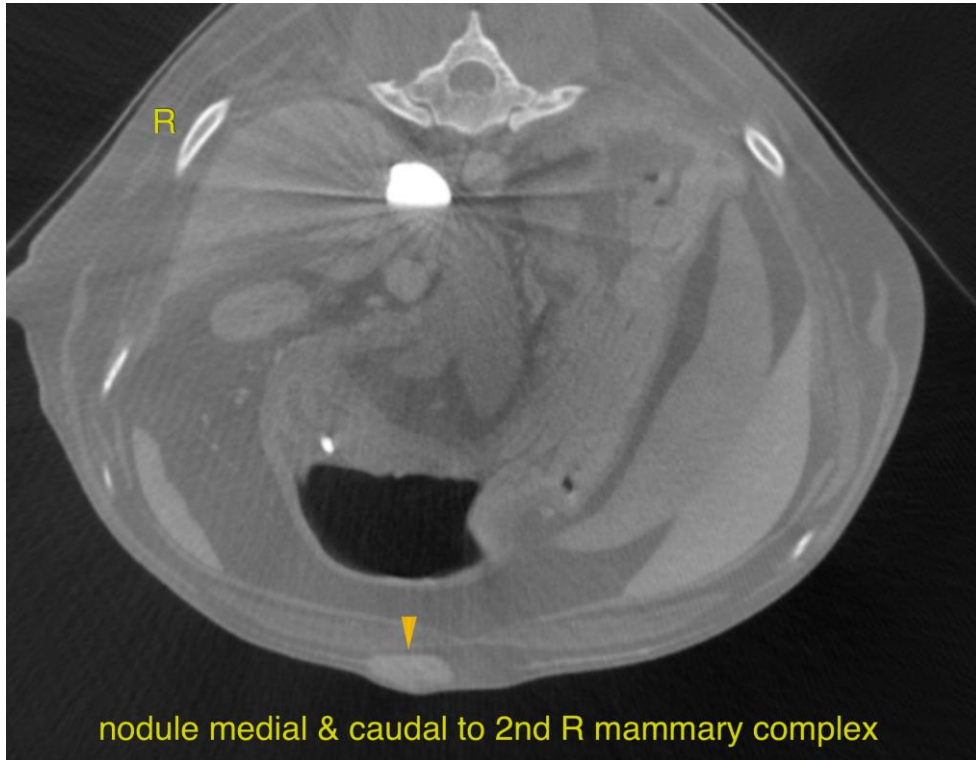

INTERPRETED BY

Nele Eley, DVM
Dr. med. Vet. DipECVDI

The information and recommendations provided are based on the images presented by the referring veterinarian/sonographer. No evaluation can be communicated regarding pathology that was not visible in the image/video clips provided.

HOSPITAL NAME

Catskill Veterinary
Services, PLLC

Thank you for this referral. If the clinical or image interpretation does not parallel your findings or if I can be of any further assistance please contact me.

REFERRING VET

Dr. Janis McGill

Nele Eley, DVM, Dr. med. vet., DipECVDI
European Specialist in Veterinary Diagnostic Imaging, Cert. Radiology,
Senior lecturer University of Giessen, Germany, Veterinary Faculty, Department of Radiology
Nele.Eley@sonopath.com

INVOICE

55714

DATE

12-19-22