



PATIENT

Archie Kastrukoff

SPECIES

Canine

BREED

Yorkie

SEX

MN

AGE

6Y

WEIGHT

4.5

INTERPRETED BY

Nele Eley (Ondreka),
DVM Dr. med. vet.,
DipECVDF

IMAGING PERFORMED BY

RVT

HOSPITAL NAME

Windermere
Veterinary Hospital

REFERRING VET

Dr. Dani Wood

INVOICE

72965

DATE

12-11-25

PRESENTING CLINICAL SIGNS

Neck pain and limping since June 2025 Yelping when neck turned to the left proprioception, withdrawal and deep pain normal Improvement on Metacam, Gabapentin and Methocarbamol
Abnormal PE/Chem/CBC/UA Results: No BW or U/A done Nothing obvious seen on radiographs

RADIOGRAPHIC STUDY OF THE CERVICAL SPINE

Lateral and ventrodorsal views totaling 3 images available for review.

RADIOGRAPHIC FINDINGS

The C4/5 intervertebral disc space is mildly narrowed compared with the adjacent disc spaces. Endplates appear intact. No obvious mineralized disc material is seen in the spinal canal.

The remaining intervertebral disc spaces appear to be preserved.

Atlas and axis appear normal in size, shape, and alignment.

No subluxation, fractures, or malformations are identified.

The C3 through C7 vertebral alignment is generally normal.

RADIOGRAPHIC DIAGNOSIS

- Mild narrowing of C4/5 intervertebral disc space suggestive of intervertebral disc disease.

INTERPRETATION OF FINDINGS & FURTHER RECOMMENDATIONS

The narrowed C4/5 disc space may correspond clinically to cervical disc disease. Disc narrowing can sometimes correlate with uncomplicated degenerative disc disease or compressive or noncompressive disc herniation. Clinical improvement with anti-inflammatory and muscle relaxant therapy supports a mild noncompressive cervical pathology. However, given persistent pain or a suspicion for disc herniation, advanced imaging such as CT or MRI may be considered for a more detailed evaluation of the spinal cord and disc material as well as to rule out differential diagnoses.



PATIENT

Archie Kastrukoff

SPECIES

Canine

BREED

Yorkie

SEX

MN

AGE

6Y

WEIGHT

4.5

INTERPRETED BY

Nele Eley (Ondreka),
DVM Dr. med. vet.,
DipECVDI

IMAGING PERFORMED BY

RVT

HOSPITAL NAME

Windermere
Veterinary Hospital

REFERRING VET

Dr. Dani Wood

INVOICE

72965

DATE

12-11-25



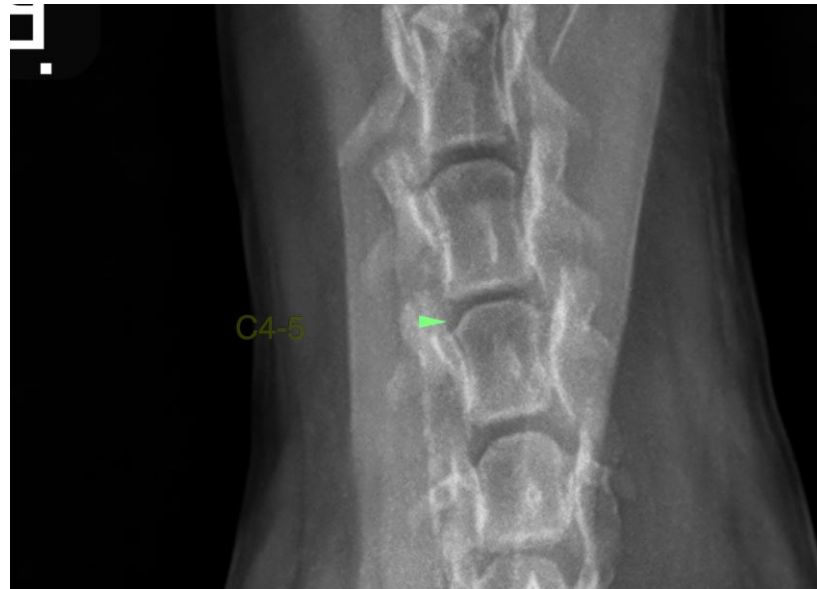

The information and recommendations provided are based on the images presented by the referring veterinarian. No evaluation can be communicated regarding pathology that was not visible in the image/video clips provided.

Thank you for this referral. If the clinical or image interpretation does not parallel your findings or if I can be of any further assistance please contact me.

Nele Eley (Ondreka), DVM, Dr. med. vet., DipECVDI
European Specialist in Veterinary Diagnostic Imaging, Cert. Radiology,
Senior lecturer University of Giessen/Germany, Veterinary Faculty, Department of Radiology.
info@sonopath.com