



## PATIENT

Penny Roberts

## SPECIES

Canine

## BREED

Boston Terrier

## SEX

Female spay

## AGE

7Y

## WEIGHT

7.7kg

## INTERPRETED BY

Nele Eley (Ondreka),  
DVM Dr. med. vet.,  
DipECVDP

## IMAGING PERFORMED BY

Chappelle Vet Clinic

## HOSPITAL NAME

Chappelle Veterinary  
Clinic

## REFERRING VET

Bassam Abdelmalek

## INVOICE

72725

## DATE

11-24-25

## PRESENTING CLINICAL SIGNS

Nov 6/25 removed mass came back Mast Cell Tumor Grade 2 fully excised

## RADIOGRAPHIC STUDY OF THE THORAX & ABDOMEN

Right/left lateral and ventrodorsal whole body views totaling 4 images available for review.

## RADIOGRAPHIC FINDINGS

### Abdomen

The surrounding bony structures are within normal limits.

The abdominal wall is smooth and thin.

The serosal detail is maintained throughout the peritoneal and retroperitoneal space.

The liver is appropriate in position, size and presents uniform opacity.

The splenic head is in the anticipated position and within normal limits for size and opacity. The splenic body and tail are considered normal for position, size, shape and opacity.

Both kidneys are seen and present with normal size, shape, delineation and opacity. The urinary bladder is in its anticipated position. No radiopaque calculi are noted throughout the upper and lower urinary tract.

The stomach is in its anticipated position and presents normal content.

The small intestinal loops are of even diameter and non-dilated, a small amount of gas is seen within the small intestinal loops and considered within normal limits.

The colon is seen in the expected position and presents with appropriate content.

### Thorax

The lung and bronchial tree appear normal for age. No evidence of interstitial pulmonary nodules or masses is identified.

The cardiac silhouette presents mild overall enlargement with no significant pulmonary vessel dilation and no evidence of cardiogenic pulmonary edema. No obvious chamber enlargement can be seen. The VHS is 10.8.

The cranial mediastinum presents the expected soft tissue opacity. The mediastinal width is less than twice the width of the vertebral column at the same level.

The trachea is normal in diameter and presents the anticipated course. The luminal outline of the trachea is smooth.

## RADIOGRAPHIC DIAGNOSIS

- No radiographic evidence of pulmonary metastasis.
- Normal radiographic presentation of the abdomen.
- Borderline enlargement of the cardiac silhouette without evidence of cardiac remodeling or congestive cardiac failure.



## PATIENT

Penny Roberts

## SPECIES

Canine

## BREED

Boston Terrier

## SEX

Female spay

## AGE

7Y

## WEIGHT

7.7kg

## INTERPRETED BY

Nele Eley (Ondreka),  
DVM Dr. med. vet.,  
DipECVDI

## IMAGING PERFORMED BY

Chappelle Vet Clinic

## HOSPITAL NAME

Chappelle Veterinary  
Clinic

## REFERRING VET

Bassam Abdelmalek

## INVOICE

72725

## DATE

11-24-25

## INTERPRETATION OF FINDINGS & FURTHER RECOMMENDATIONS

The radiographs show no evidence of metastatic disease following the excision of the mast cell tumor. The findings are consistent with normal age related changes in the lungs and normal thoracoabdominal structures. The VHS of 10.8 is within breed related normal limits. Evidence of significant cardiac chamber enlargement, pulmonary vessel dilation, or cardiogenic pulmonary edema is not seen. Correlation with the clinical auscultation is recommended.



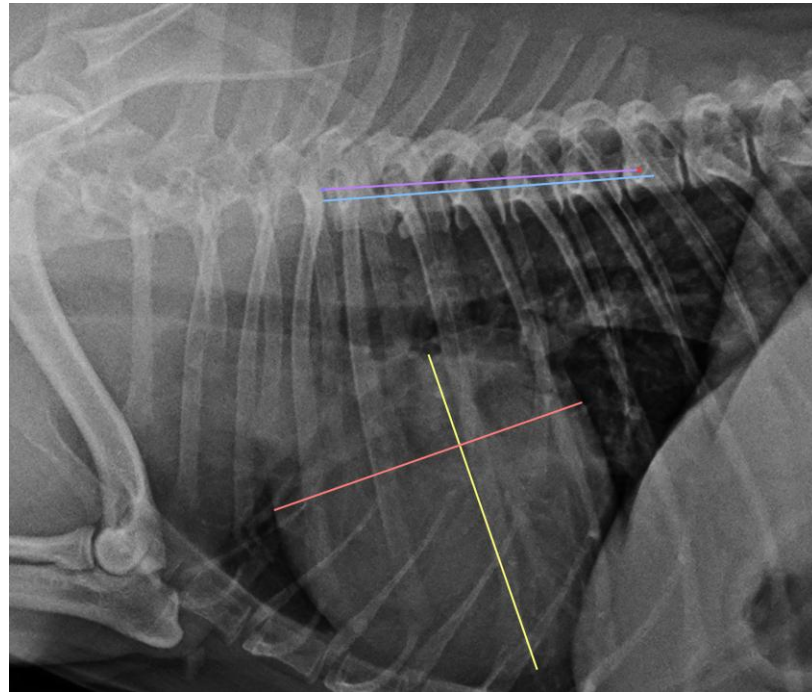

The information and recommendations provided are based on the images presented by the referring veterinarian. No evaluation can be communicated regarding pathology that was not visible in the image/video clips provided.

Thank you for this referral. If the clinical or image interpretation does not parallel your findings or if I can be of any further assistance please contact me.

**Nele Eley (Ondreka)**, DVM, Dr. med. vet., DipECVDI  
European Specialist in Veterinary Diagnostic Imaging, Cert. Radiology,  
Senior lecturer University of Giessen/Germany, Veterinary Faculty, Department of Radiology.  
[info@sonopath.com](mailto:info@sonopath.com)