

**PATIENT**

Bentley Hyatt

PRESENTING CLINICAL SIGNS

Lameness when gets up. Improves w/ exercise

SPECIES

Canine

RADIOGRAPHIC STUDY OF THE LEFT ELBOW

Neutral and flexed mediolateral and craniocaudal views of the left elbow totaling 3 images available for review.

BREED

Bermese Mnt Dog

RADIOGRAPHIC FINDINGS

The medial coronoid process is clearly contoured and of uniform opacity. No evidence of subtrochlear notch sclerosis of the ulnar is seen. There is no evidence of subchondral bone defects or periarticular osteophytes.

SEX

Male

A minimal step formation between the radius and ulnar is seen which, however, is less than 1mm in height.

Patchy opacification of the medullary cavities of the long bones is noted.

AGE

1/25/2021

RADIOGRAPHIC DIAGNOSIS

- Normal radiographic presentation of the left elbow.
- Panosteitis.

INTERPRETED BYNele Eley, DVM
Dr. med. Vet. DipECVDI**INTERPRETATION OF THE FINDINGS & FURTHER RECOMMENDATIONS**

The radiographic findings are compatible with panosteitis which is a juvenile and usually self-limiting disorder of growing dogs compatible with sterile osteomyelitis. Systemic NSAID administration, rest, and restriction of the daily caloric intake can be applied to alleviate the clinical signs.

HOSPITAL NAMECottage Grove
Veterinary Clinic

The radiographic study reveals no direct evidence of elbow dysplasia. There is a minimal radioulnar step formation which by itself, however, should not be of clinical significance. It is known that up to 10% of cases of medial coronoid disease are occult on radiographs so if the clinical signs persist, recheck radiographs or CT could be considered for further definition.

REFERRING VET

Damewood

INVOICE

48174

DATE

11-2-21



PATIENT

Bentley Hyatt

SPECIES

Canine

BREED

Bermese Mnt Dog

SEX

Male

AGE

1/25/2021

INTERPRETED BY

Nele Eley, DVM
Dr. med. Vet. DipECVDI

HOSPITAL NAME

Cottage Grove
Veterinary Clinic

REFERRING VET

Damewood

INVOICE

48174

DATE

11-2-21



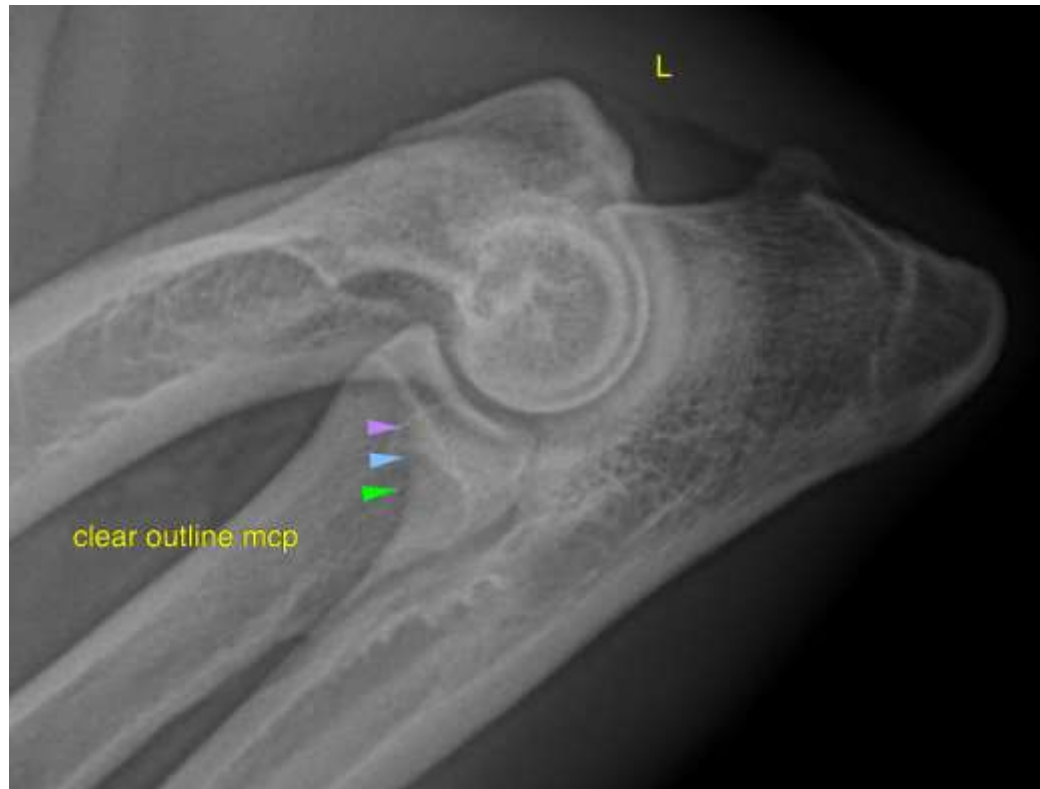

The information and recommendations provided are based on the images presented by the referring veterinarian. No evaluation can be communicated regarding pathology that was not visible in the image/video clips provided.

Thank you for this referral. If the clinical or image interpretation does not parallel your findings or if I can be of any further assistance please contact me.

Nele Eley, DVM, Dr. med. vet., DipECVDI
European Specialist in Veterinary Diagnostic Imaging, Cert. Radiology,
Senior lecturer University of Giessen, Germany, Veterinary Faculty, Department of Radiology
Nele.Eley@sonopath.com